Inferior Limb

Anterior Crural Compartment

Tibialis anterior



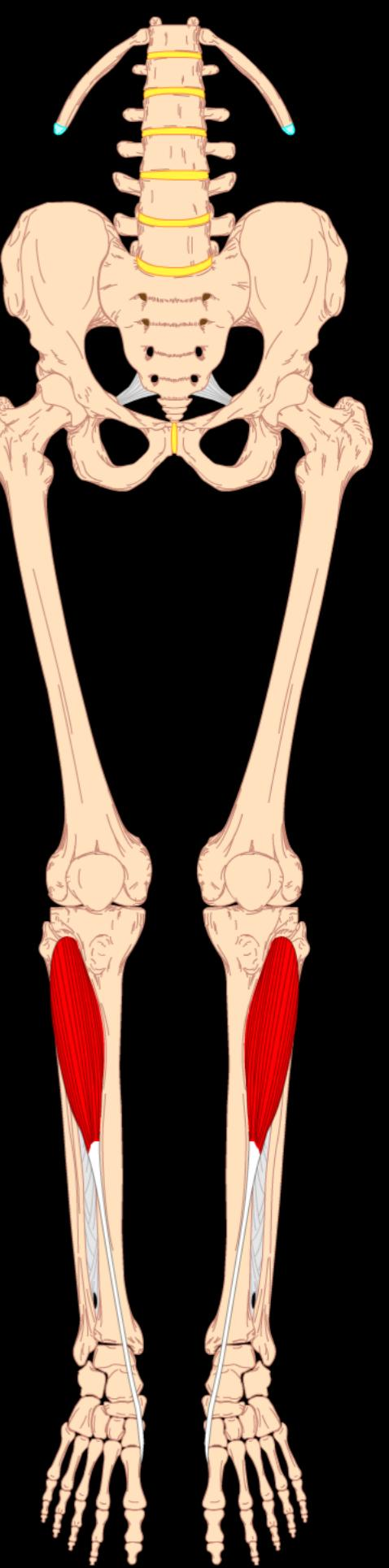

Inferior Limb

Anterior Crural Compartment

Tibialis anterior

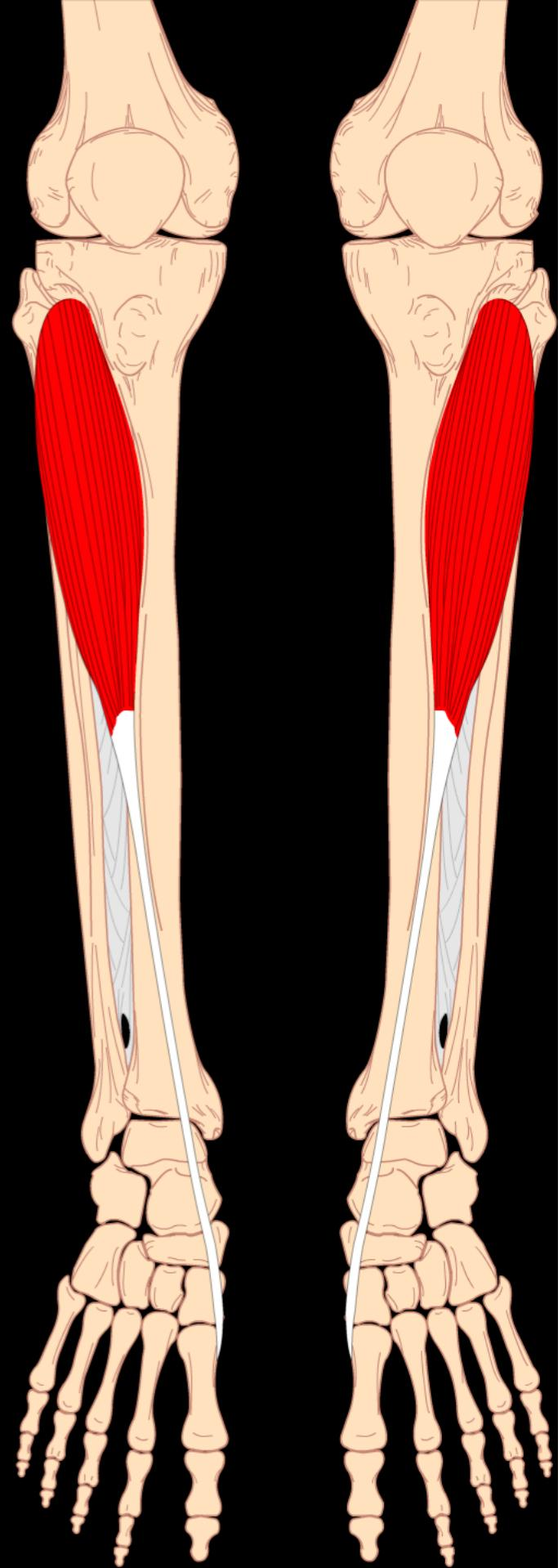

Inferior Limb

Anterior Crural Compartment

Tibialis anterior

Topography

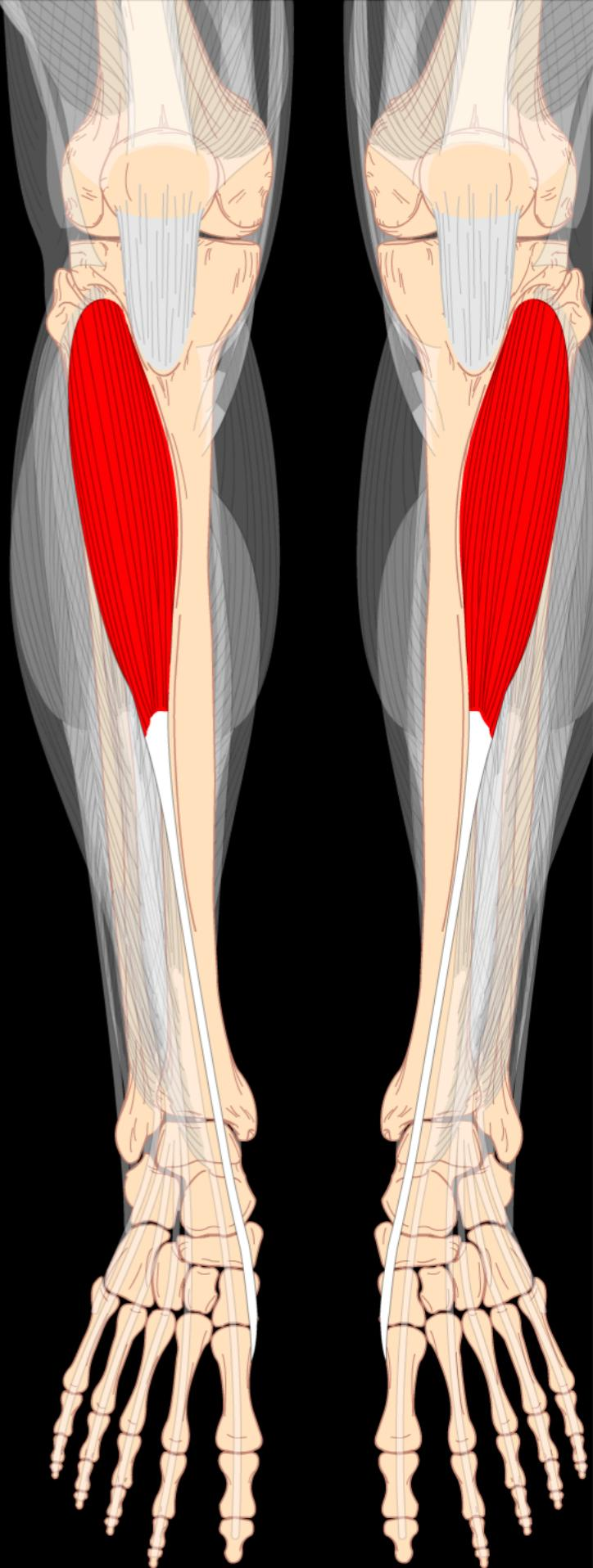

Inferior Limb

Anterior Crural Compartment

Tibialis anterior

Topography



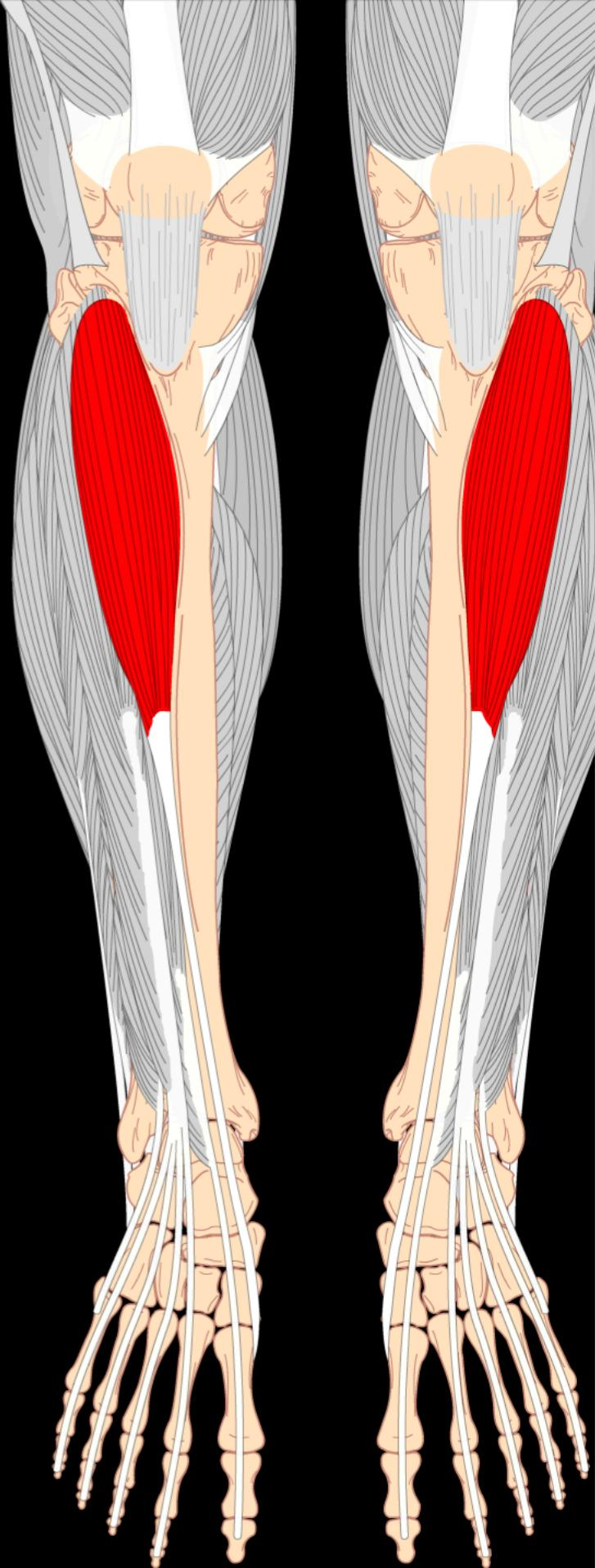

Inferior Limb

Anterior Crural Compartment

Extensor digitorum longus



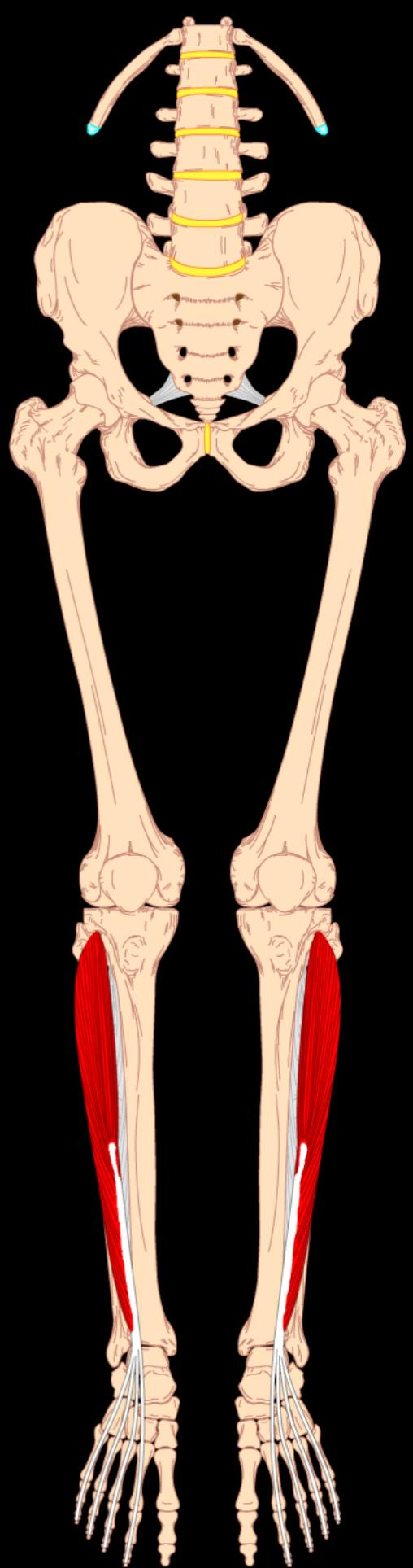

Inferior Limb

Anterior Crural Compartment

Extensor digitorum longus

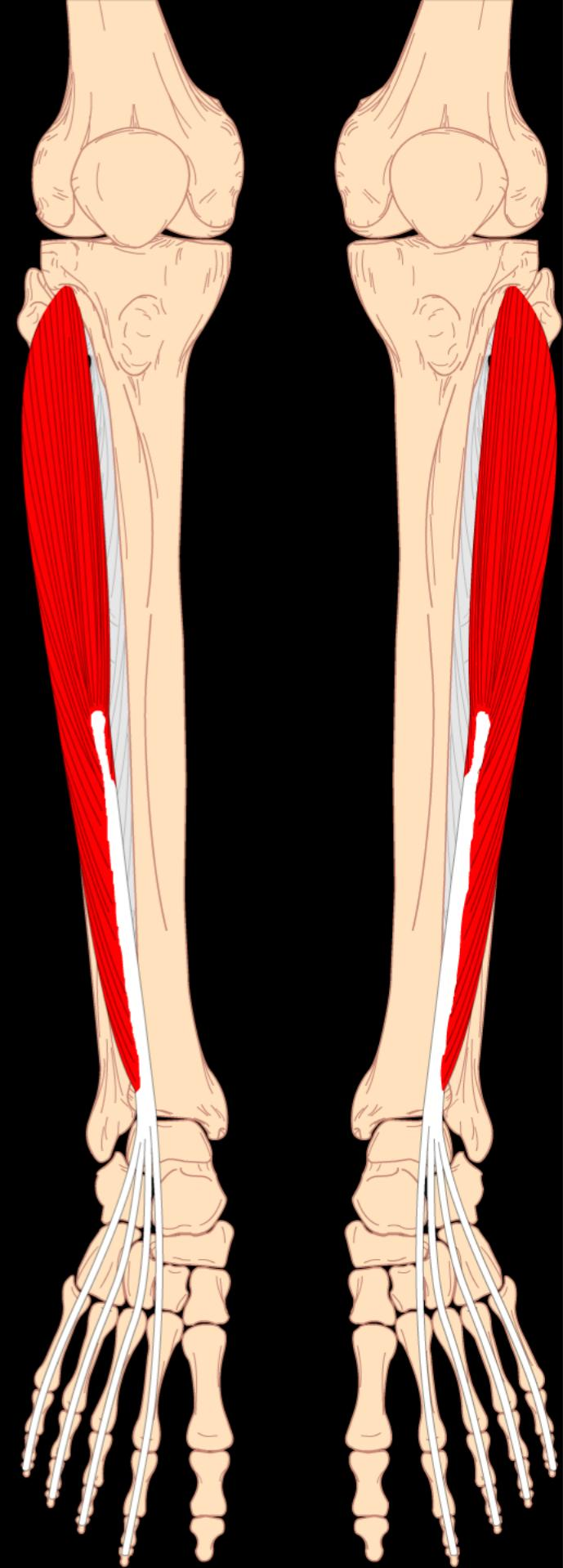

Inferior Limb

Anterior Crural Compartment

Extensor digitorum longus

Topography

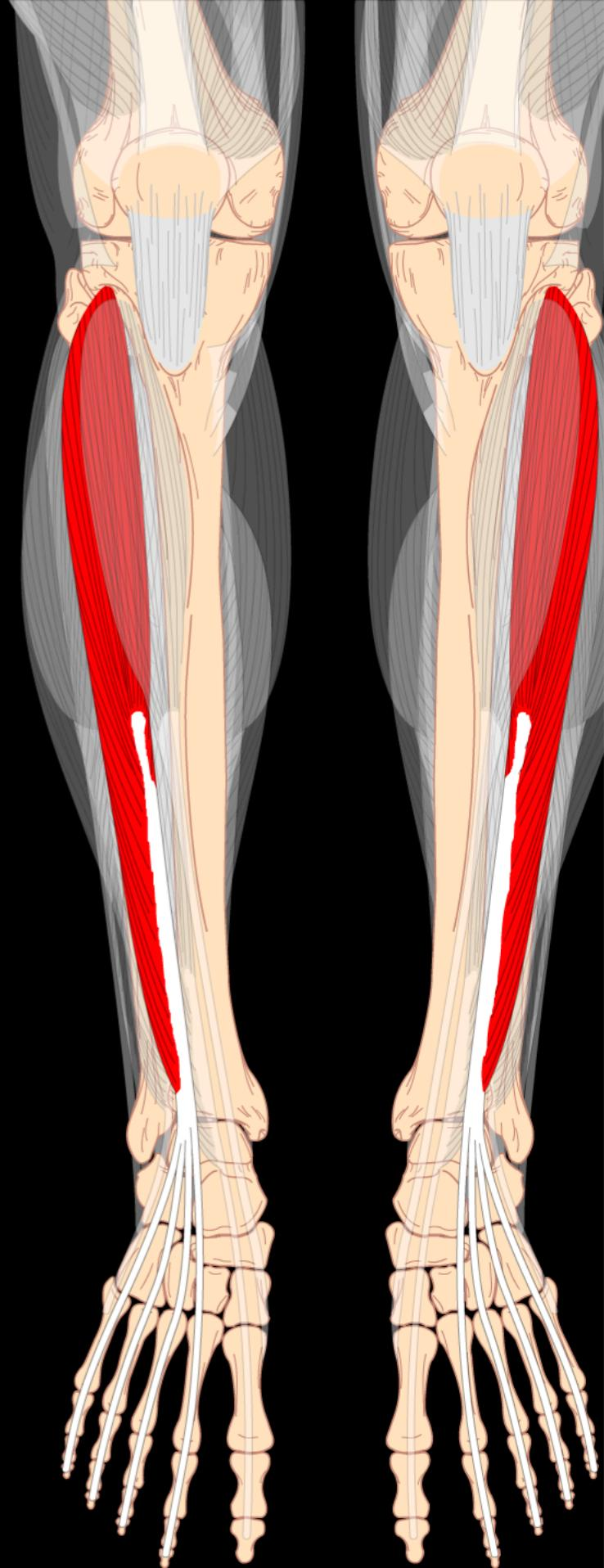

Inferior Limb

Anterior Crural Compartment

Extensor digitorum longus

Topography



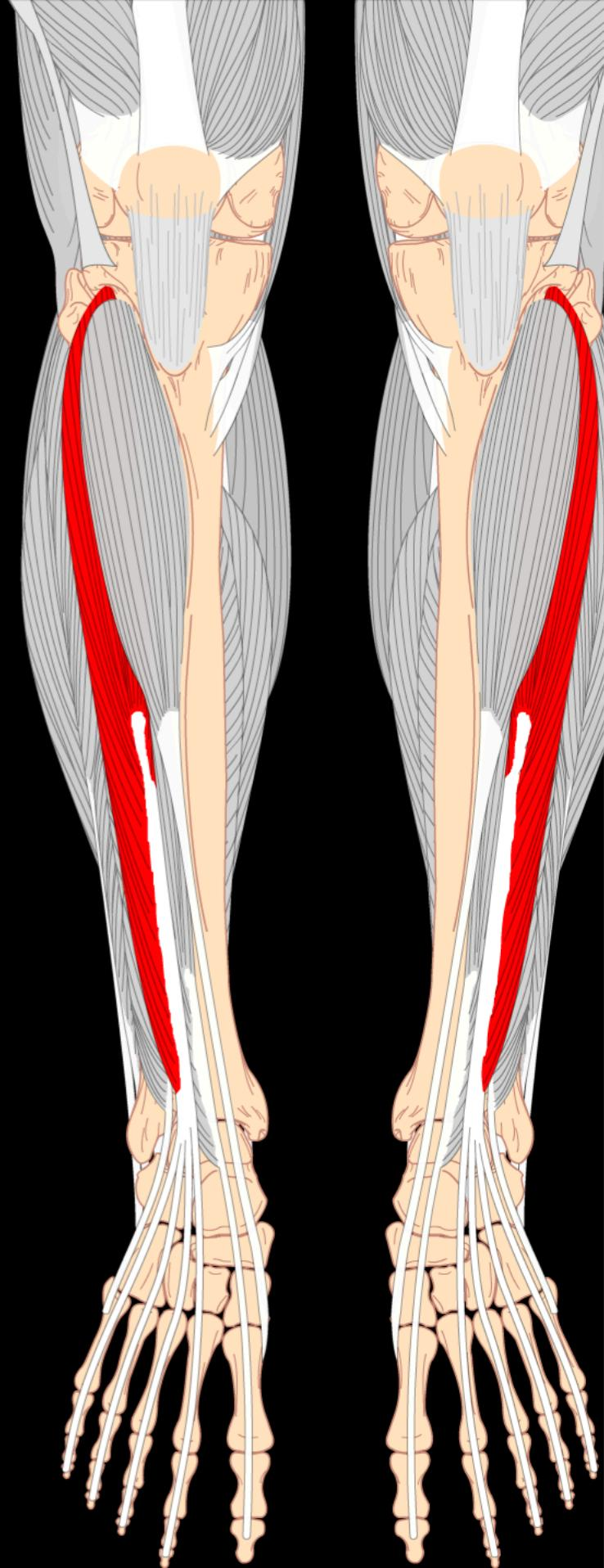

Inferior Limb

Anterior Crural Compartment

Extensor hallucis longus



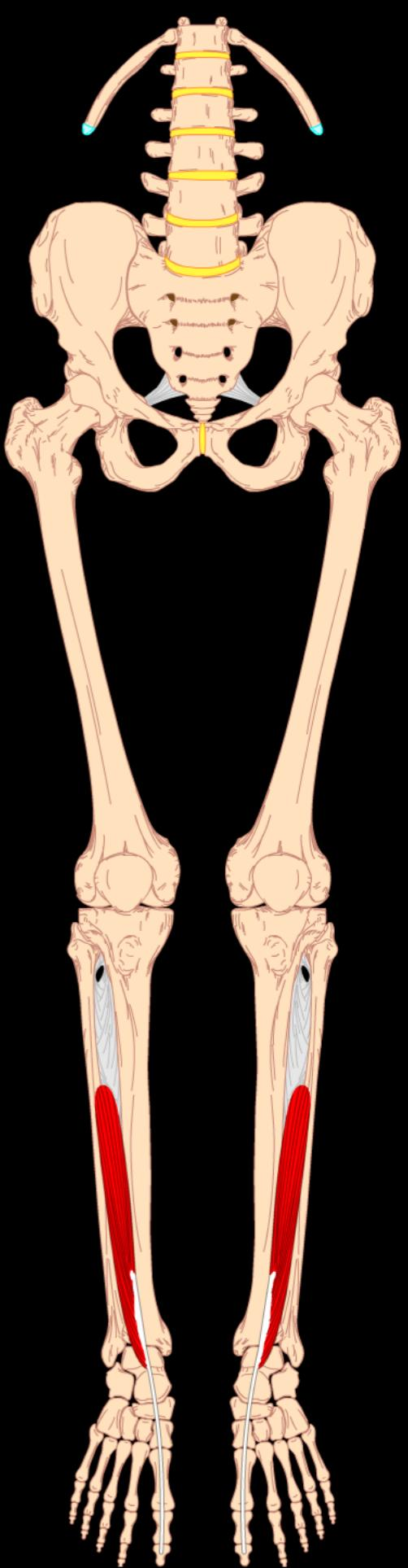

Inferior Limb

Anterior Crural Compartment

Extensor hallucis longus

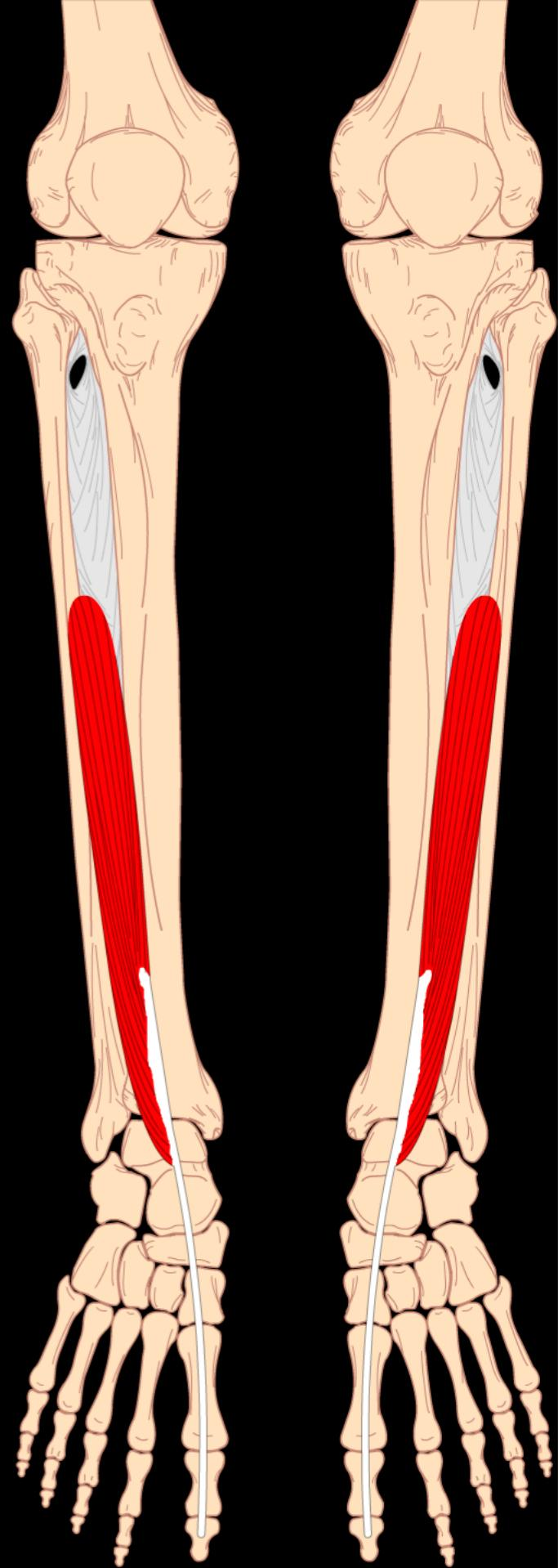

Inferior Limb

Anterior Crural Compartment

Extensor hallucis longus

Topography

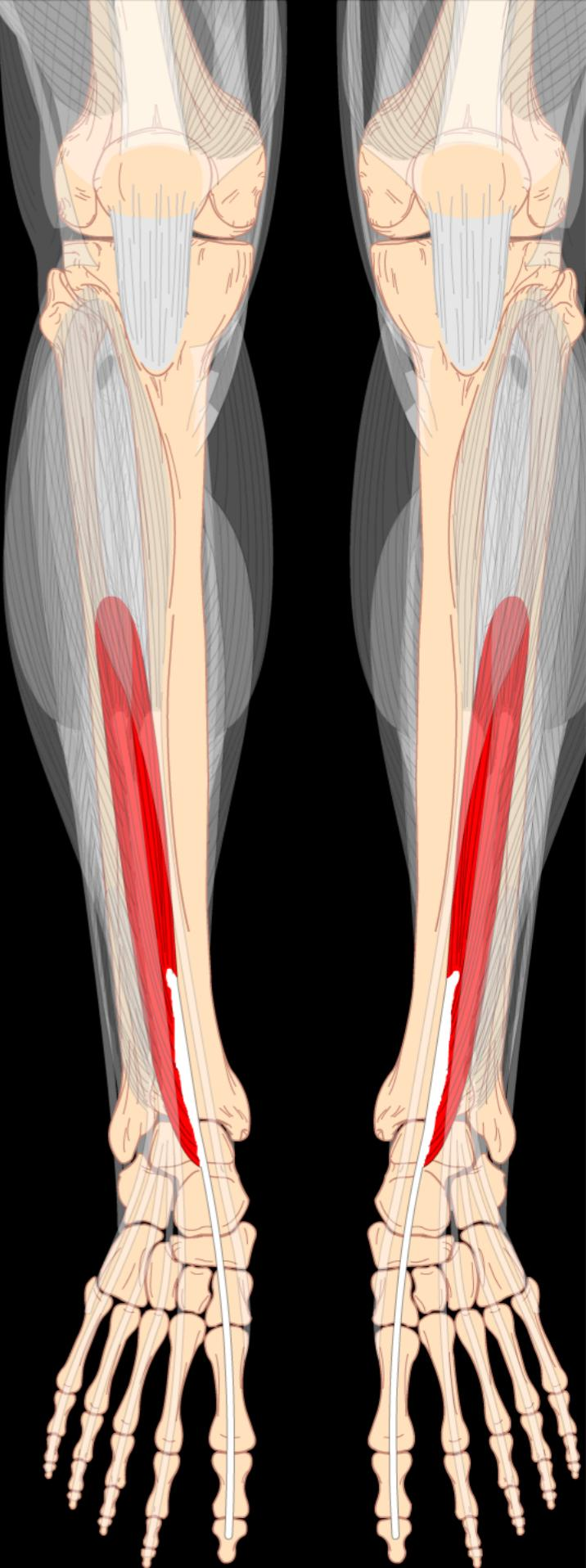

Inferior Limb

Anterior Crural Compartment

Extensor hallucis longus

Topography



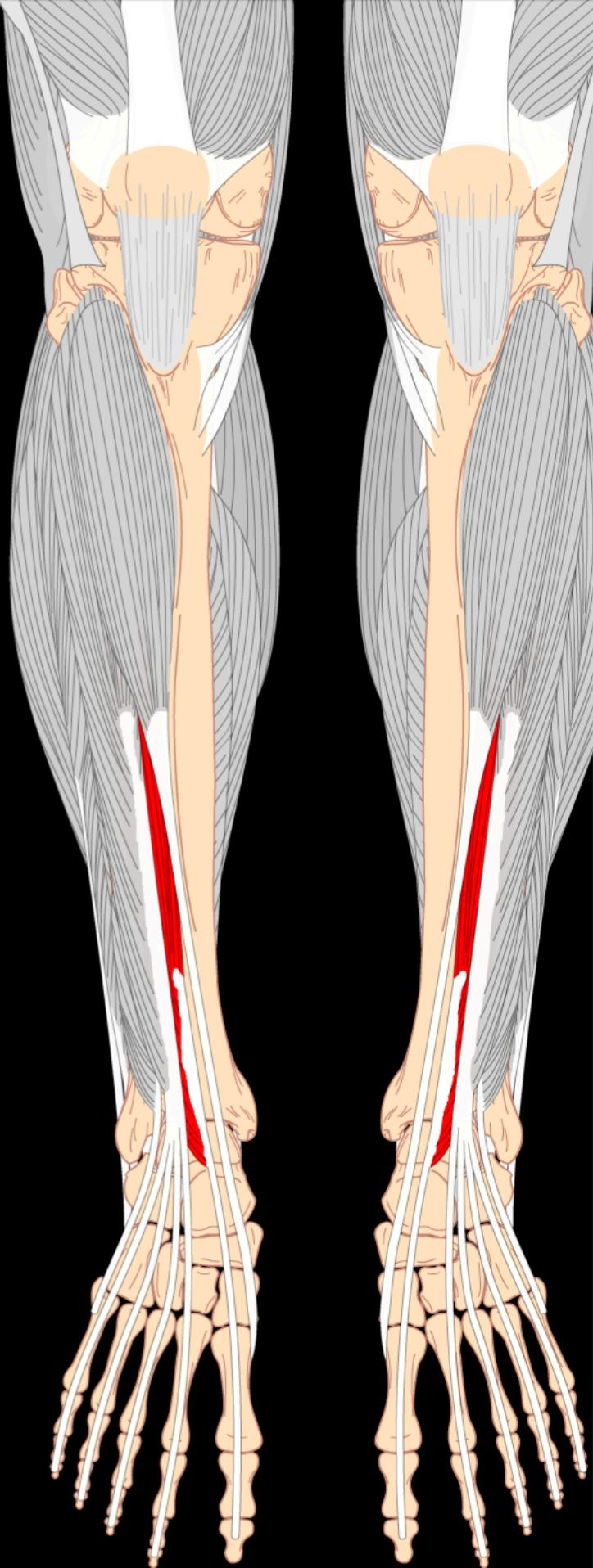

Inferior Limb

Anterior Crural Compartment

Fibularis tertius



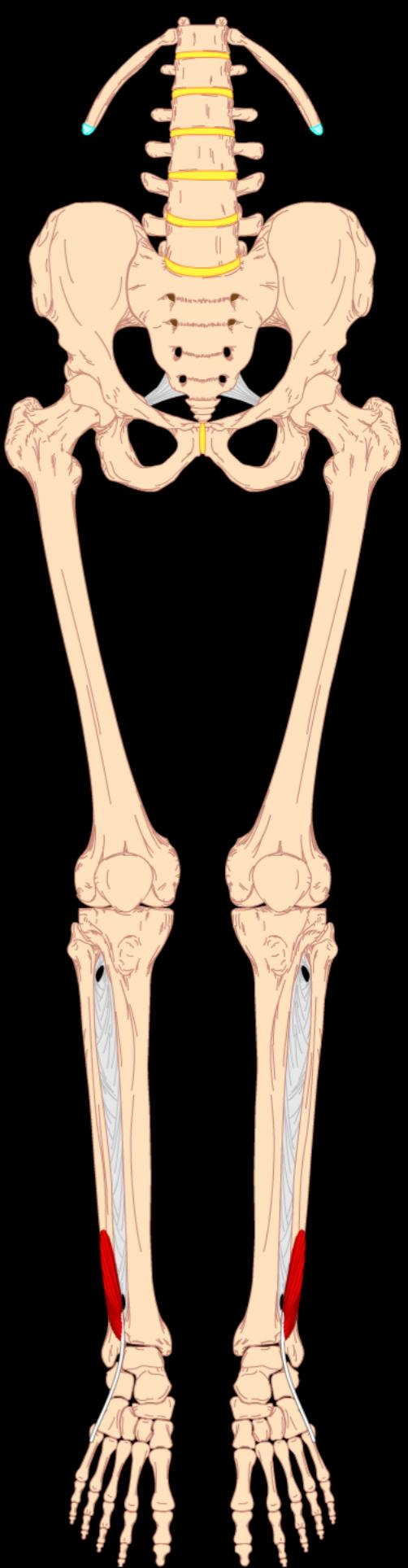

Inferior Limb

Anterior Crural Compartment

Fibularis tertius



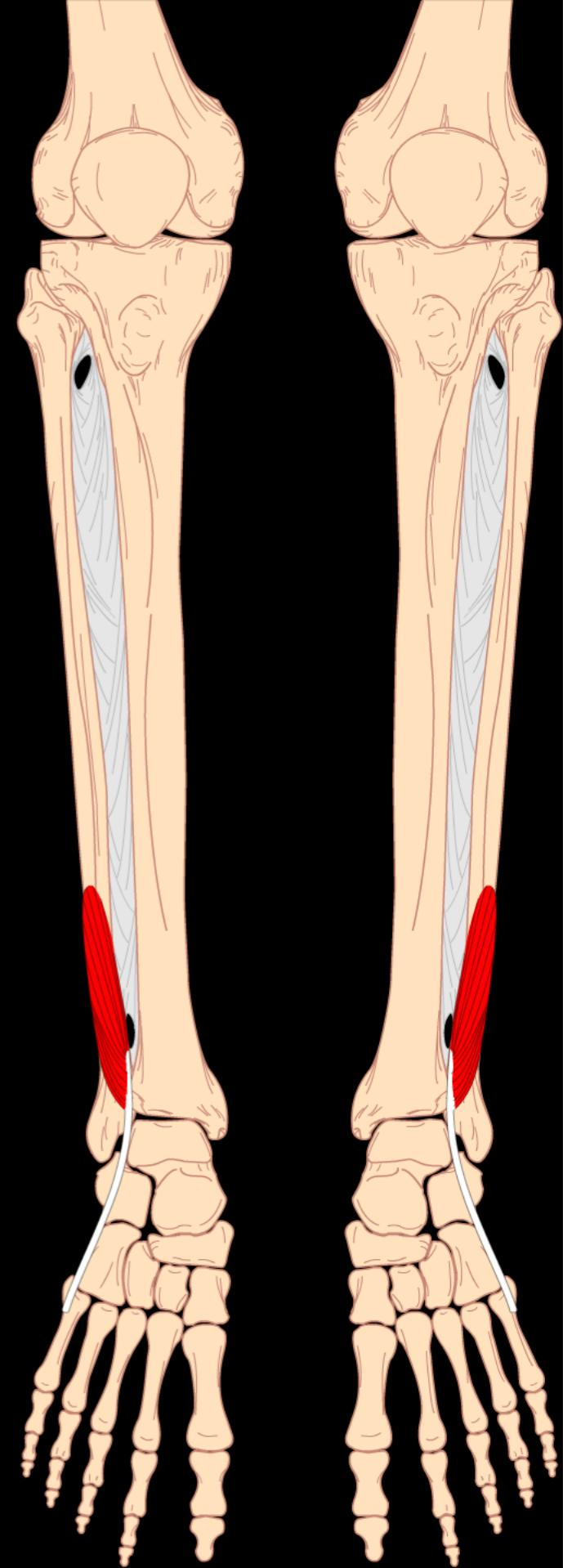

Inferior Limb

Anterior Crural Compartment

Fibularis tertius

Topography

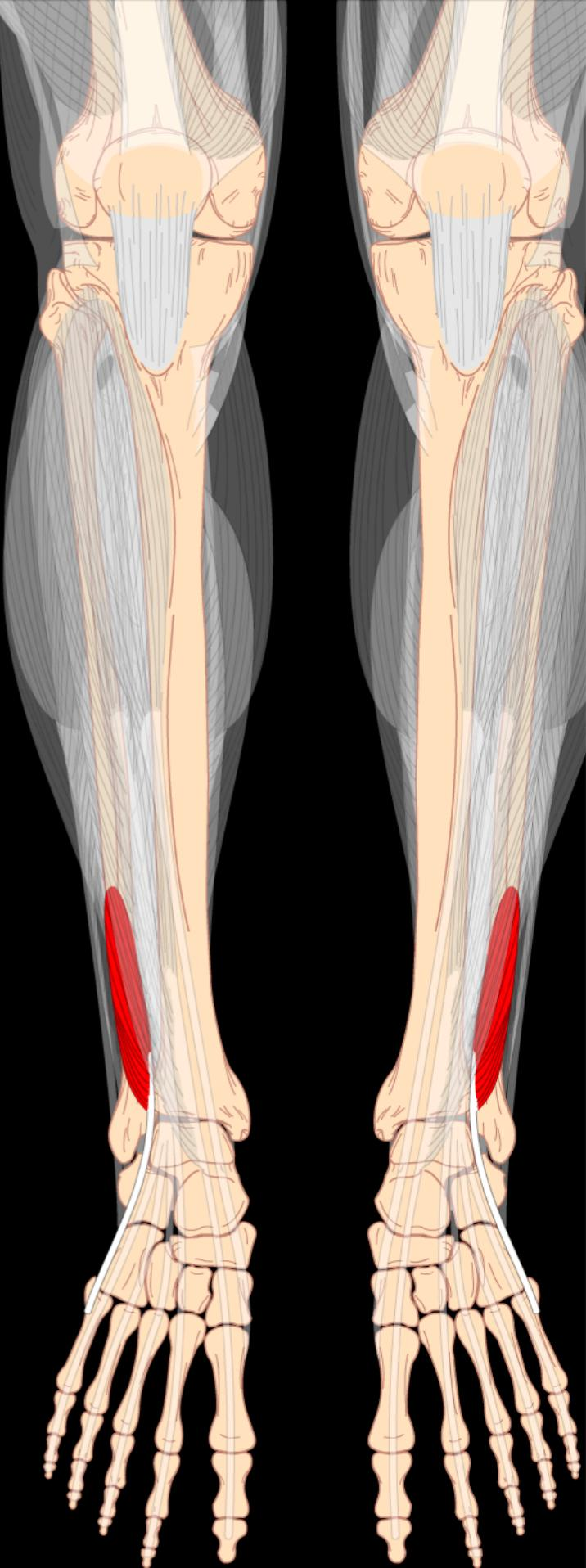

Inferior Limb

Anterior Crural Compartment

Fibularis tertius

Topography



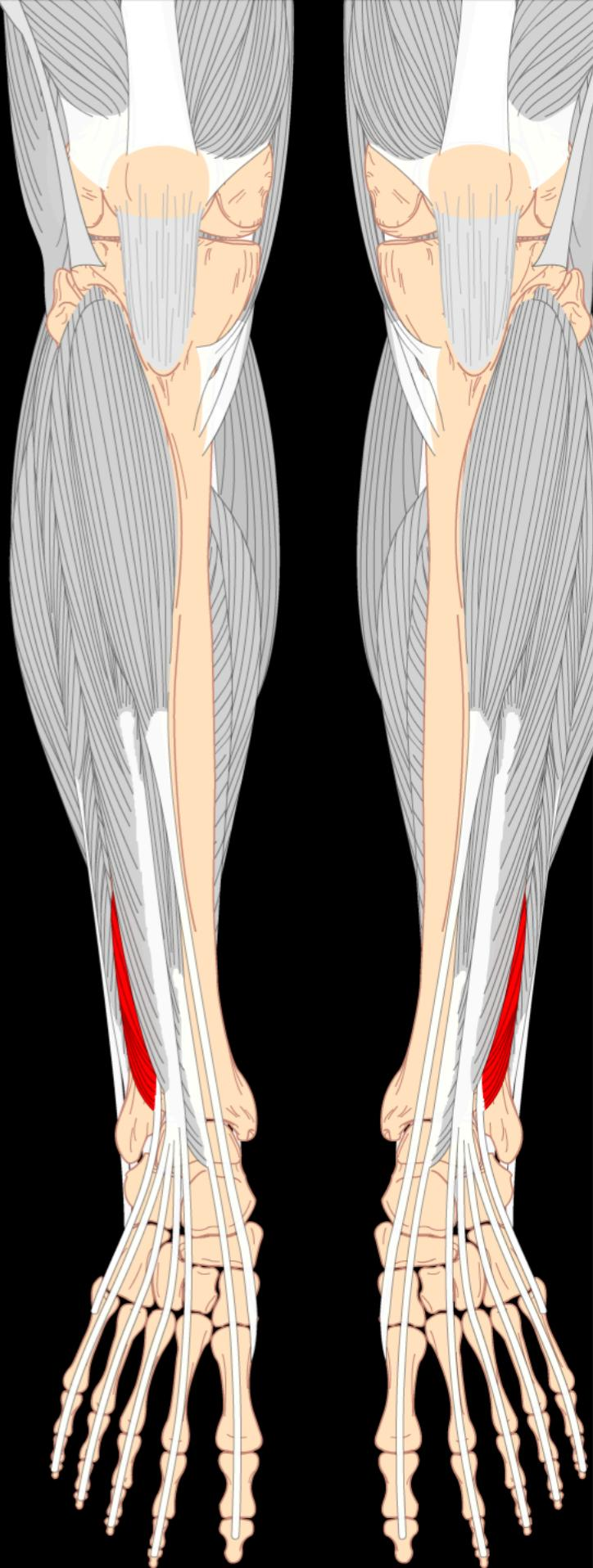

Inferior Limb

Anterior Crural Compartment

Summary



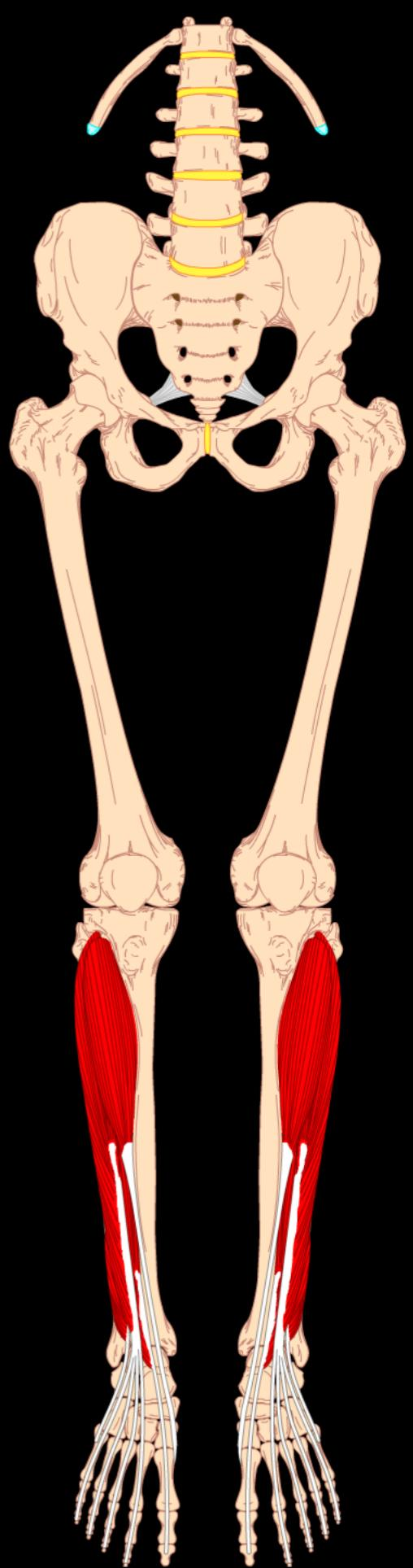

Inferior Limb

Anterior Crural Compartment

Summary

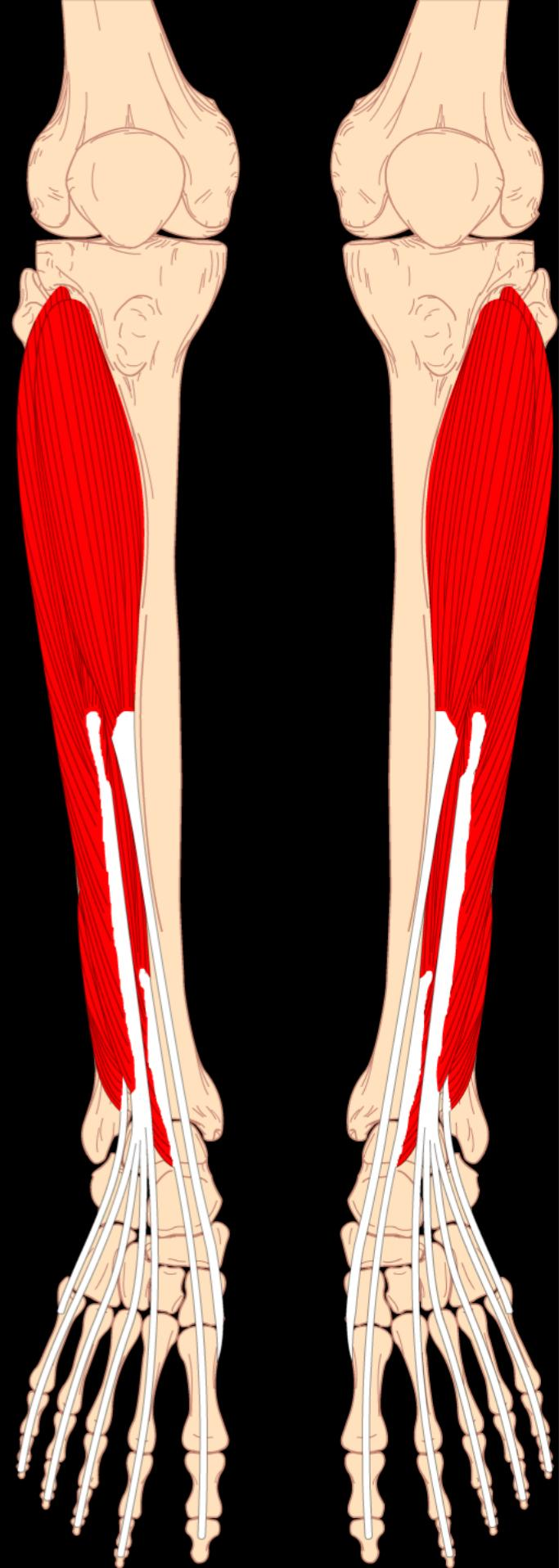

Inferior Limb

Anterior Crural Compartment

Summary

Topography

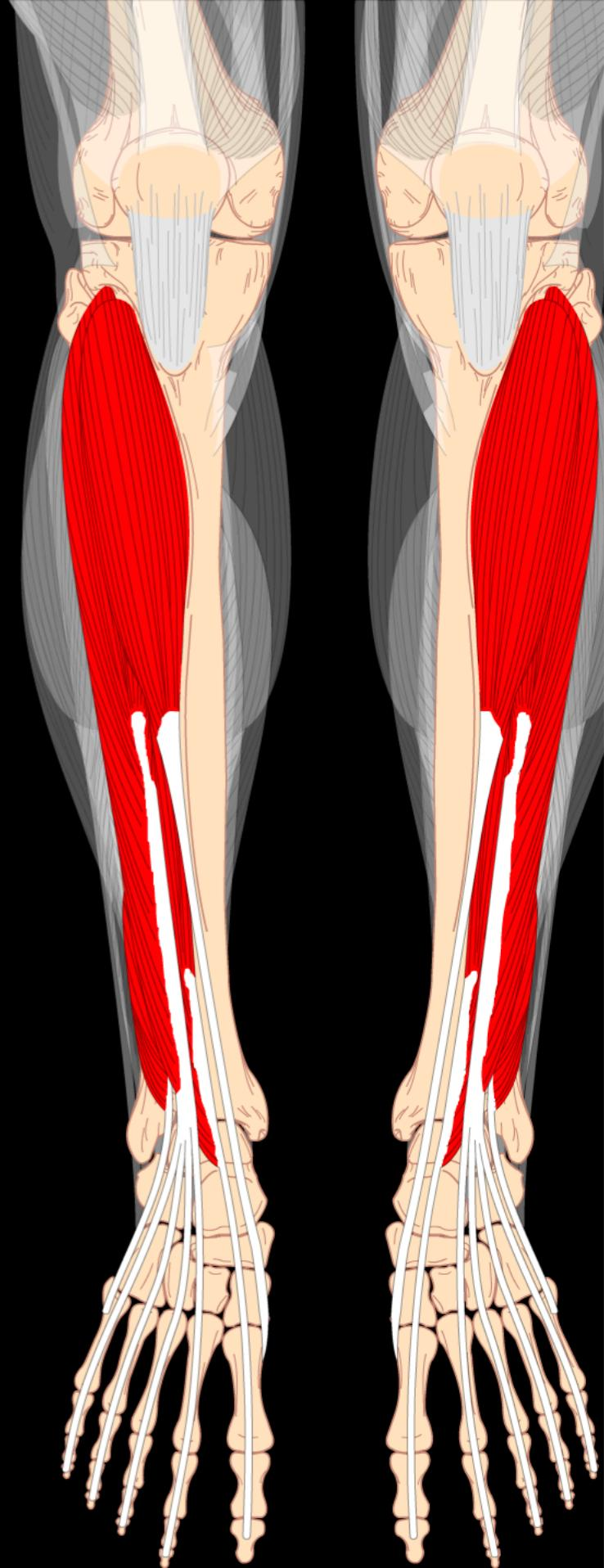

Inferior Limb

Anterior Crural Compartment

Summary

Topography



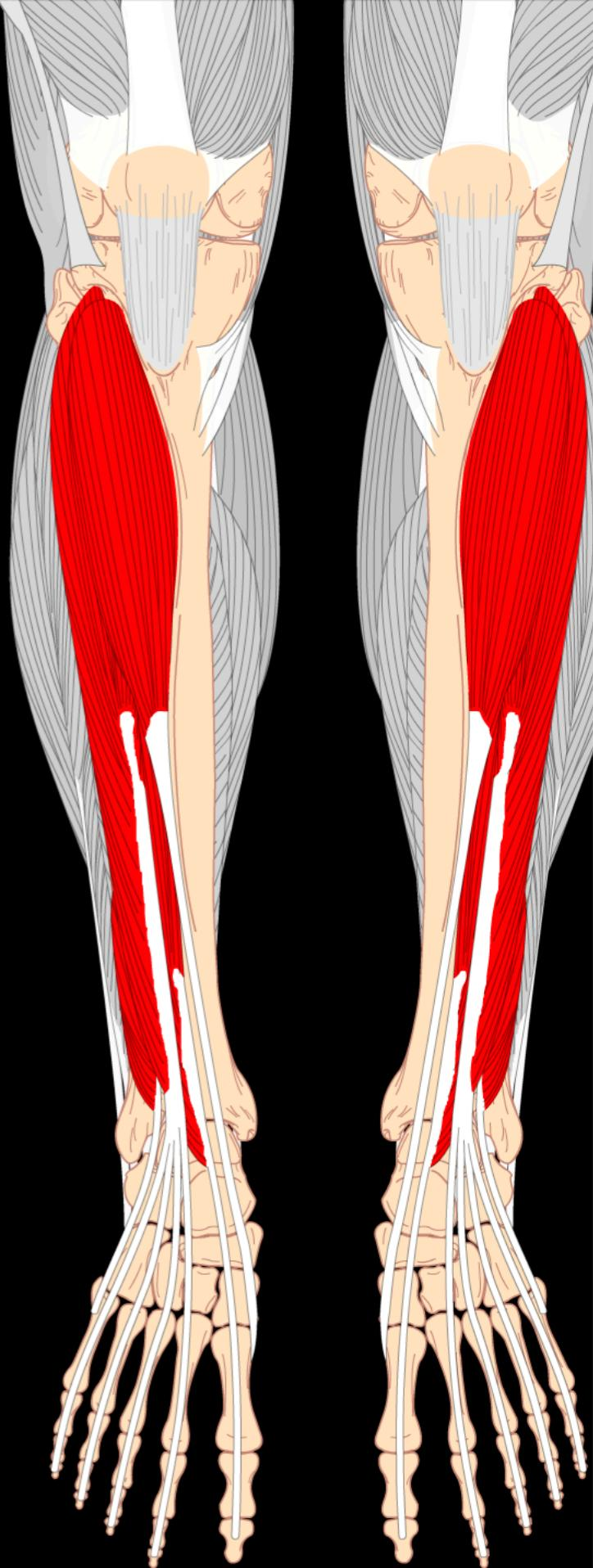

Inferior Limb

Muscle Innervation

Deep fibular nerve

Anterior crural compartment muscles

Dorsal foot muscles



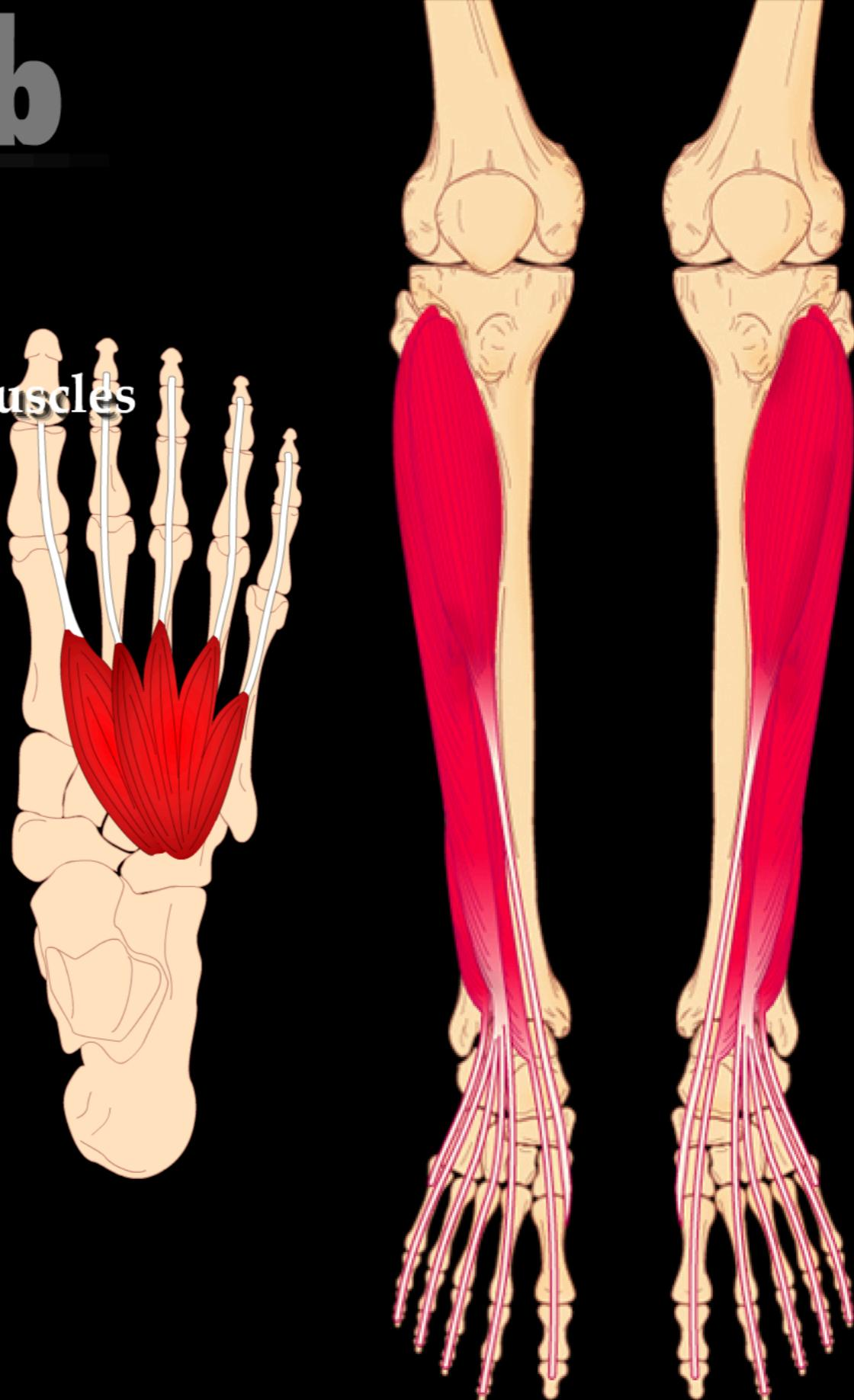

Inferior Limb

Lateral Crural Compartment

Fibularis longus



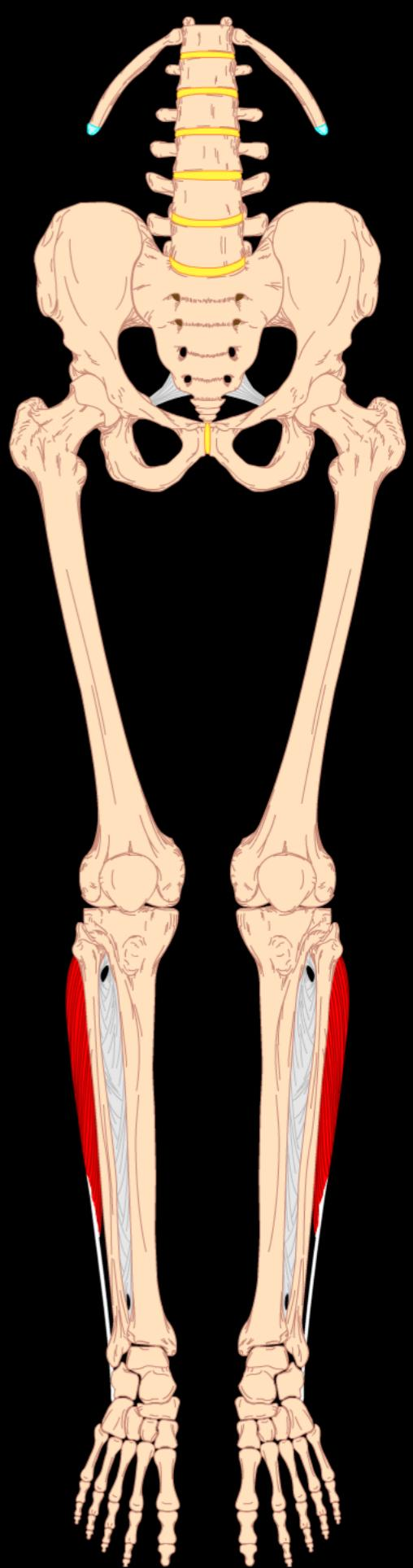

Inferior Limb

Lateral Crural Compartment

Fibularis longus

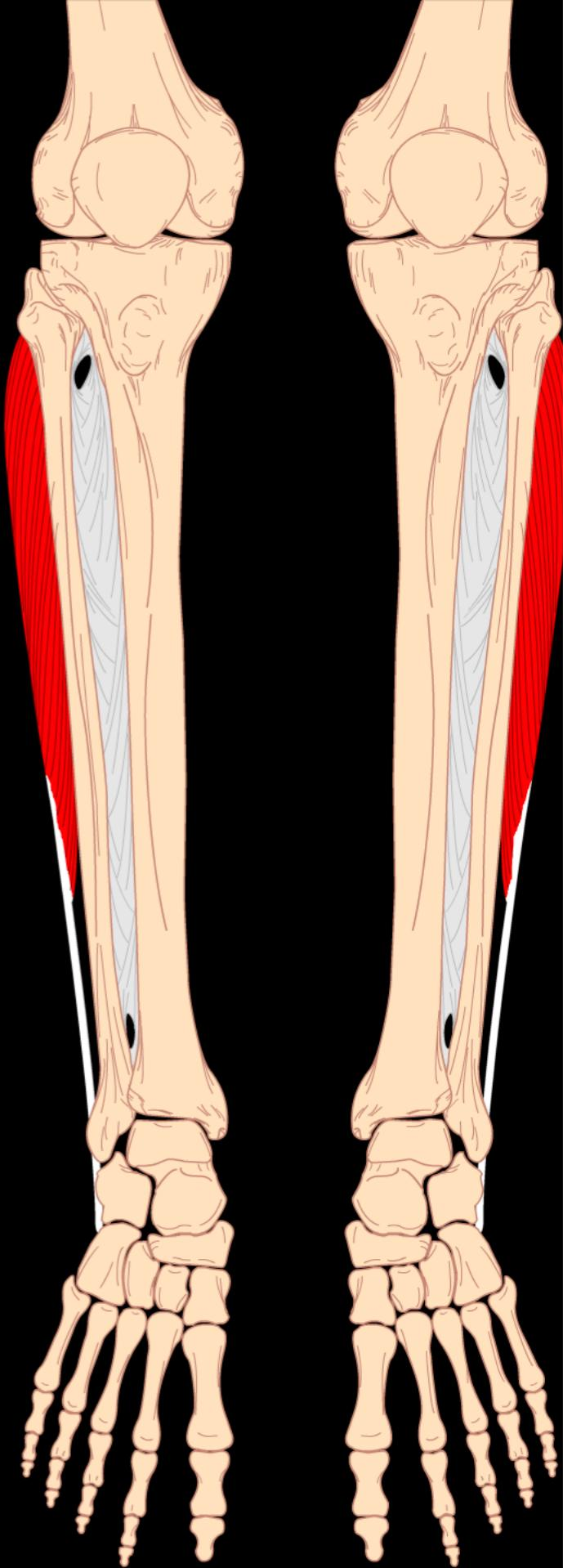

Inferior Limb

Lateral Crural Compartment

Fibularis longus

Topography

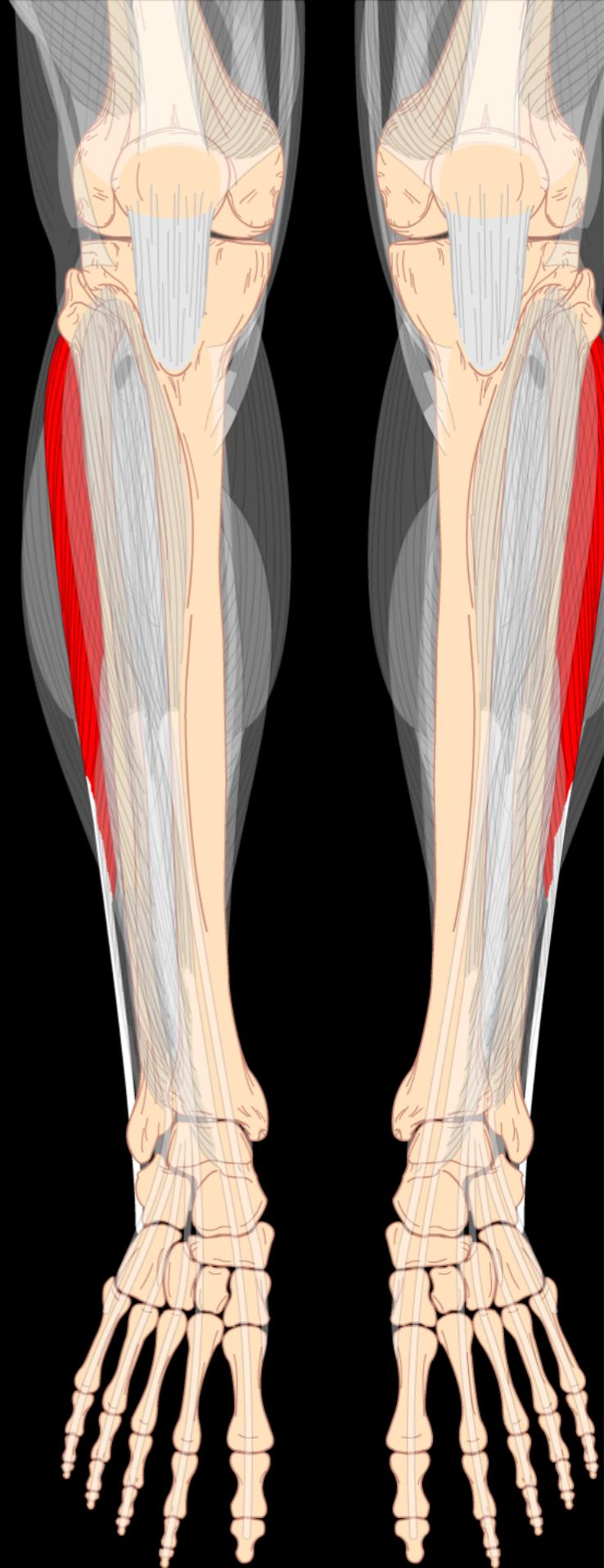

Inferior Limb

Lateral Crural Compartment

Fibularis longus

Topography



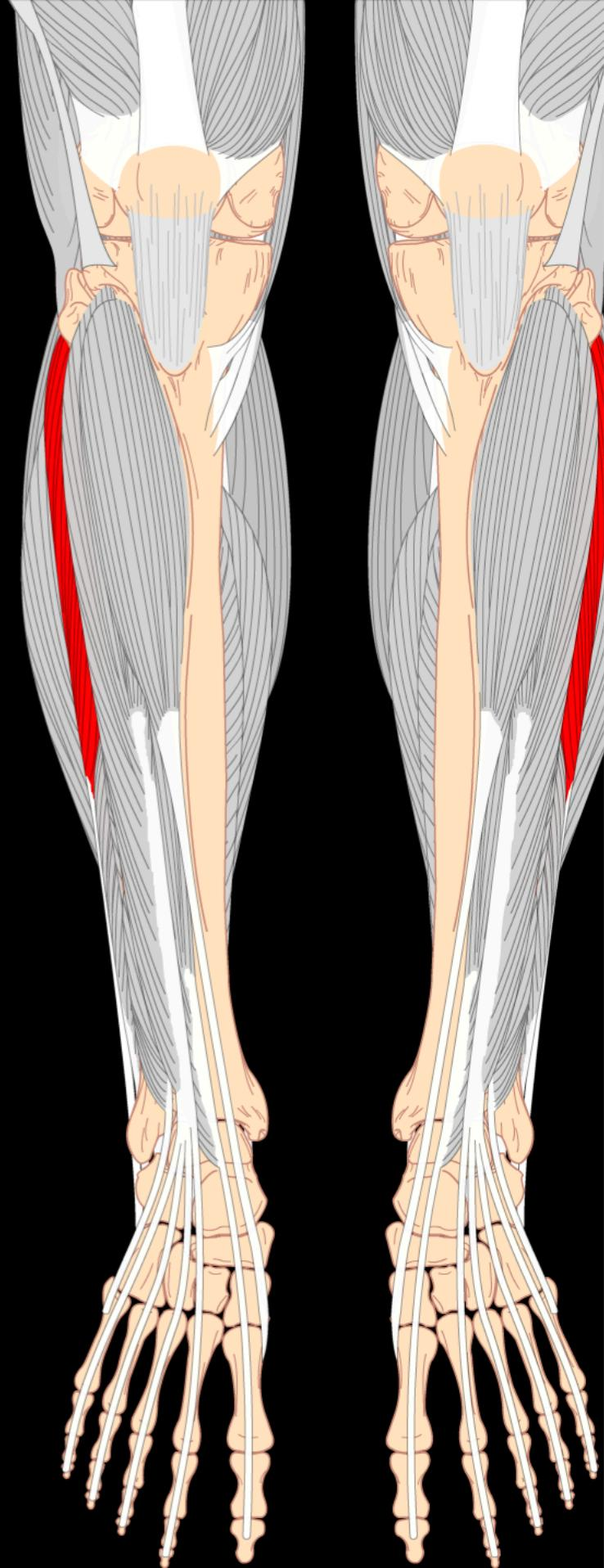

Inferior Limb

Lateral Crural Compartment

Fibularis brevis



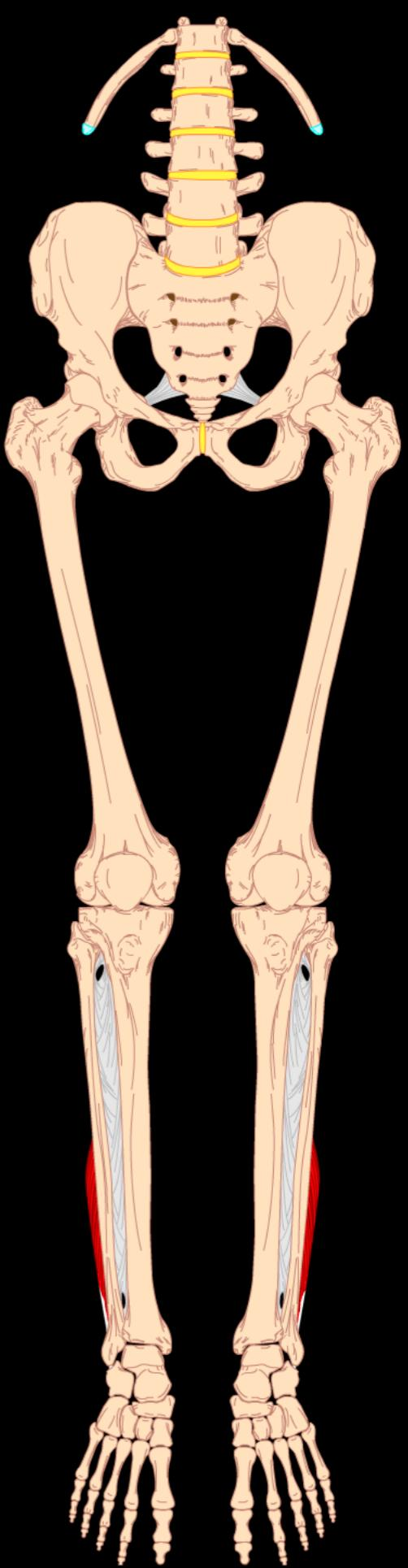

Inferior Limb

Lateral Crural Compartment

Fibularis brevis



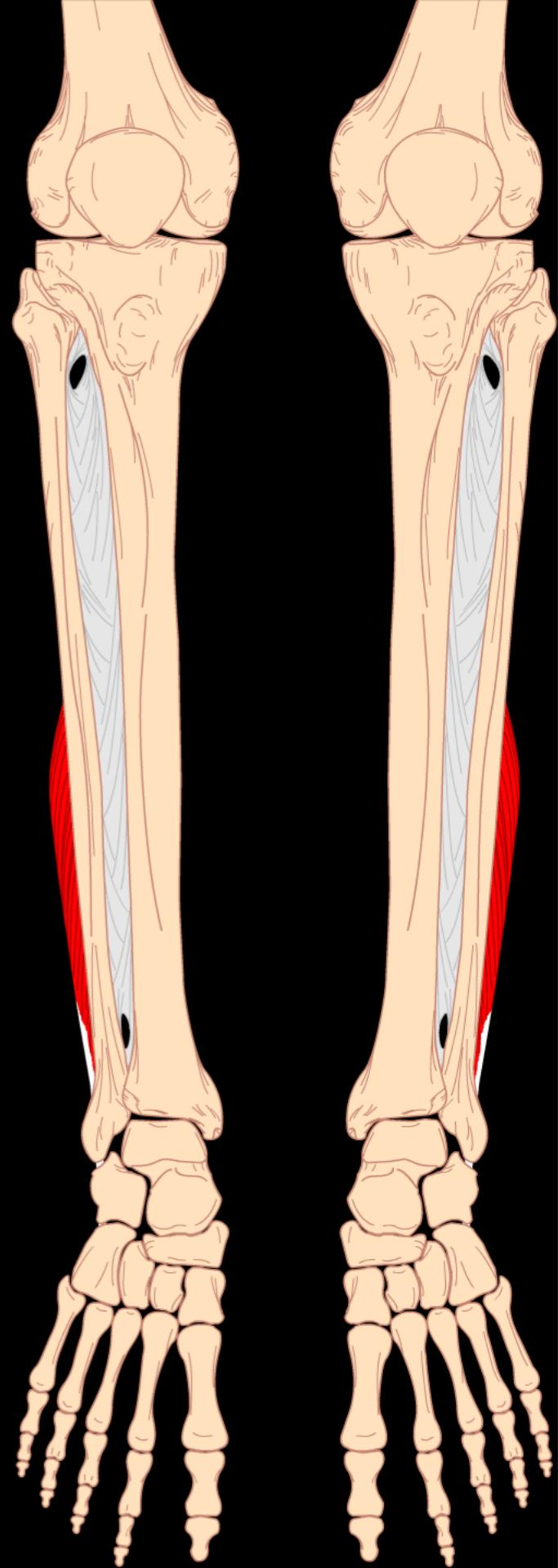

Inferior Limb

Lateral Crural Compartment

Fibularis brevis



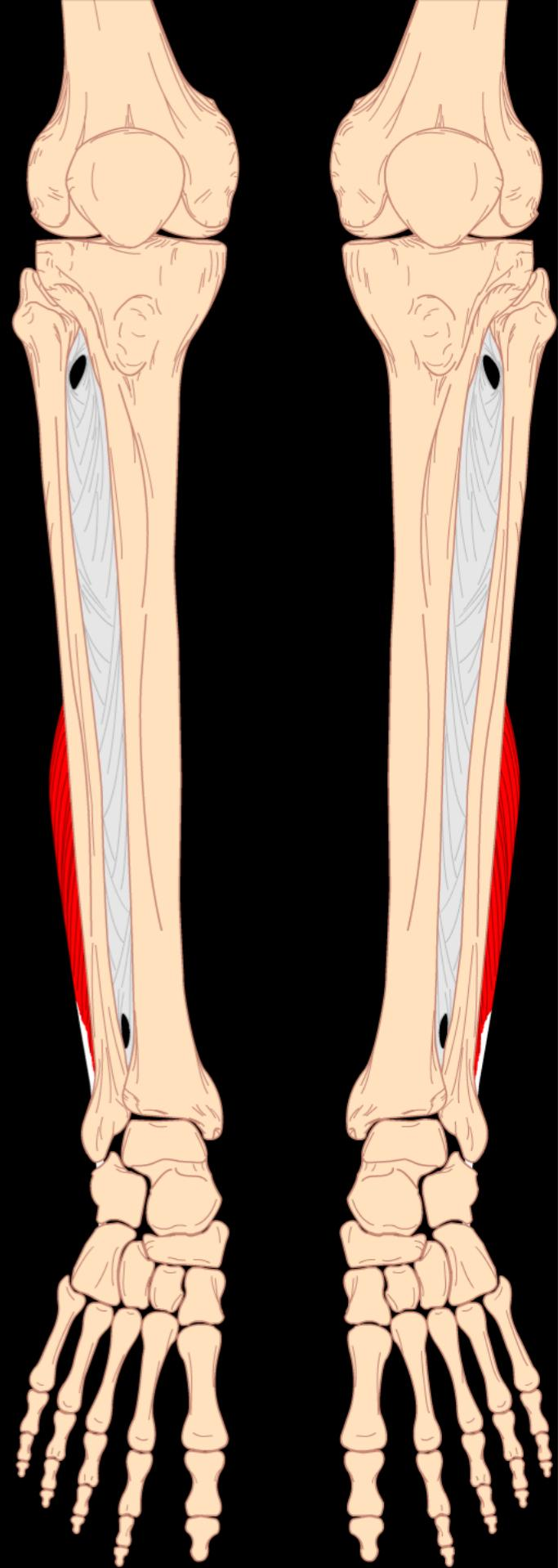

Inferior Limb

Lateral Crural Compartment

Fibularis brevis

Topography

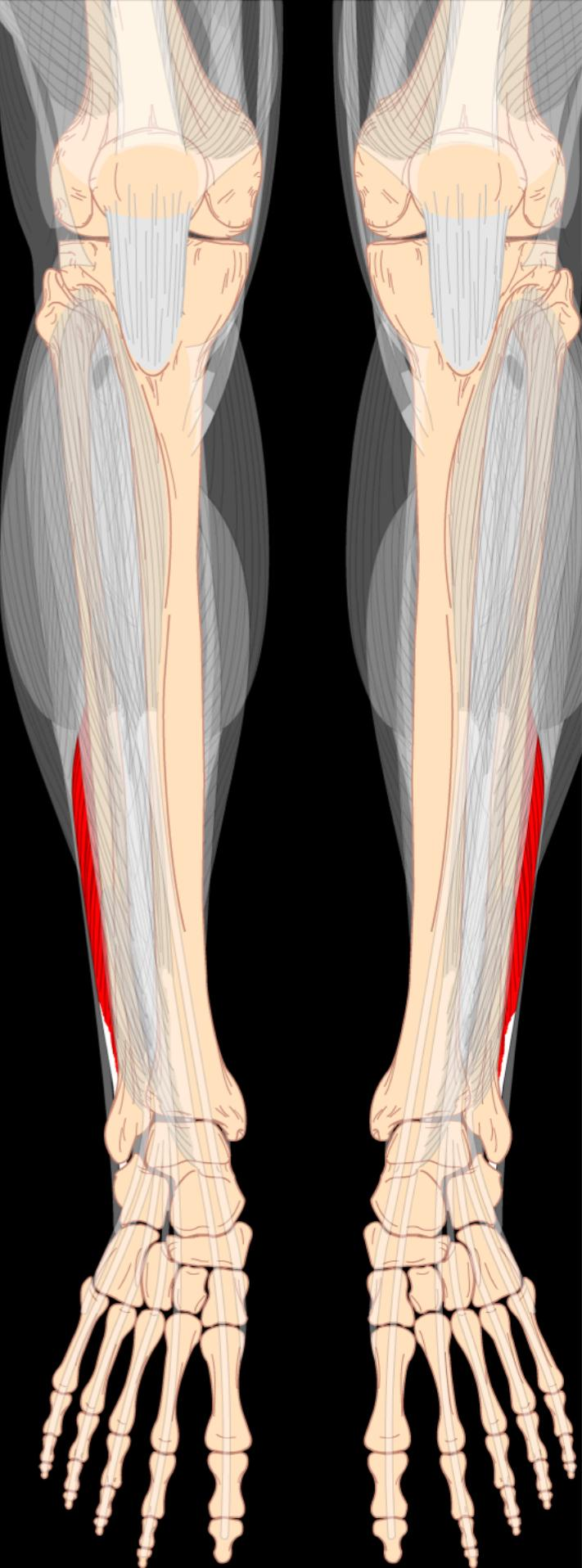

Inferior Limb

Lateral Crural Compartment

Fibularis brevis

Topography



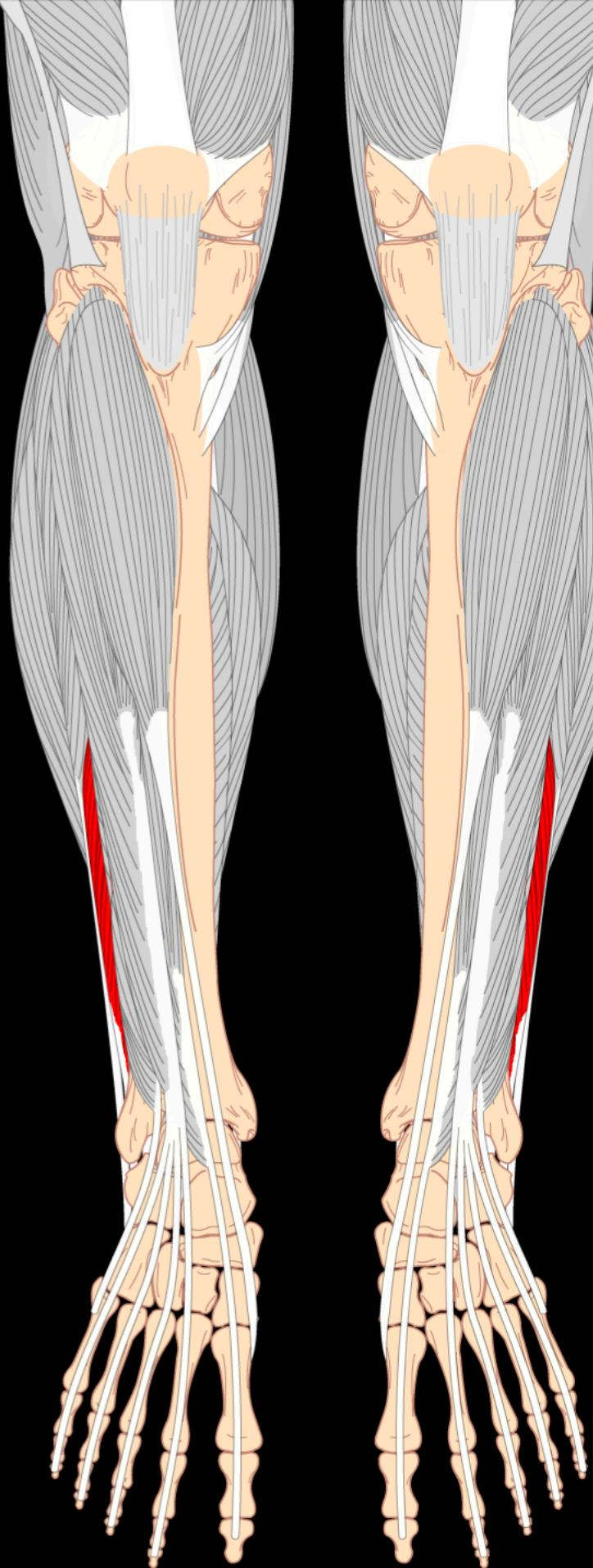

Inferior Limb

Lateral Crural Compartment

Summary



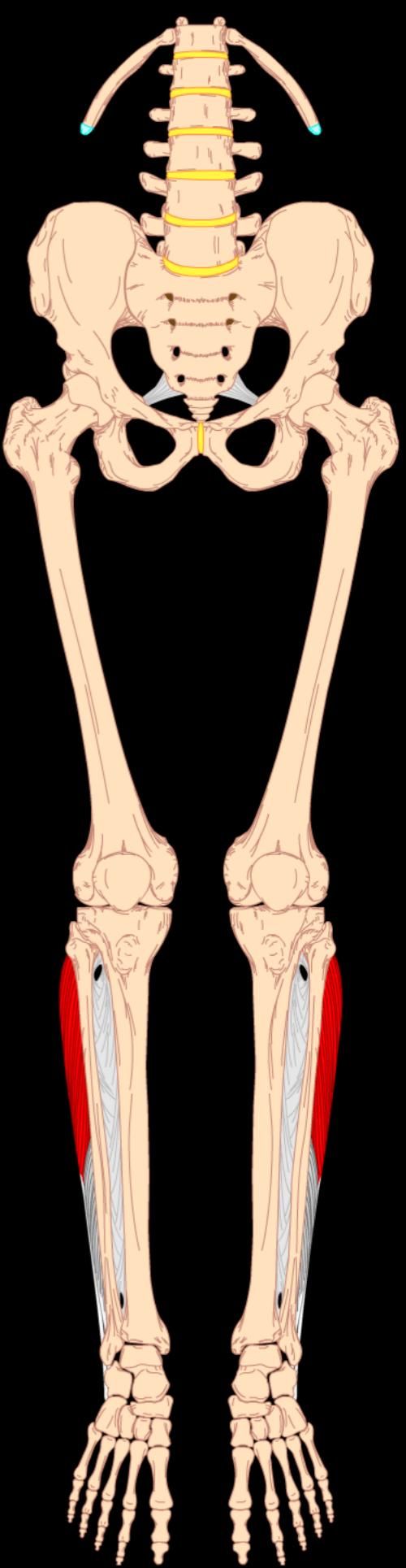

Inferior Limb

Lateral Crural Compartment

Summary

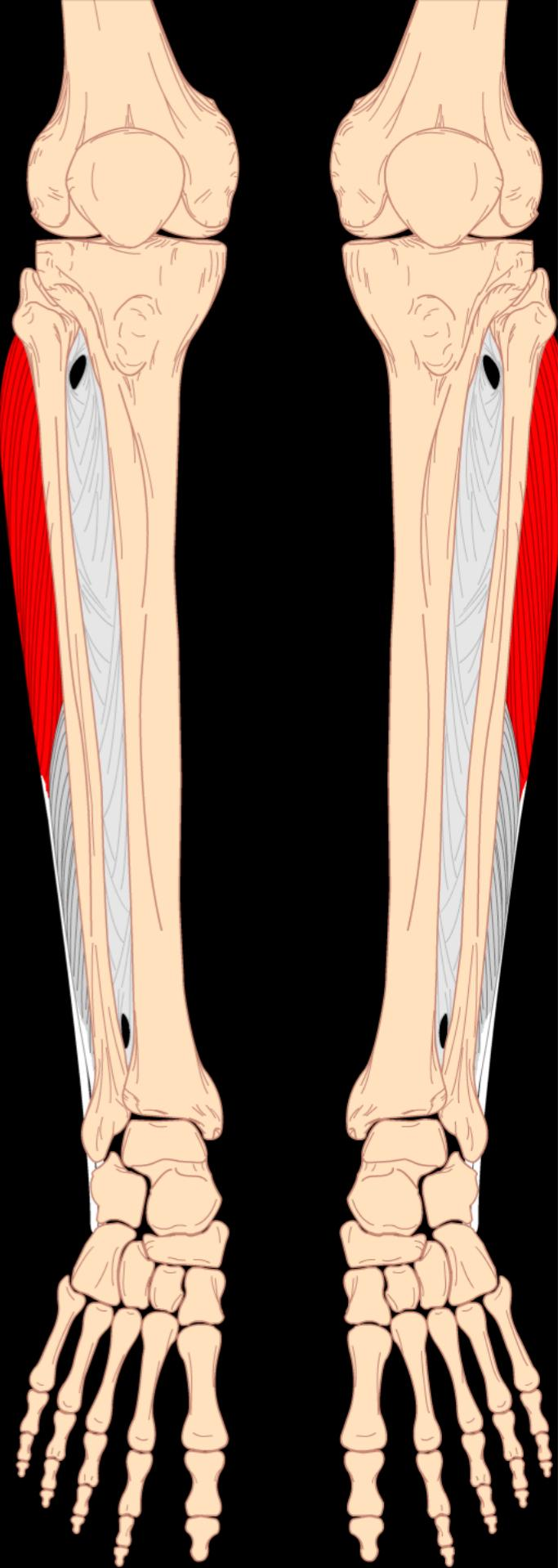

Inferior Limb

Lateral Crural Compartment

Summary

Topography

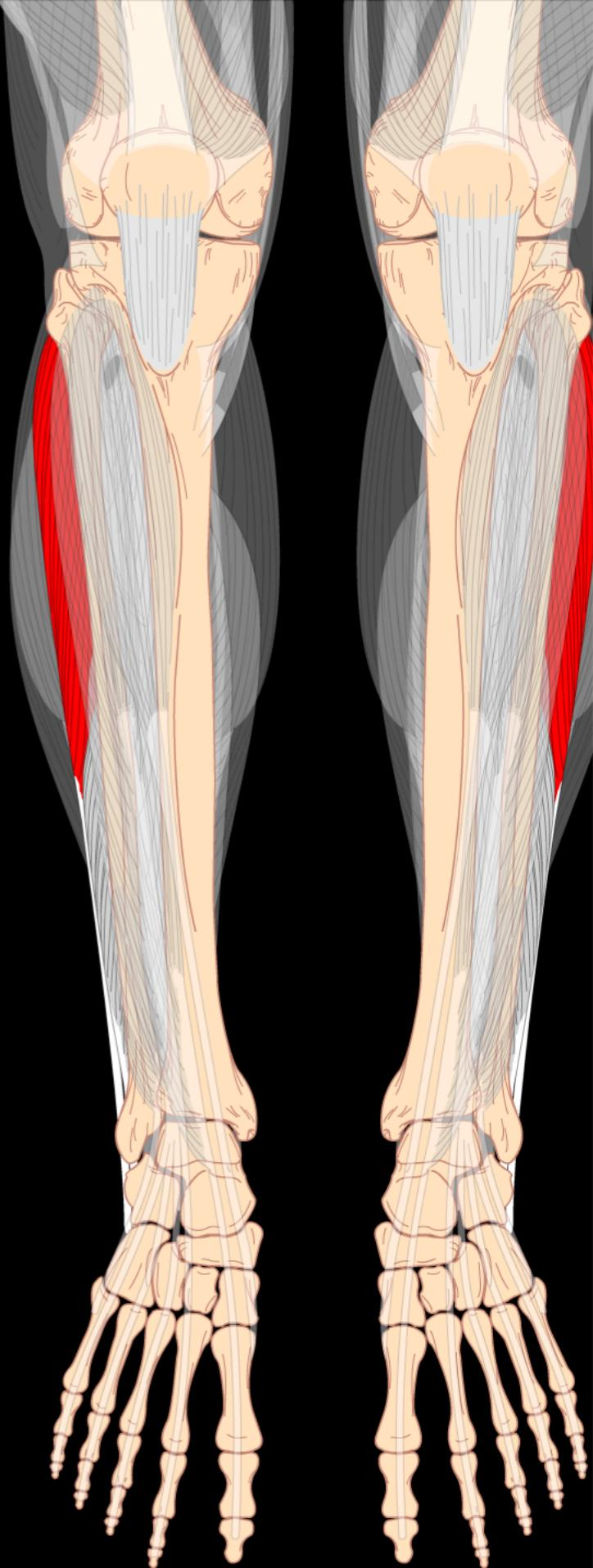

Inferior Limb

Lateral Crural Compartment

Summary

Topography

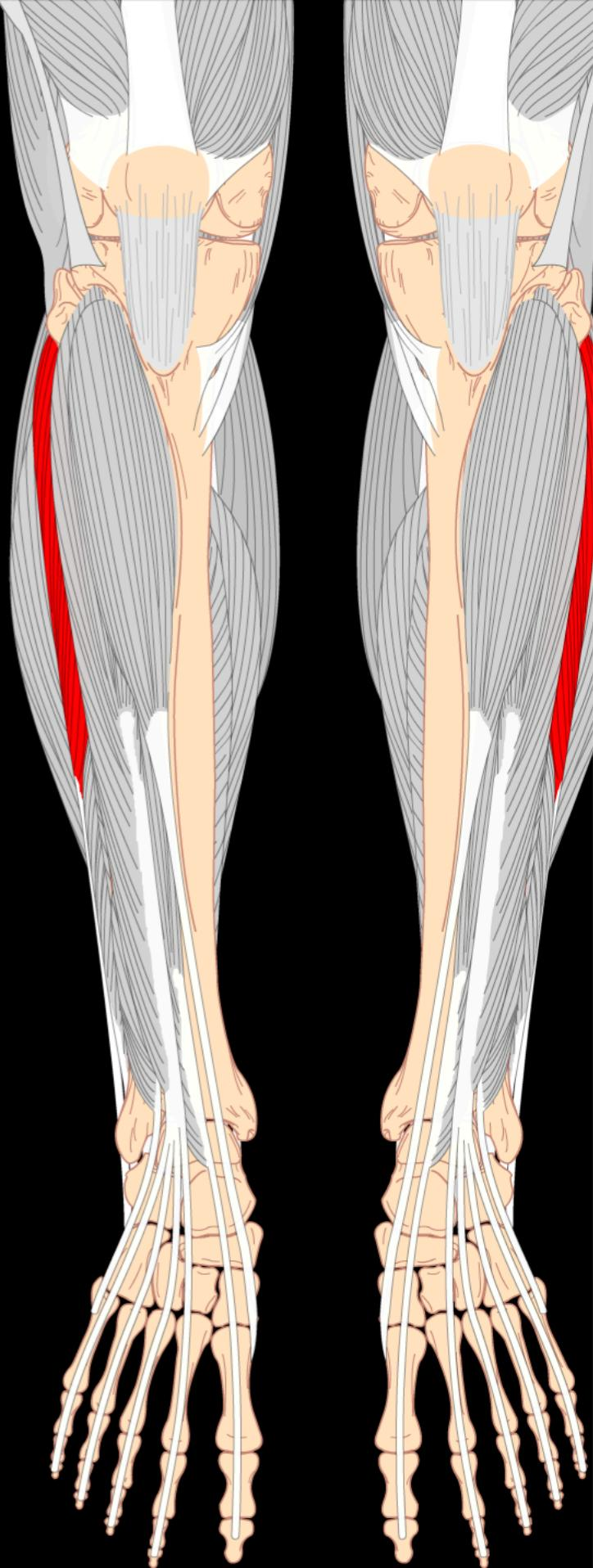

Inferior Limb

Muscle Innervation

Superficial fibular nerve

Lateral crural compartment muscles



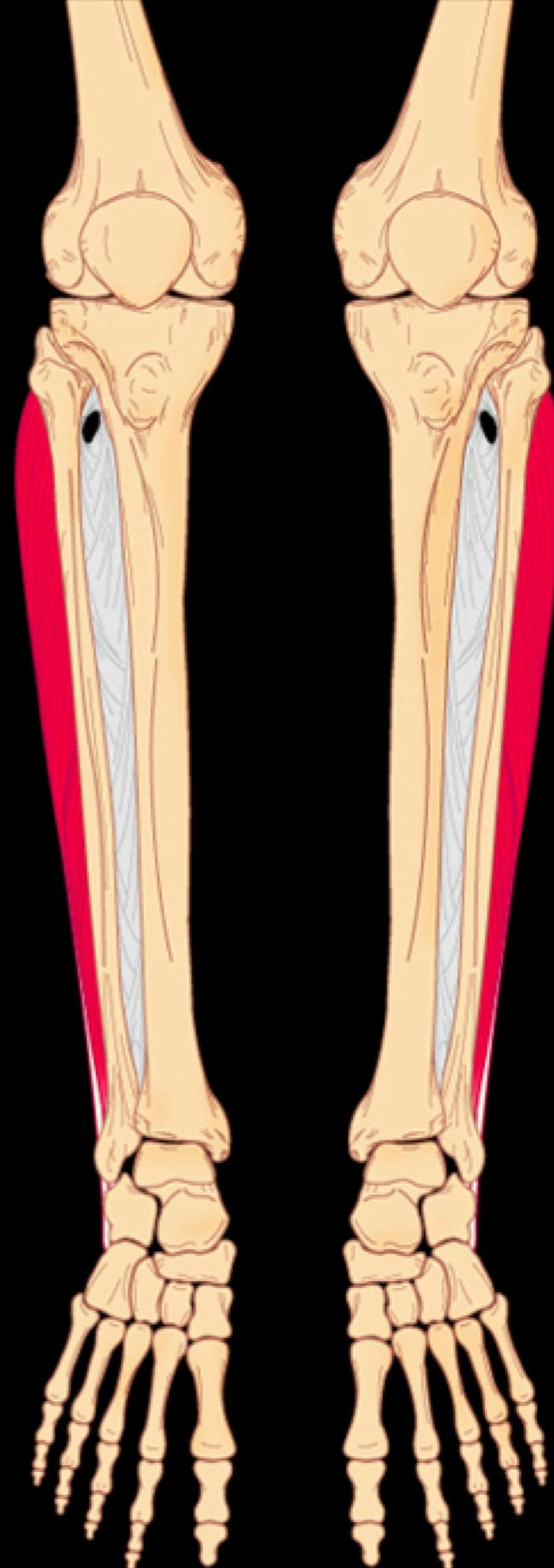

Inferior Limb

Posterior Crural Compartment

Tibialis posterior



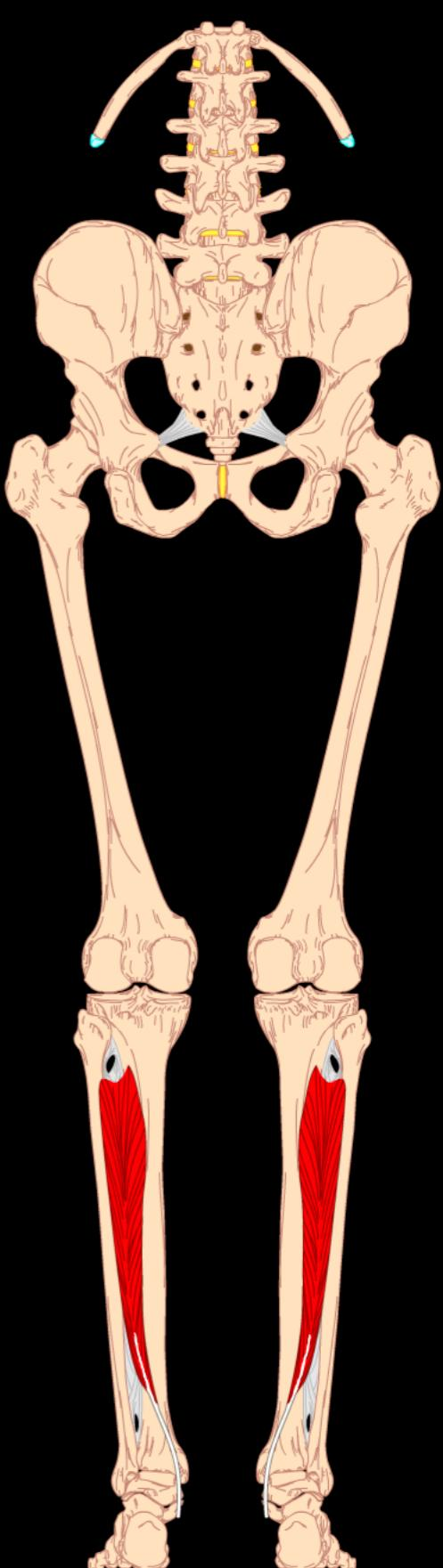

Inferior Limb

Posterior Crural Compartment

Tibialis posterior

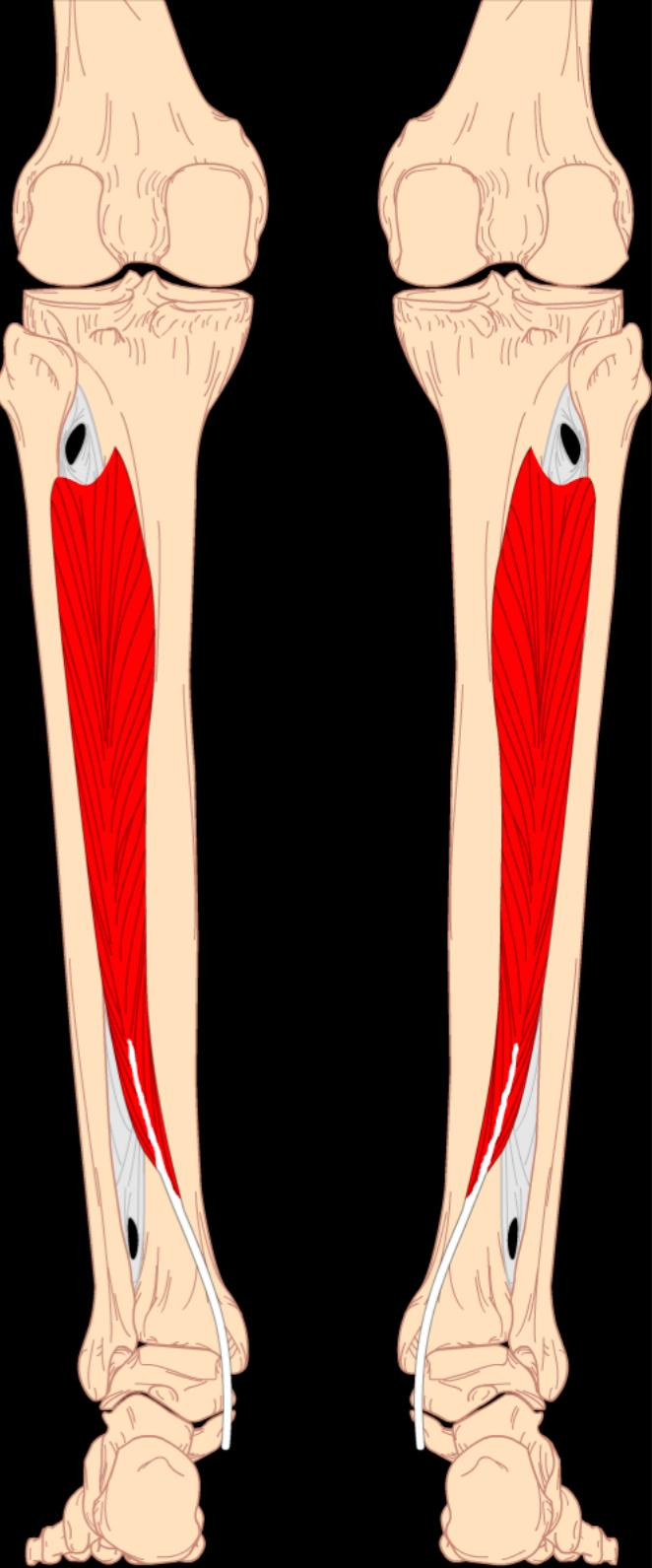

Inferior Limb

Posterior Crural Compartment

Tibialis posterior

Topography

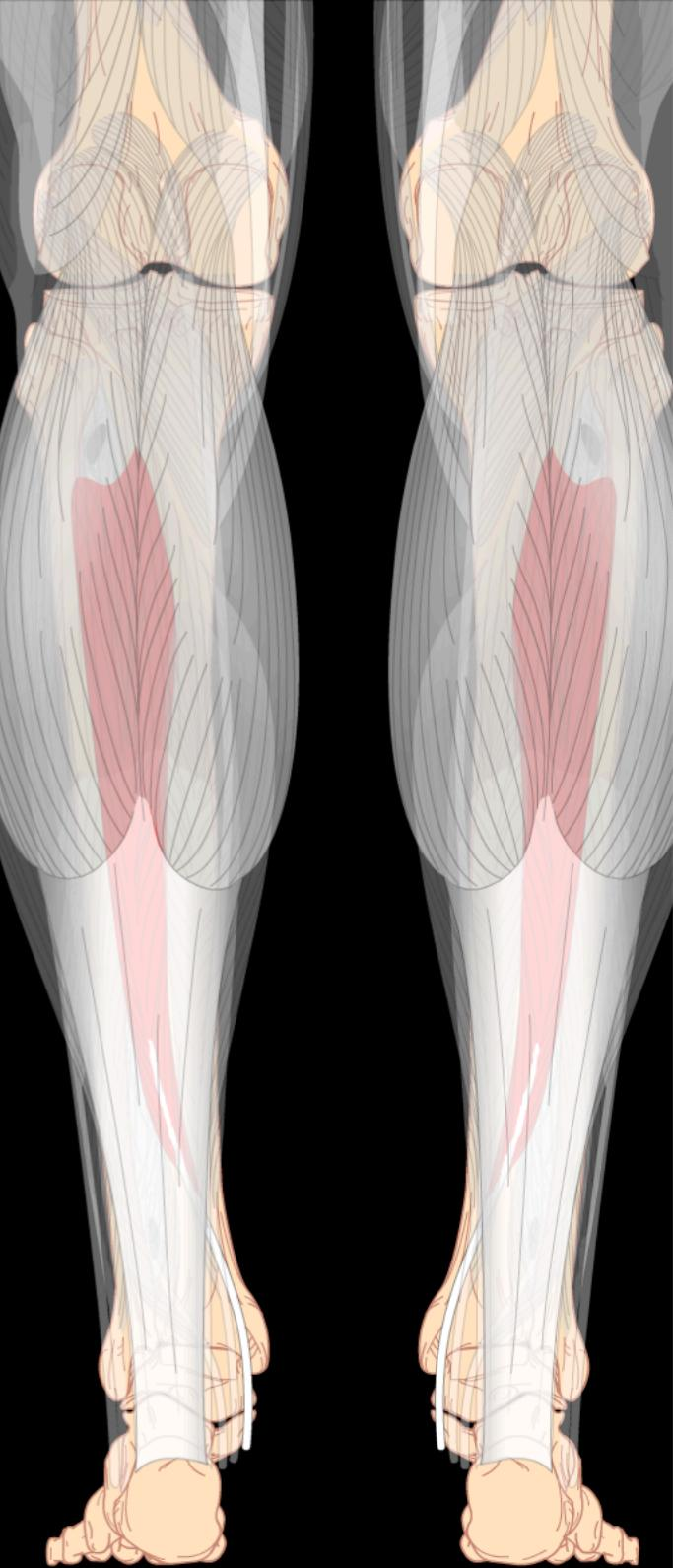

Inferior Limb

Posterior Crural Compartment

Tibialis posterior

Topography



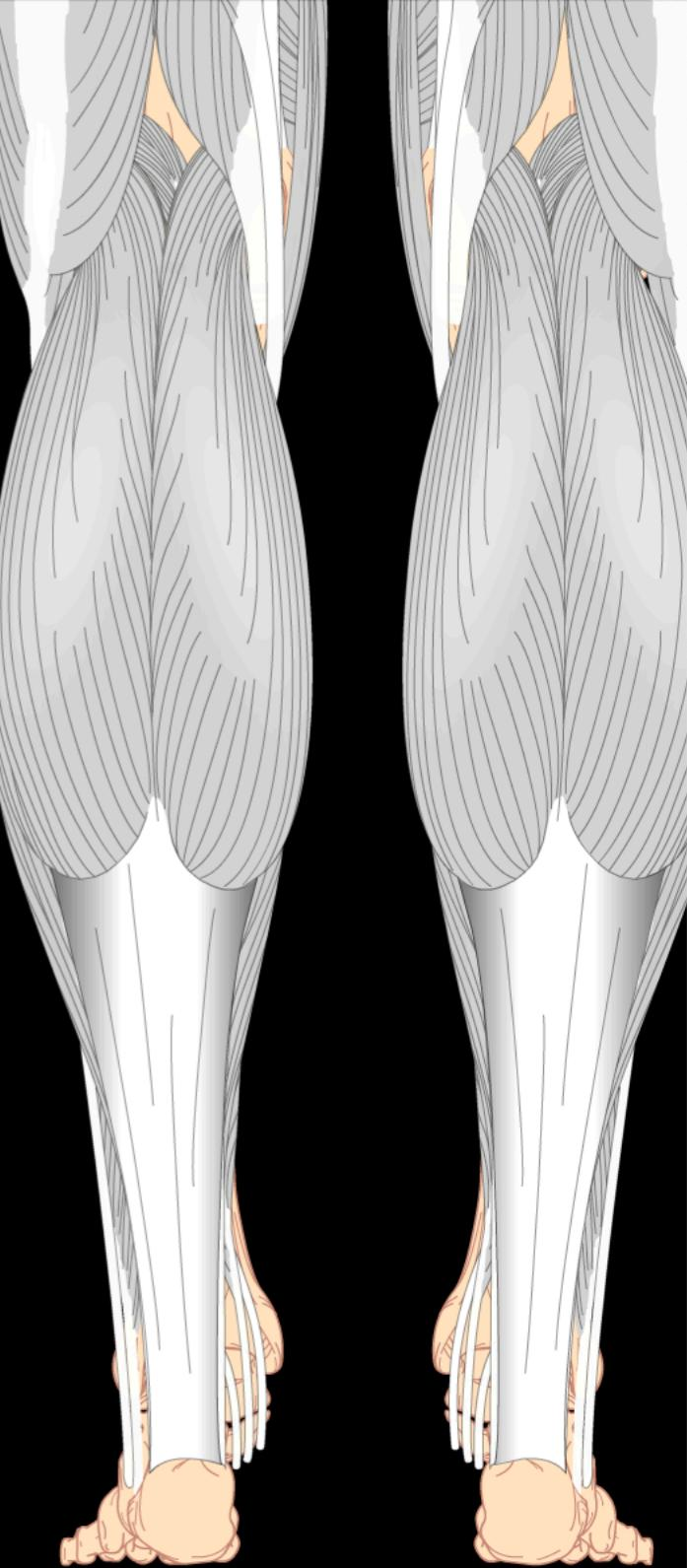

Inferior Limb

Posterior Crural Compartment

Flexor digitorum longus



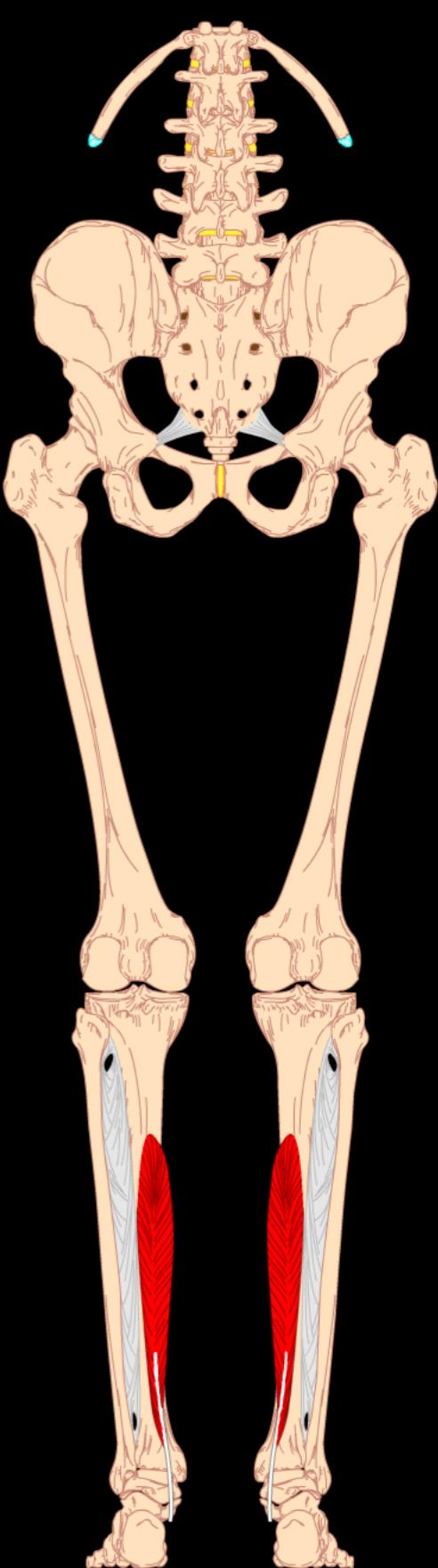

Inferior Limb

Posterior Crural Compartment

Flexor digitorum longus

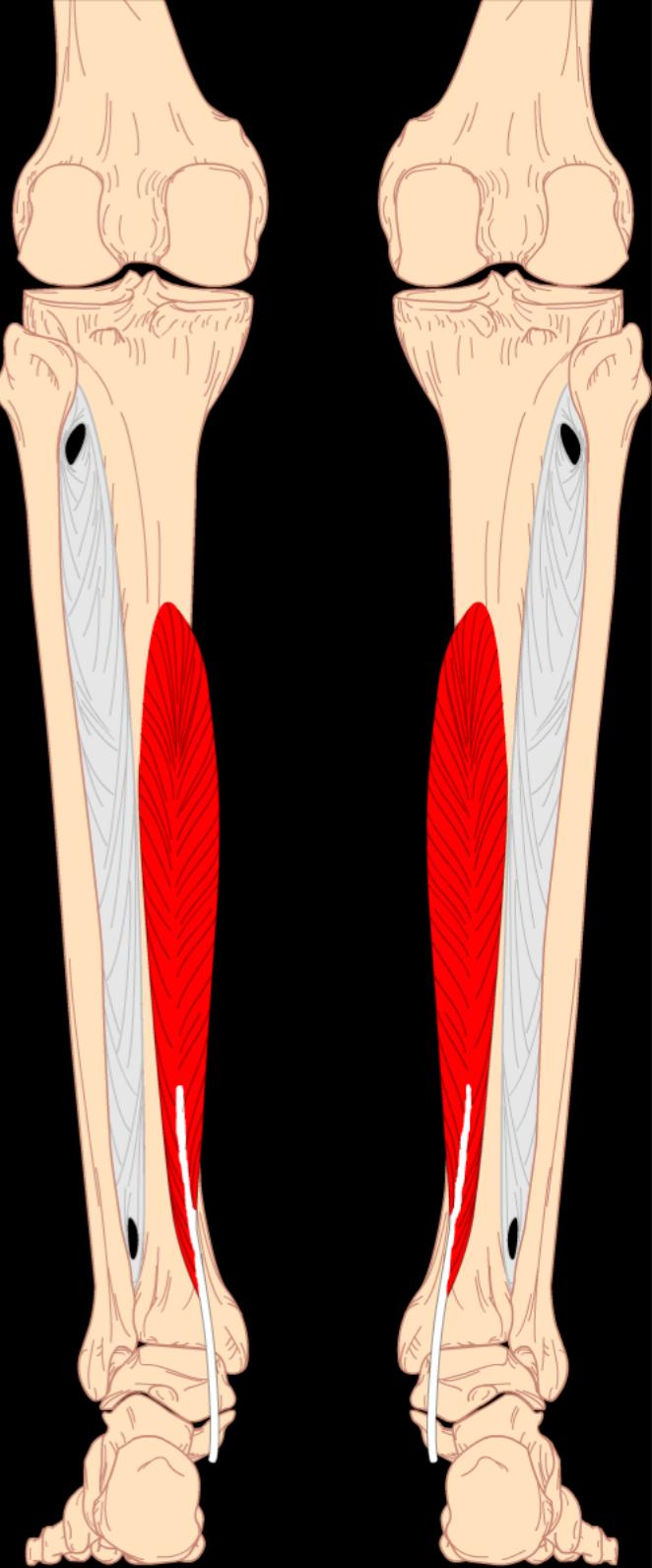

Inferior Limb

Posterior Crural Compartment

Flexor digitorum longus

Topography

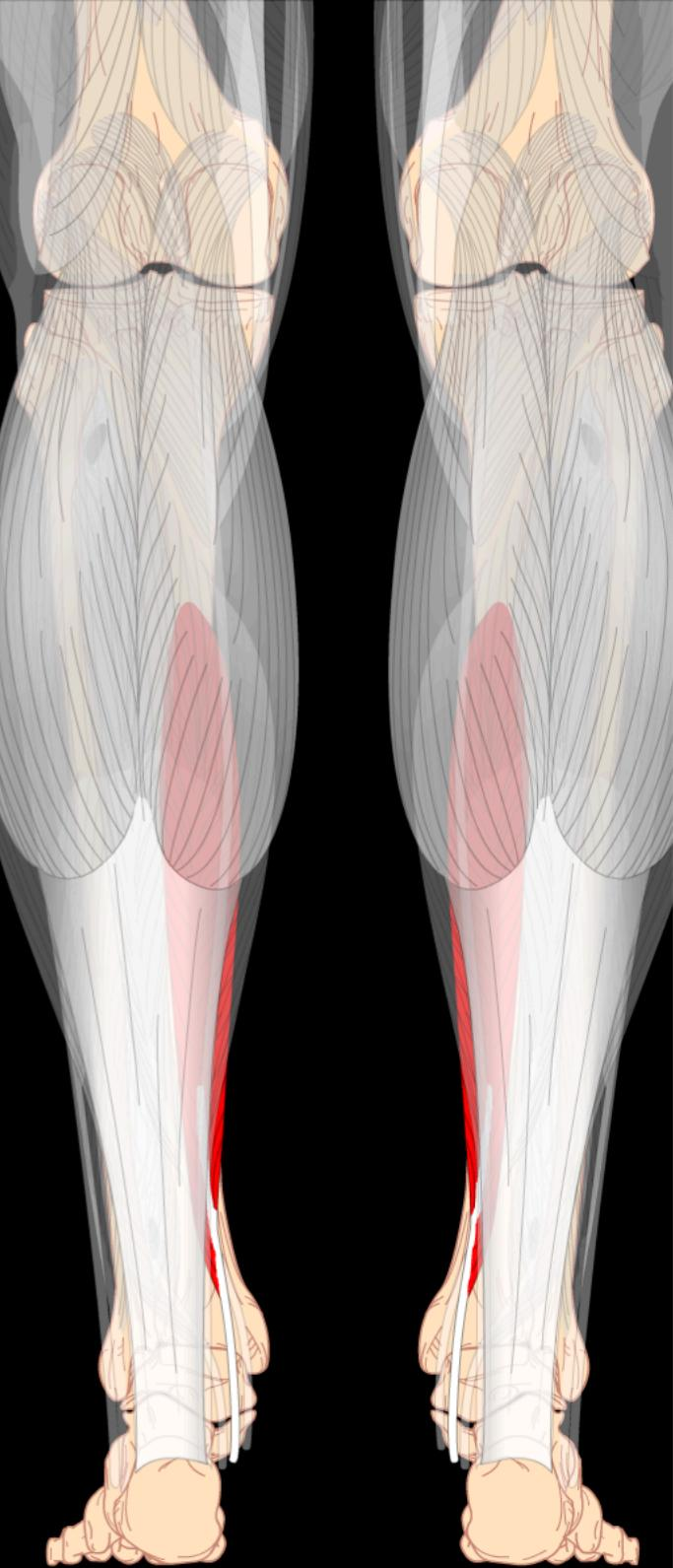

Inferior Limb

Posterior Crural Compartment

Flexor digitorum longus

Topography



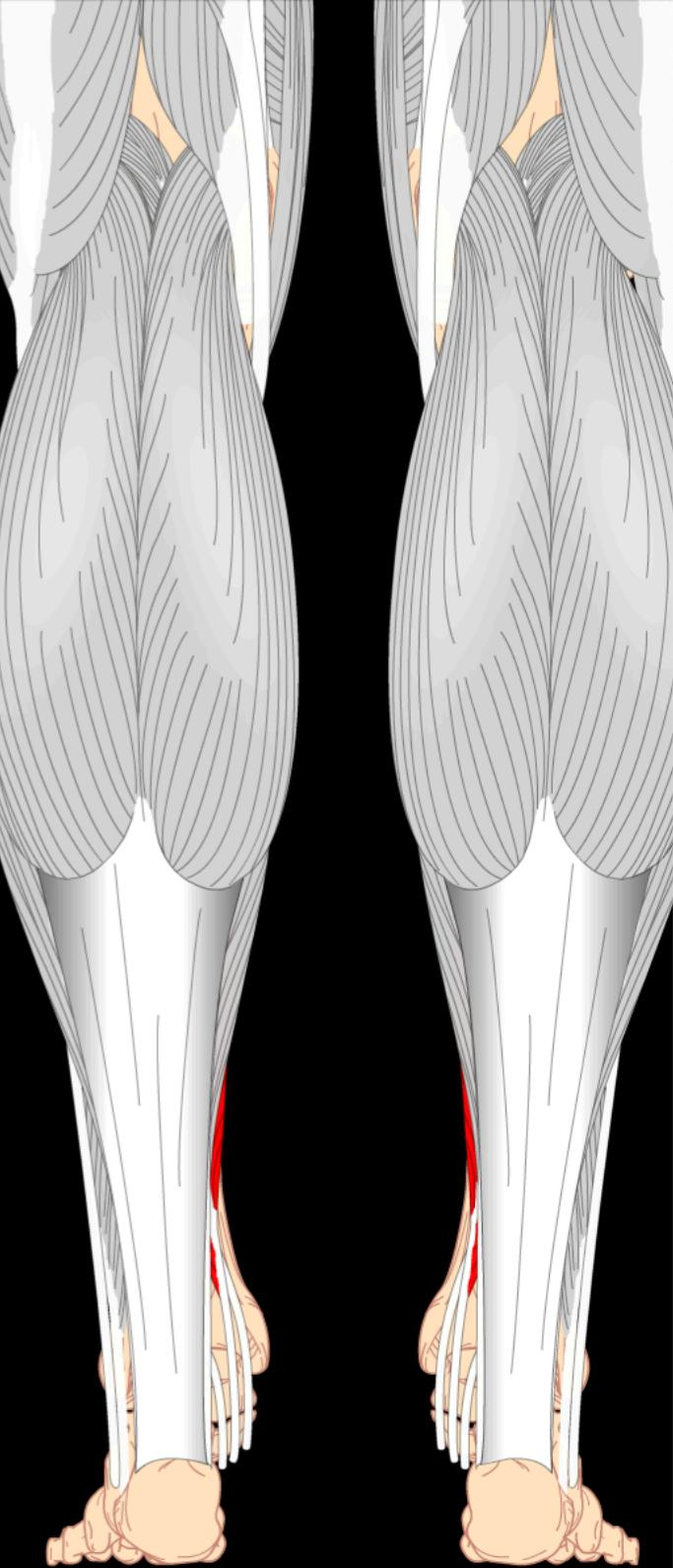

Inferior Limb

Posterior Crural Compartment

Flexor hallucis longus



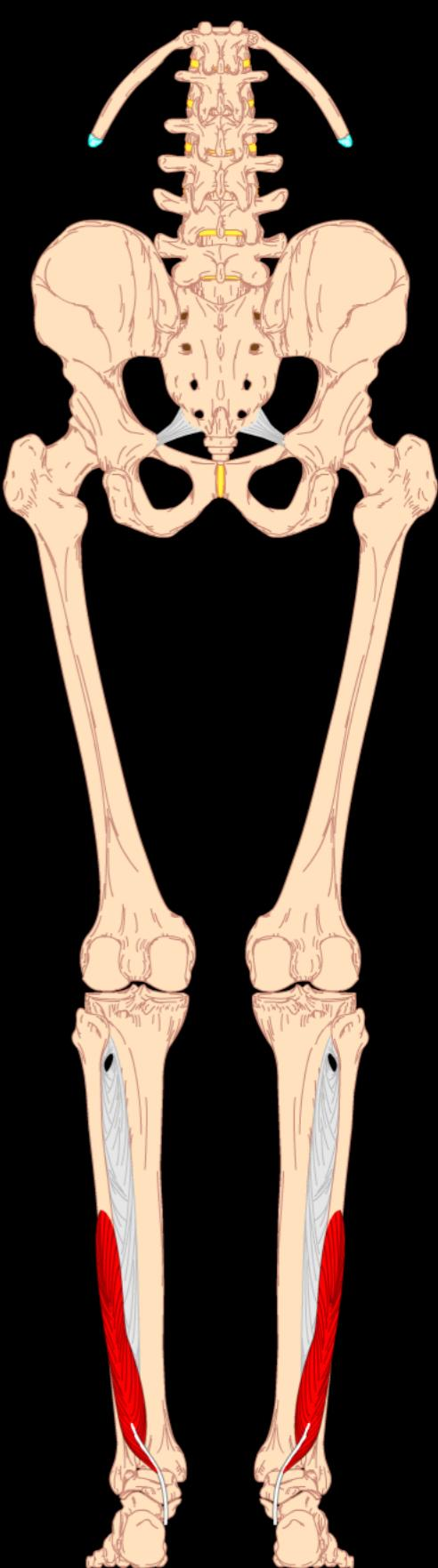

Inferior Limb

Posterior Crural Compartment

Flexor hallucis longus

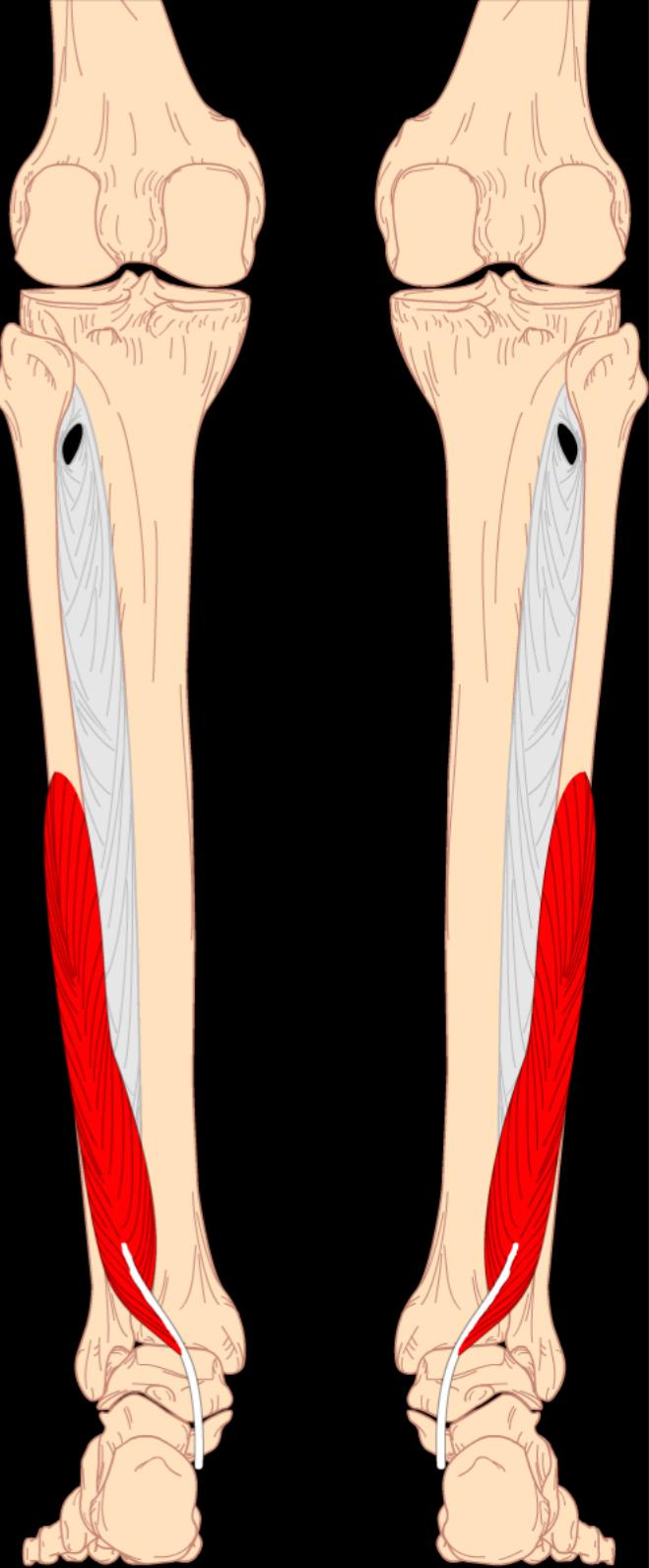

Inferior Limb

Posterior Crural Compartment

Flexor hallucis longus

Topography

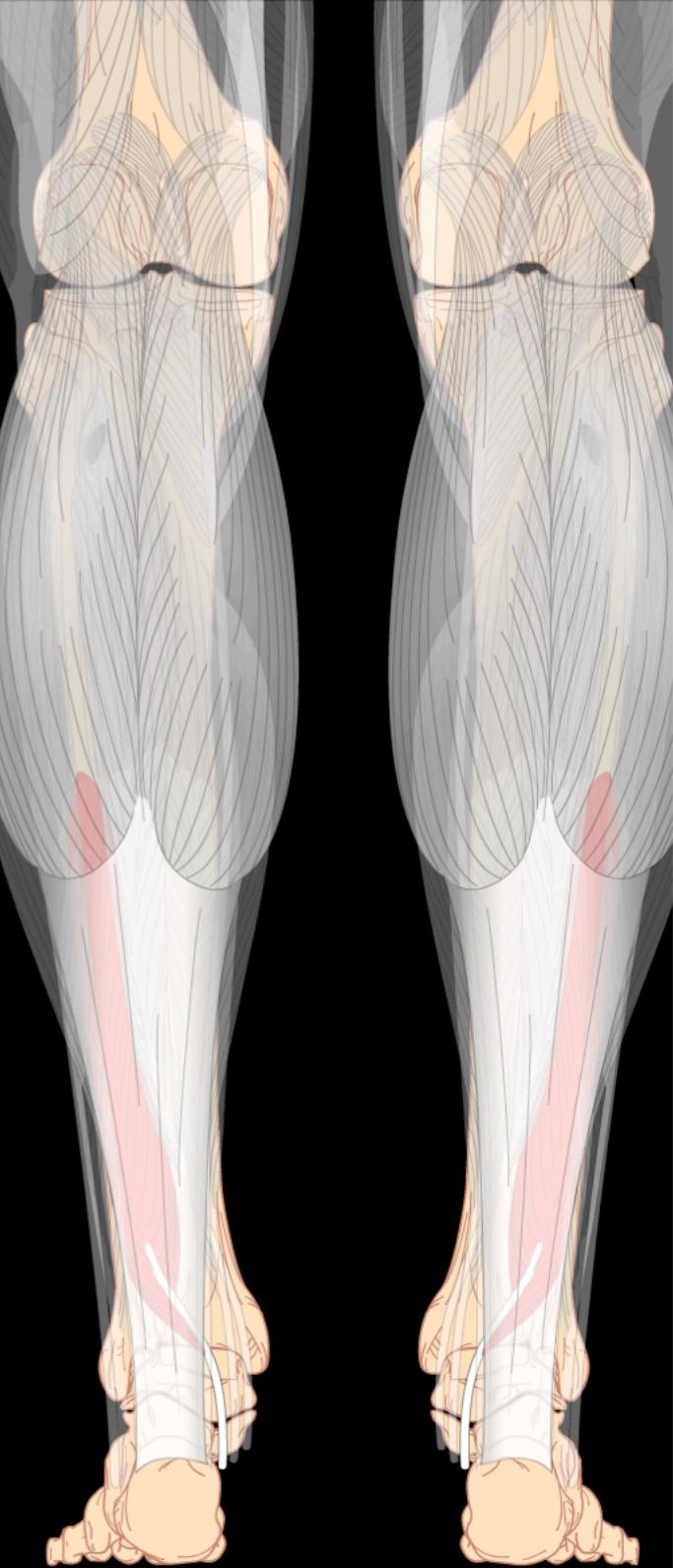

Inferior Limb

Posterior Crural Compartment

Flexor hallucis longus

Topography



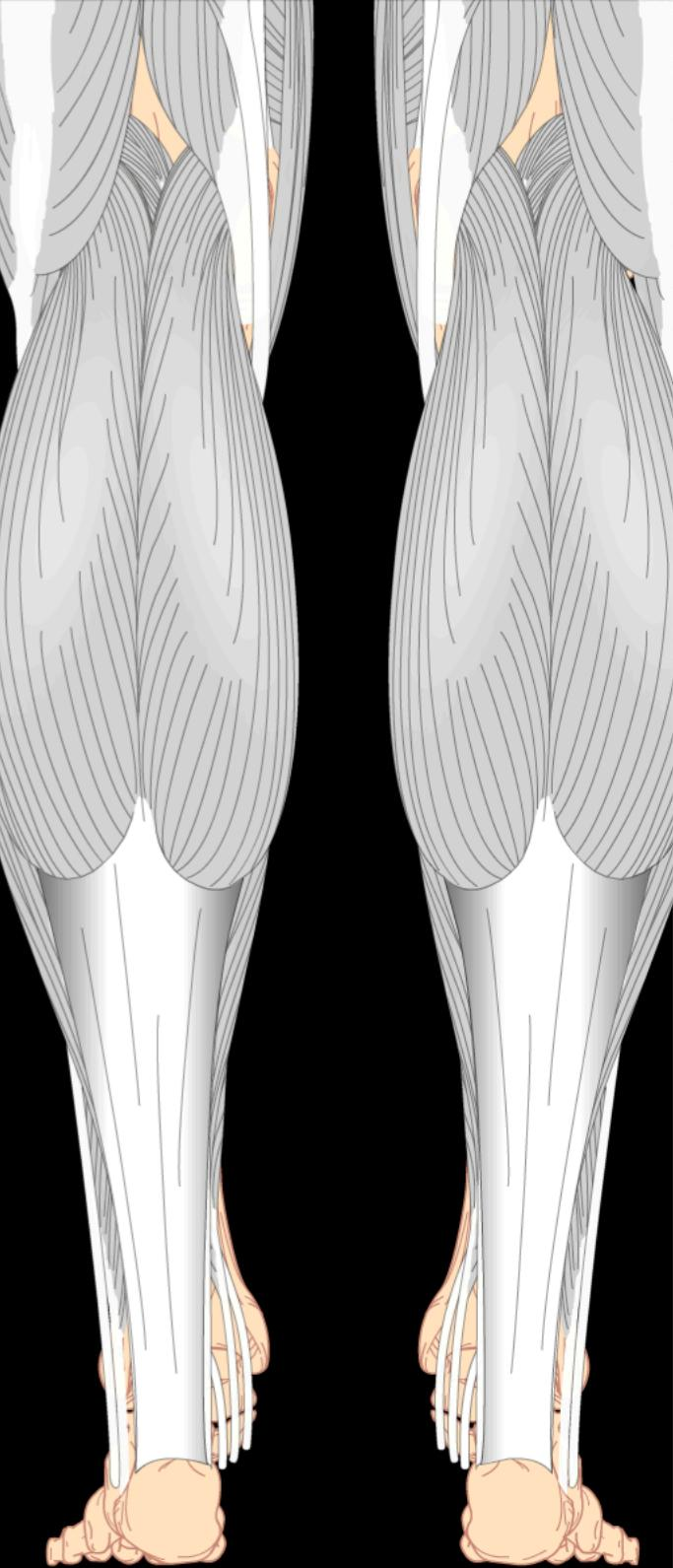

Inferior Limb

Posterior Crural Compartment

Popliteus



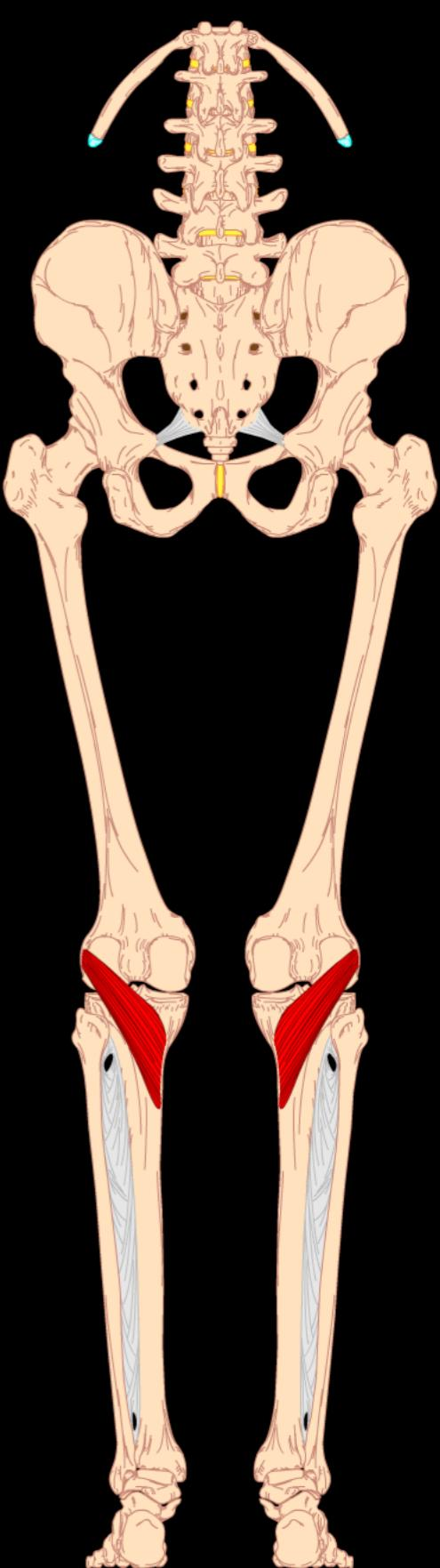

Inferior Limb

Posterior Crural Compartment

Popliteus

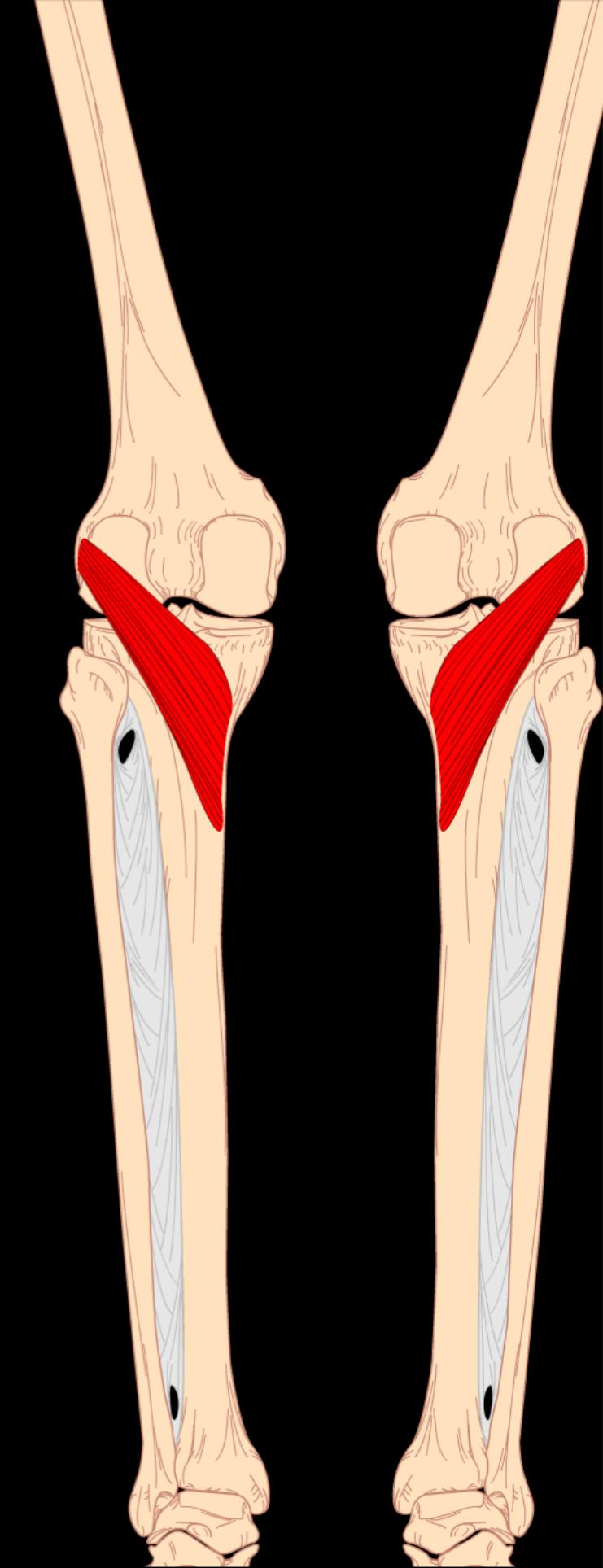

Inferior Limb

Posterior Crural Compartment

Popliteus

Topography

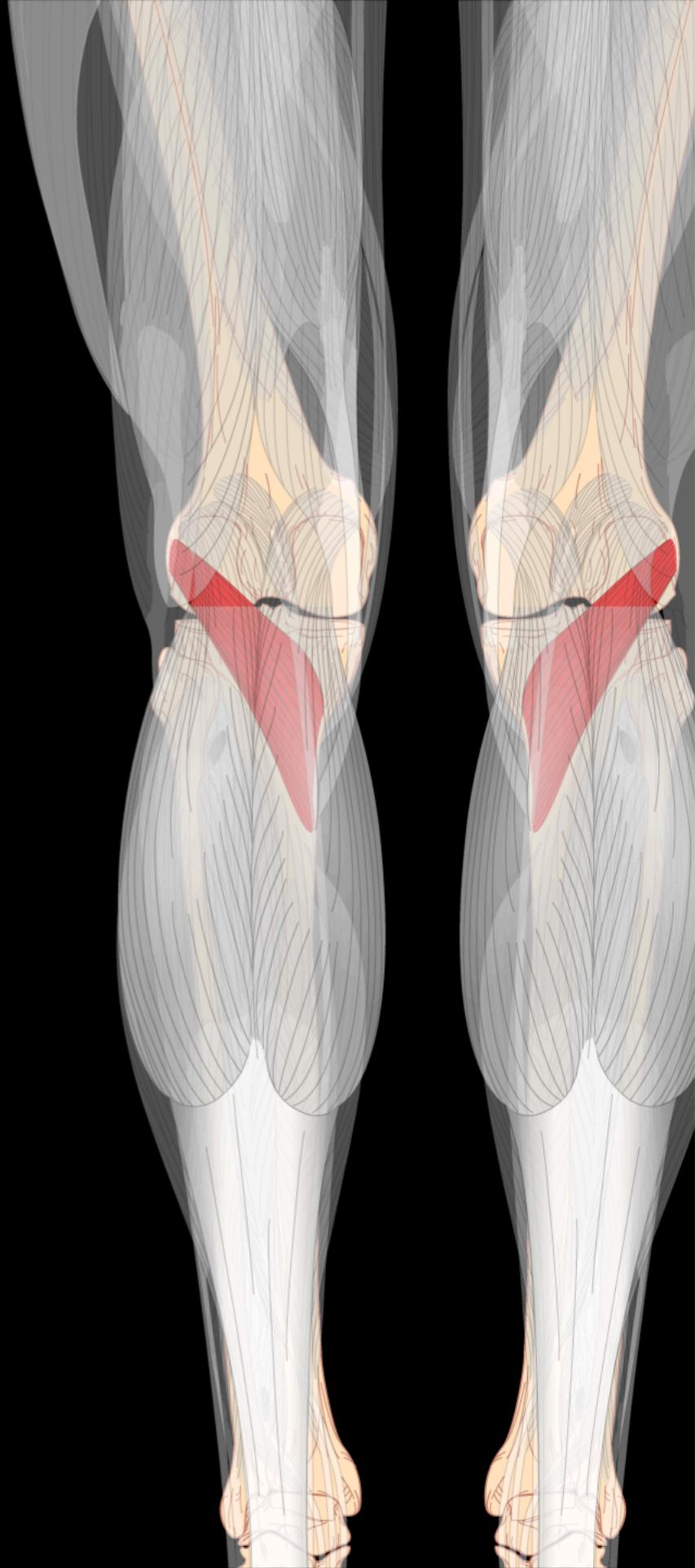

Inferior Limb

Posterior Crural Compartment

Popliteus

Topography



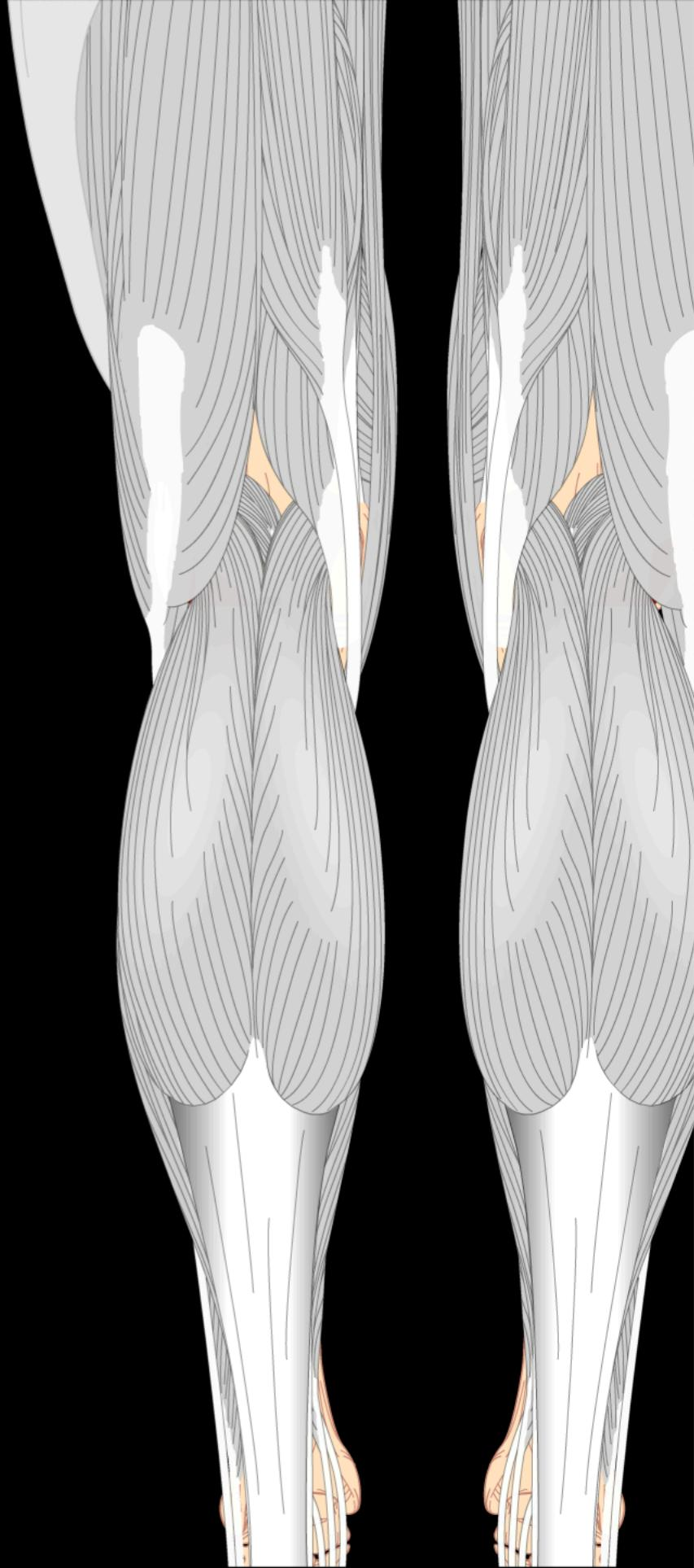

Inferior Limb

Posterior Crural Compartment

Soleus



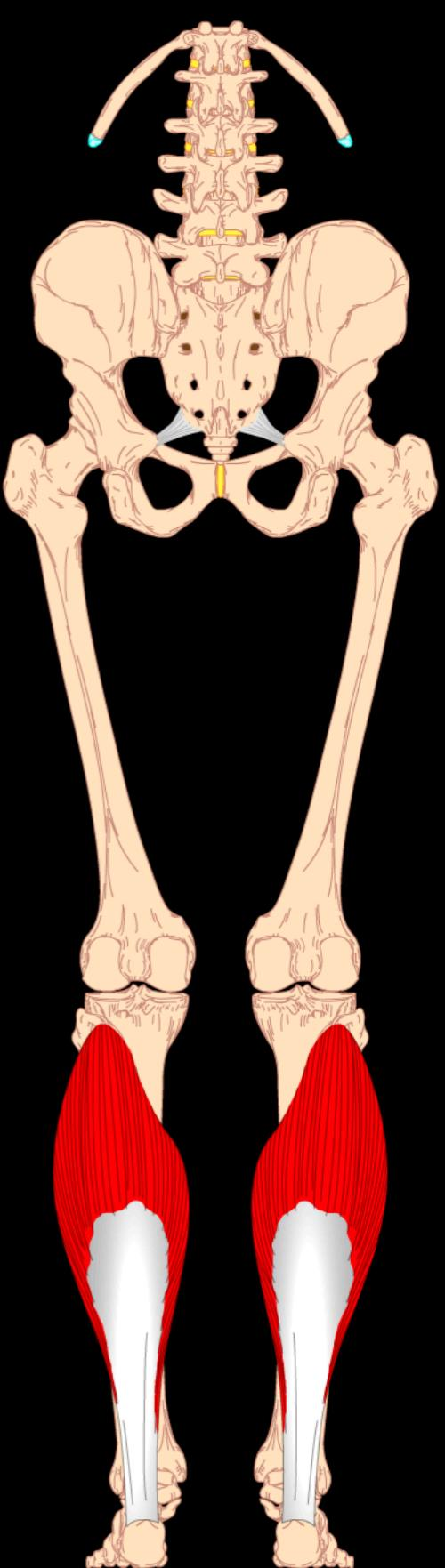

Inferior Limb

Posterior Crural Compartment

Soleus

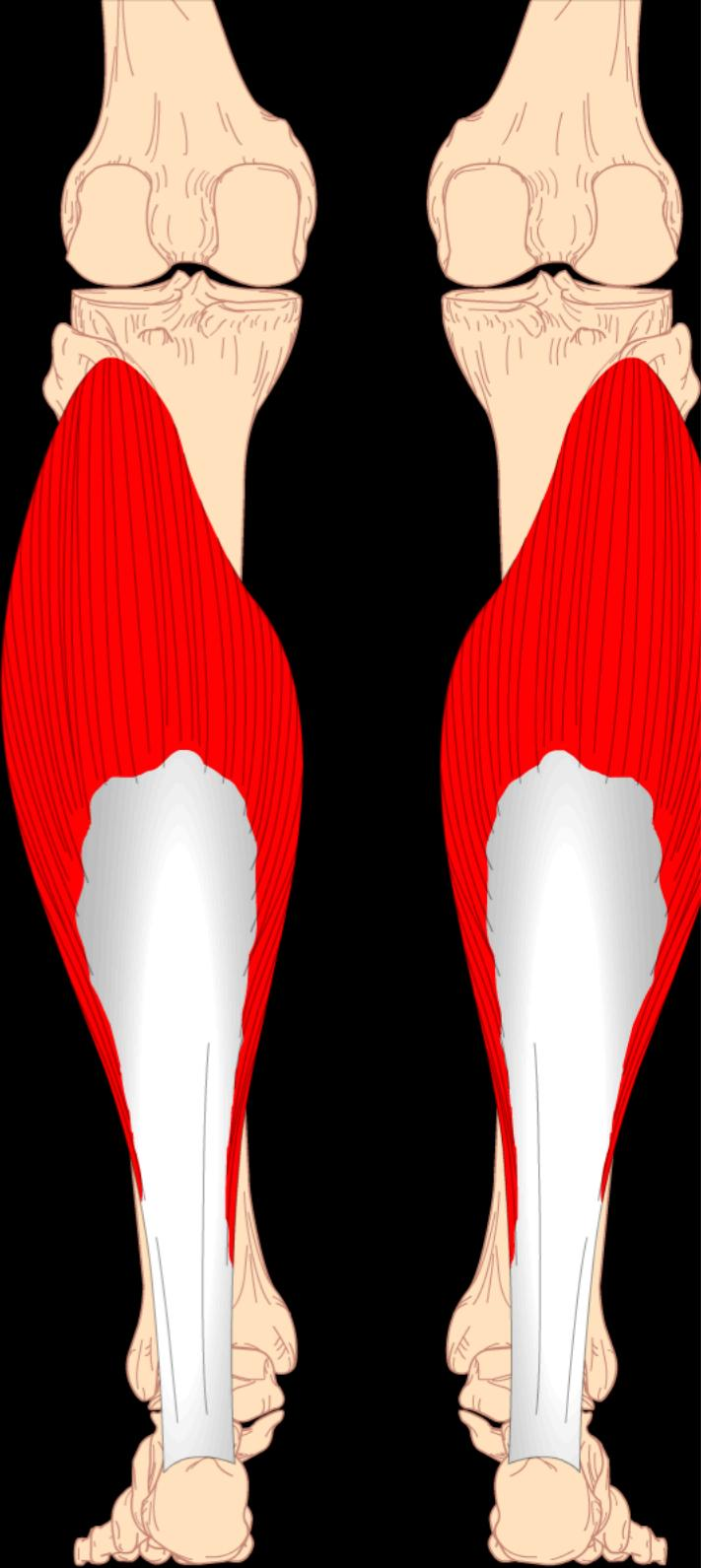

Inferior Limb

Posterior Crural Compartment

Soleus

Topography

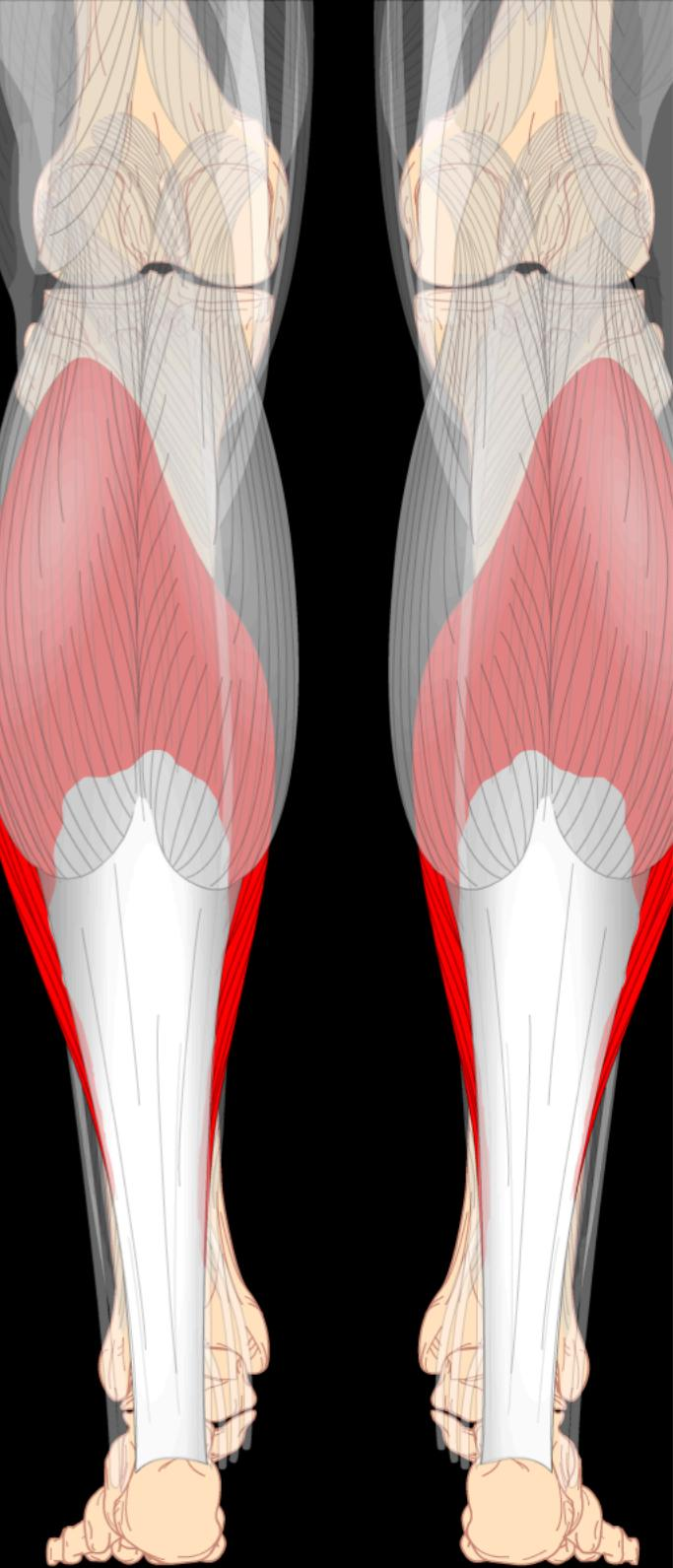

Inferior Limb

Posterior Crural Compartment

Soleus

Topography



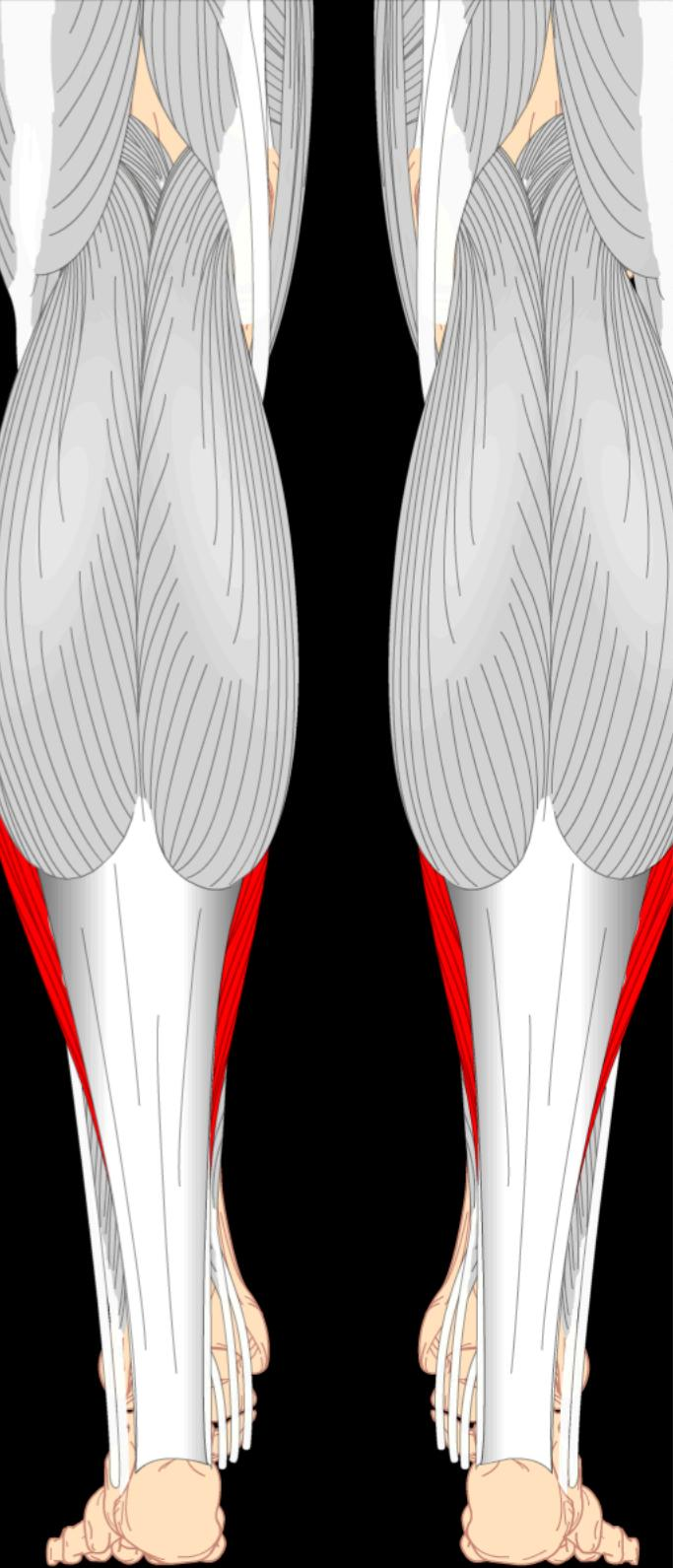

Inferior Limb

Posterior Crural Compartment

Gastrocnemius



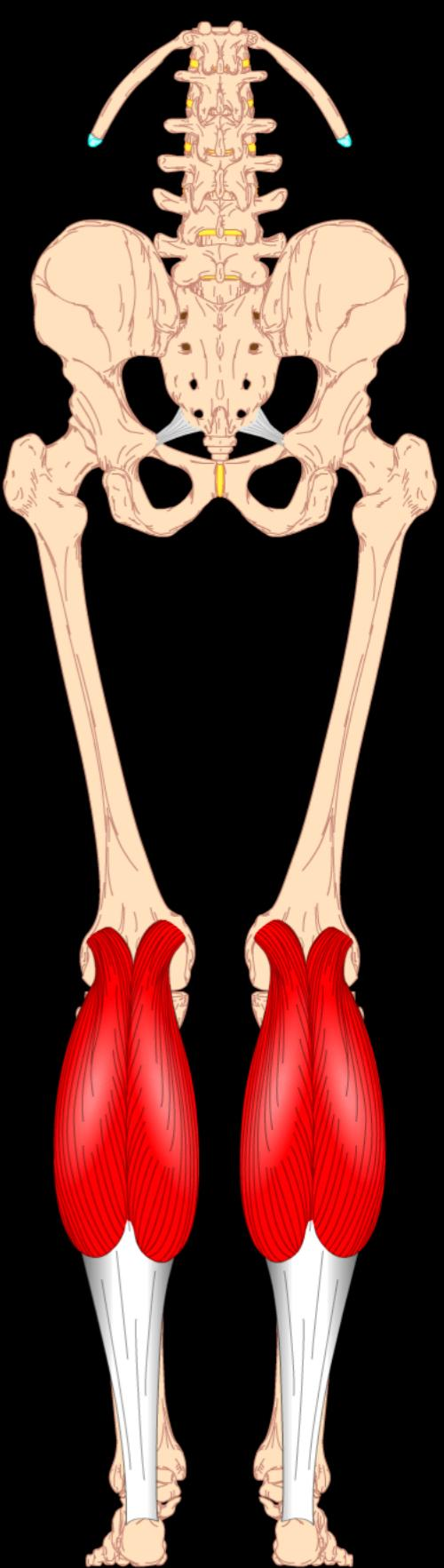

Inferior Limb

Posterior Crural Compartment

Gastrocnemius

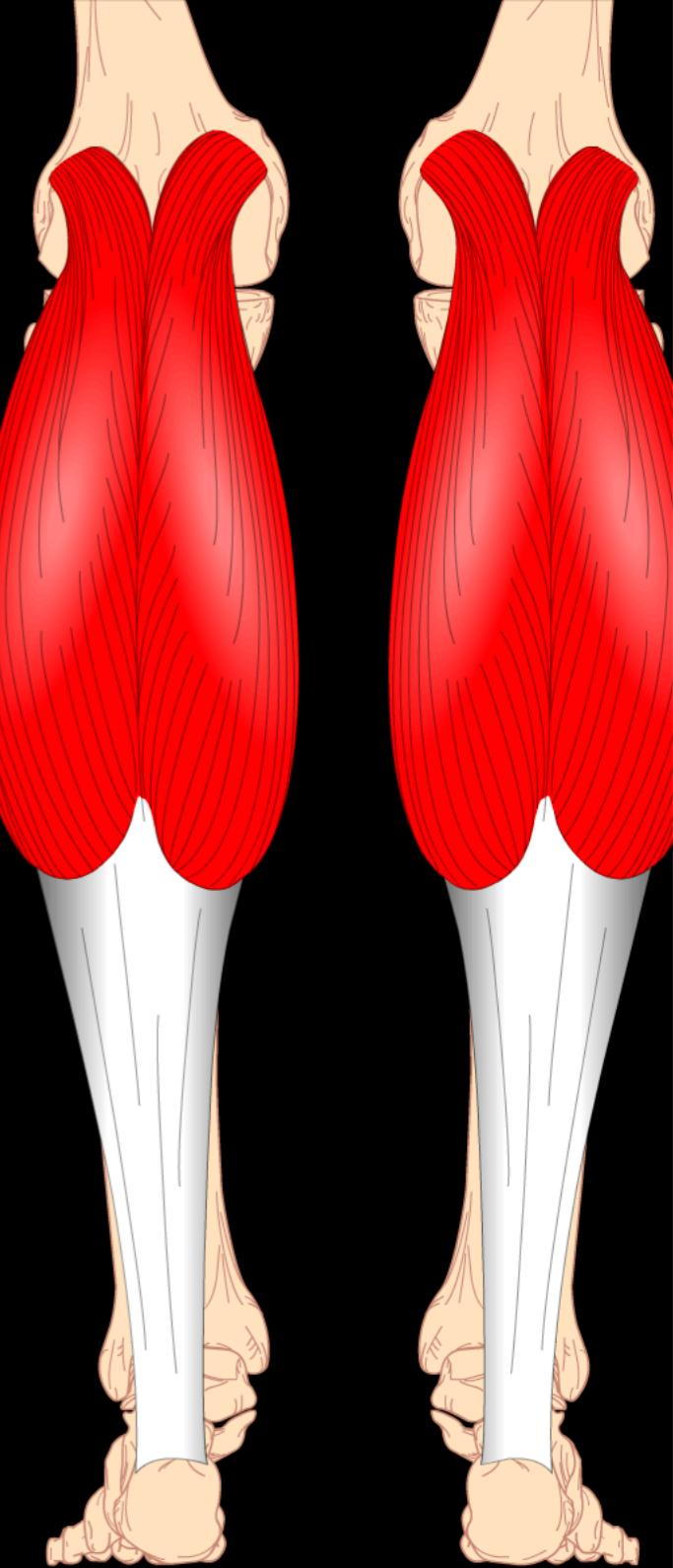

Inferior Limb

Posterior Crural Compartment

Gastrocnemius

Topography

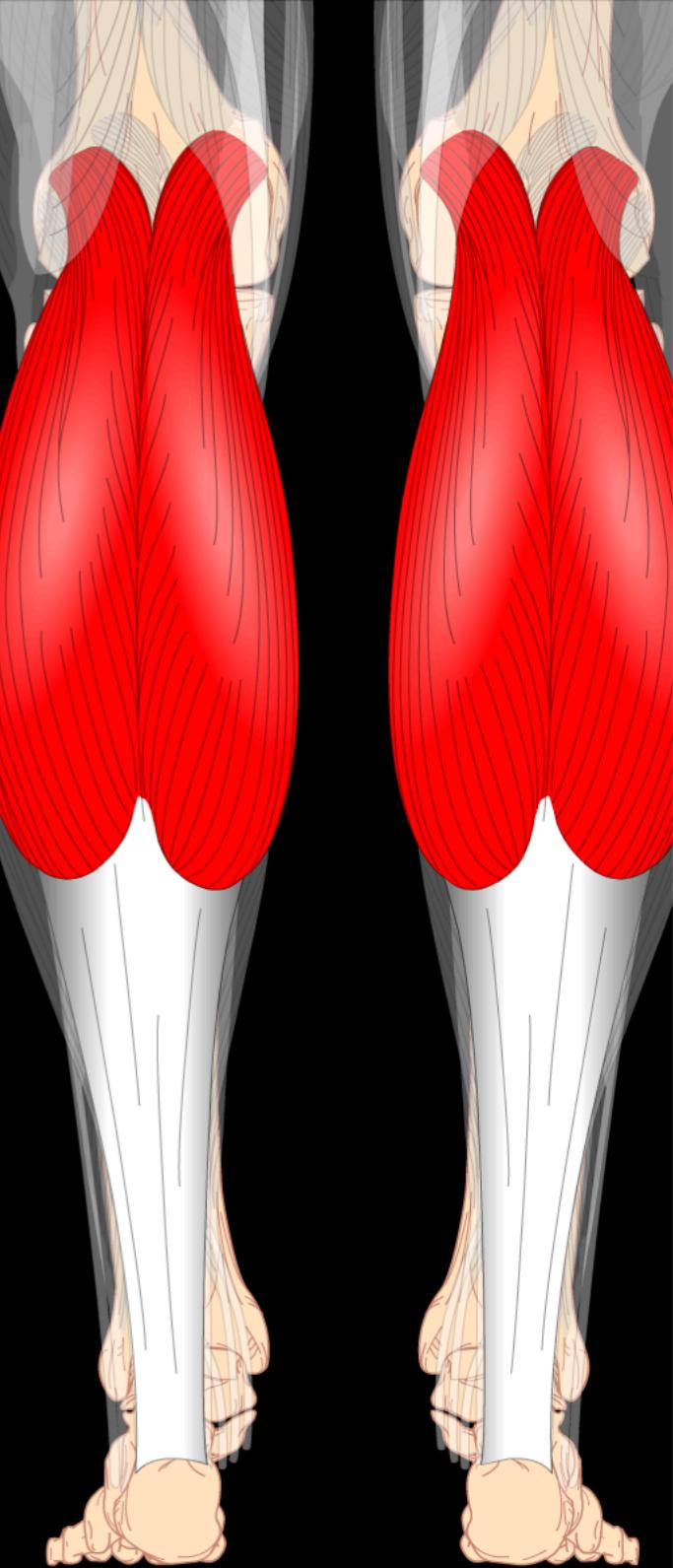

Inferior Limb

Posterior Crural Compartment

Gastrocnemius

Topography



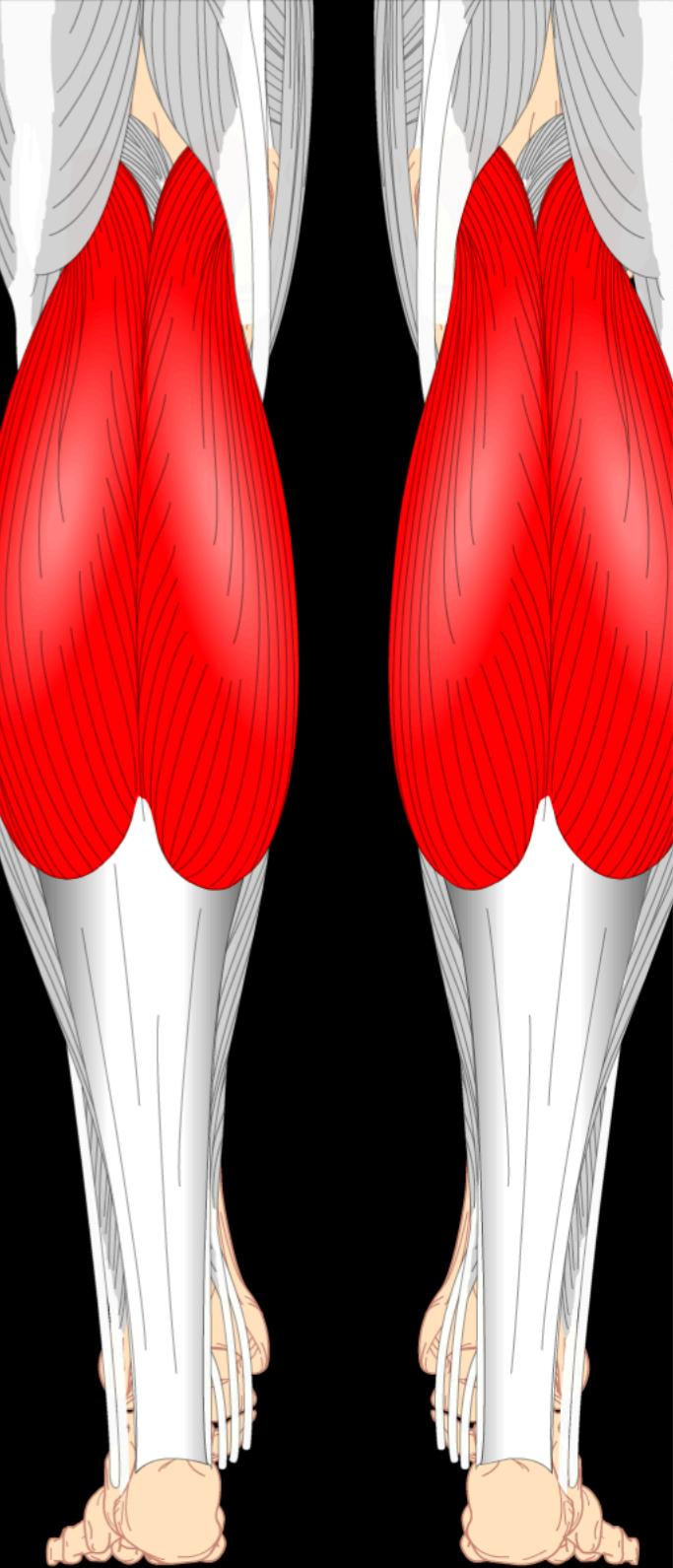

Inferior Limb

Posterior Crural Compartment

Plantaris



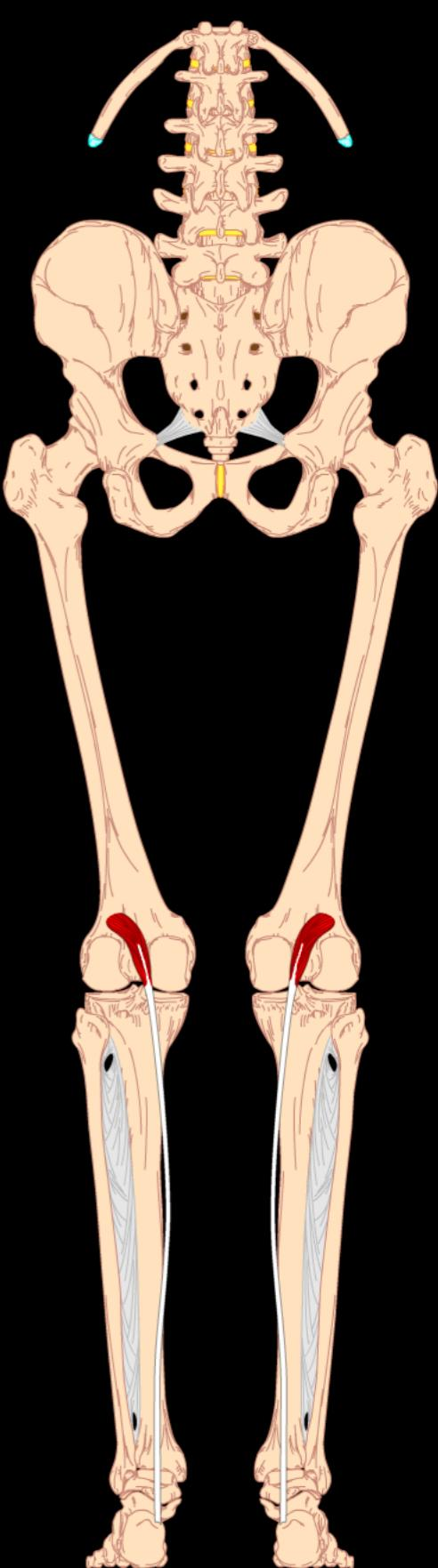

Inferior Limb

Posterior Crural Compartment

Plantaris

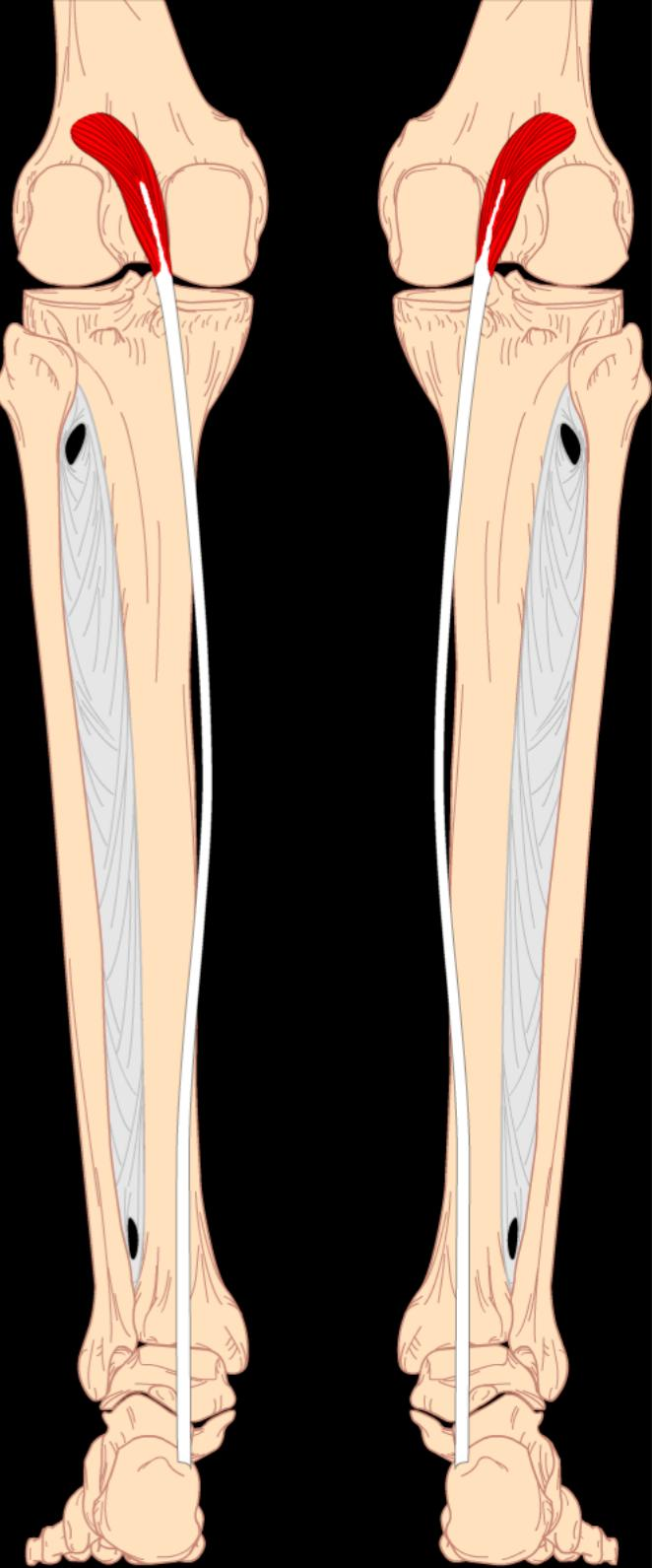

Inferior Limb

Posterior Crural Compartment

Plantaris

Topography

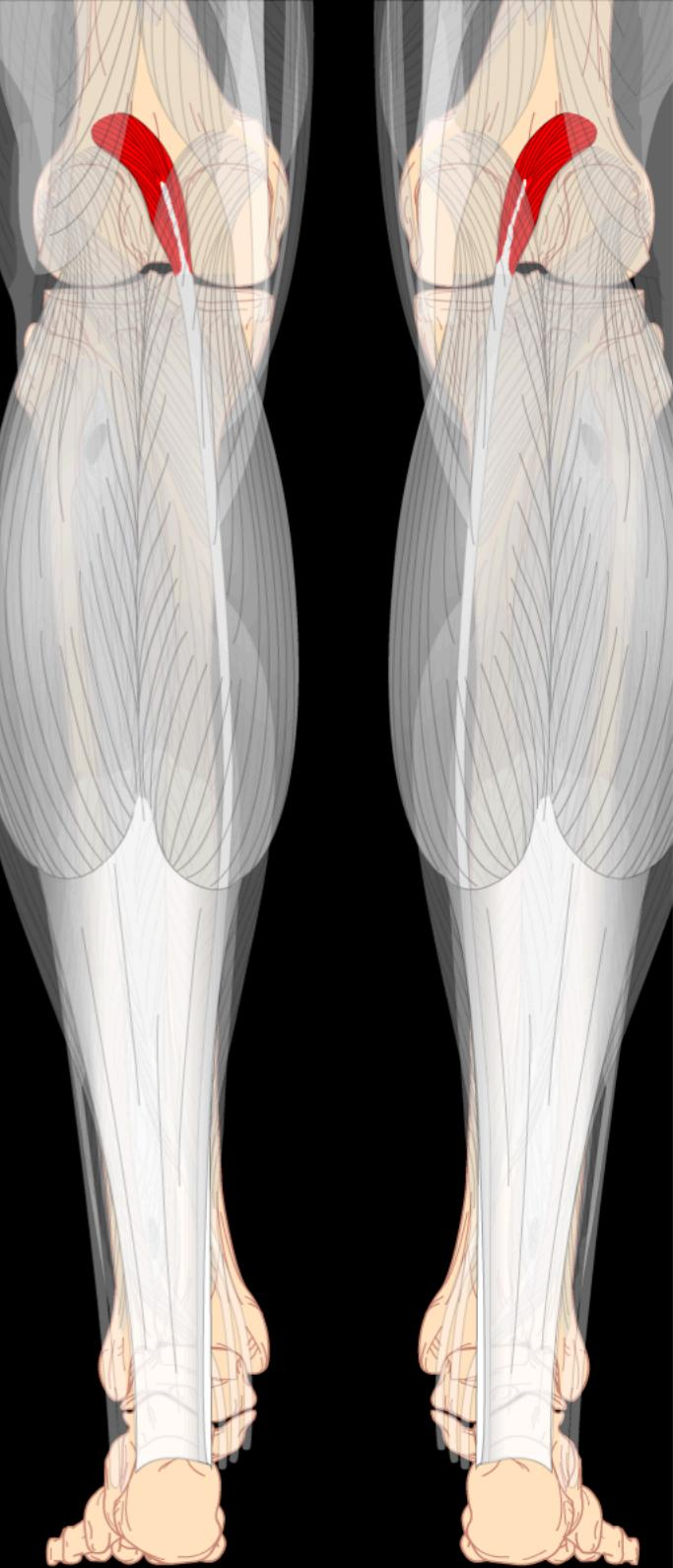

Inferior Limb

Posterior Crural Compartment

Plantaris

Topography



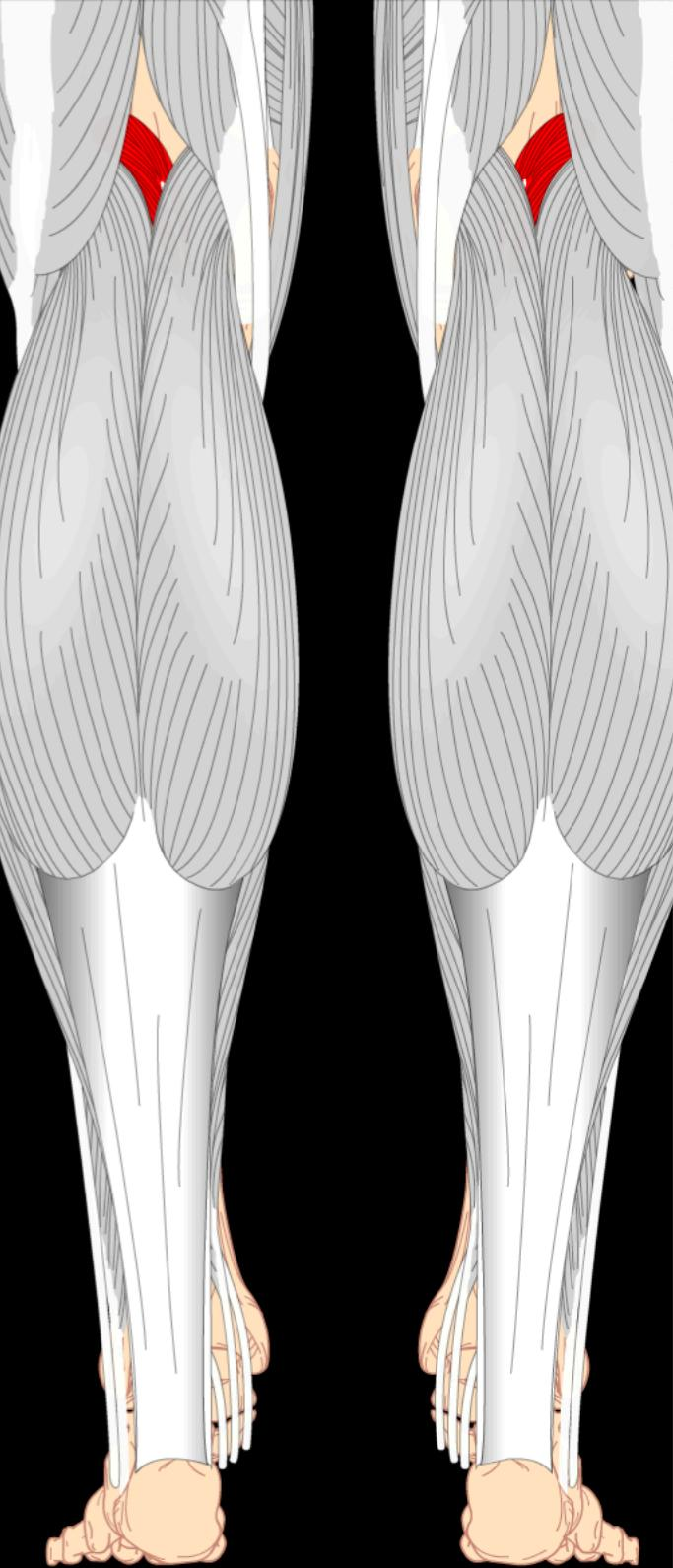

Inferior Limb

Posterior Crural Compartment

Summary



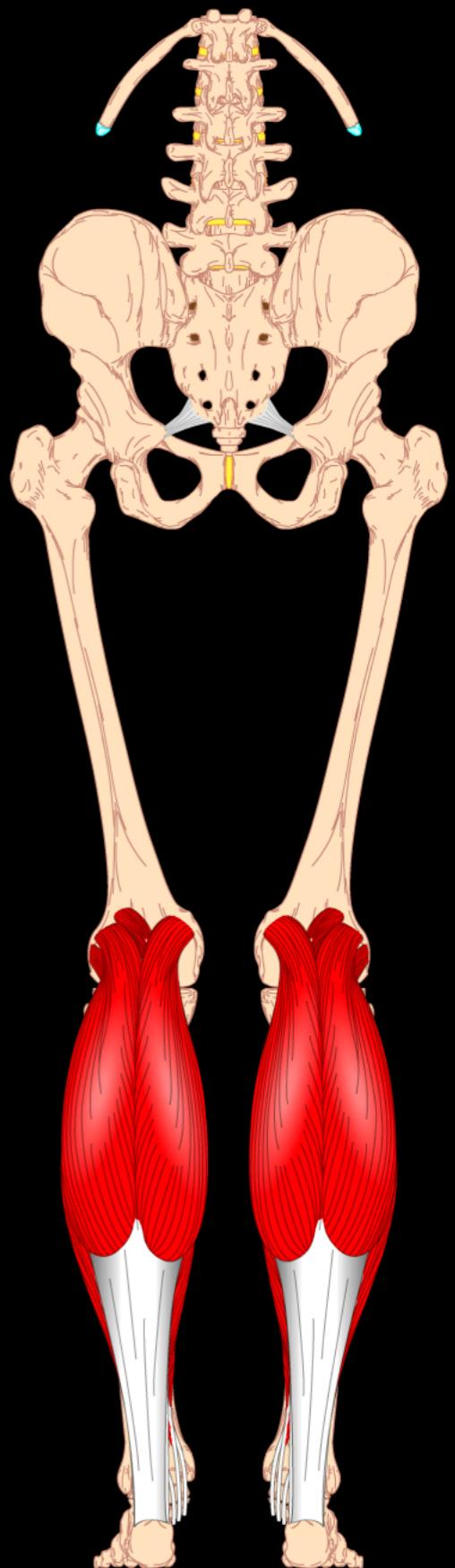

Inferior Limb

Posterior Crural Compartment

Summary

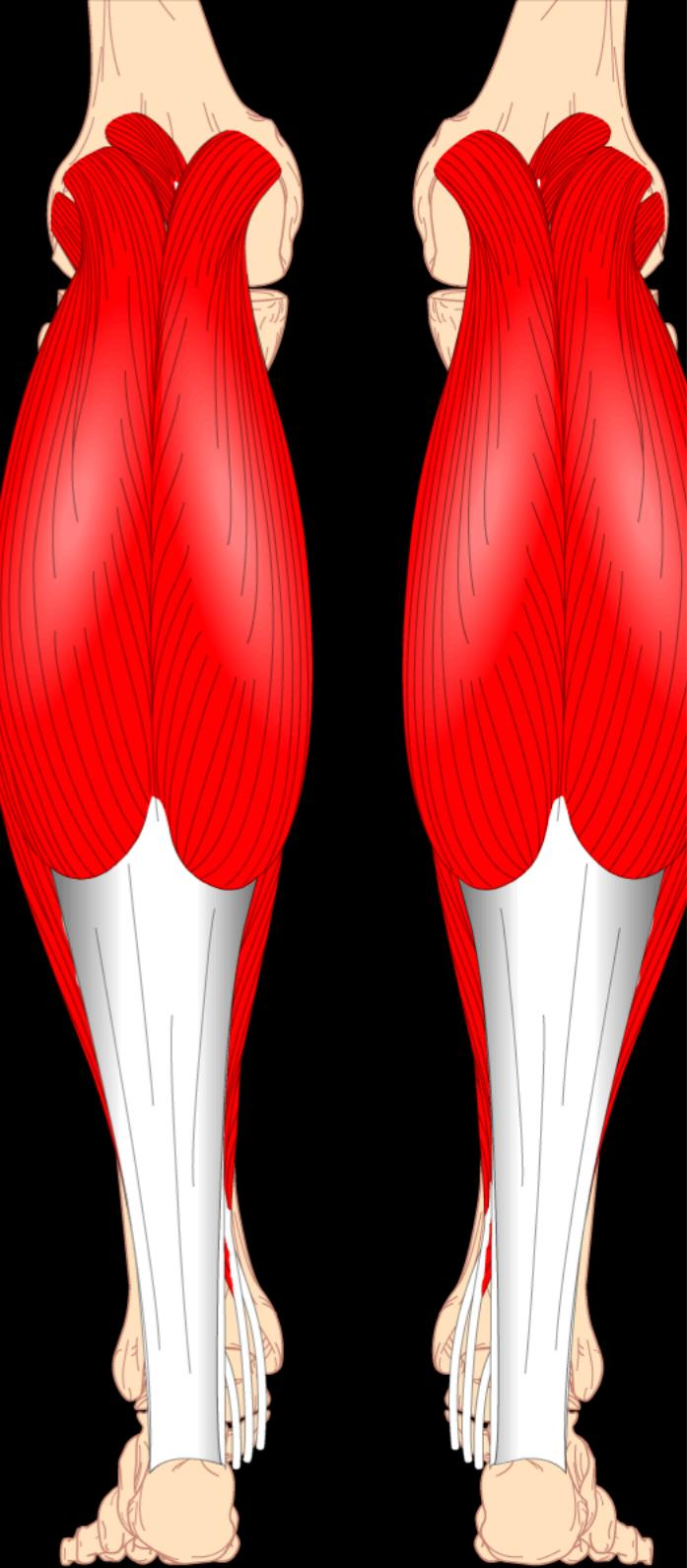

Inferior Limb

Posterior Crural Compartment

Summary

Topography



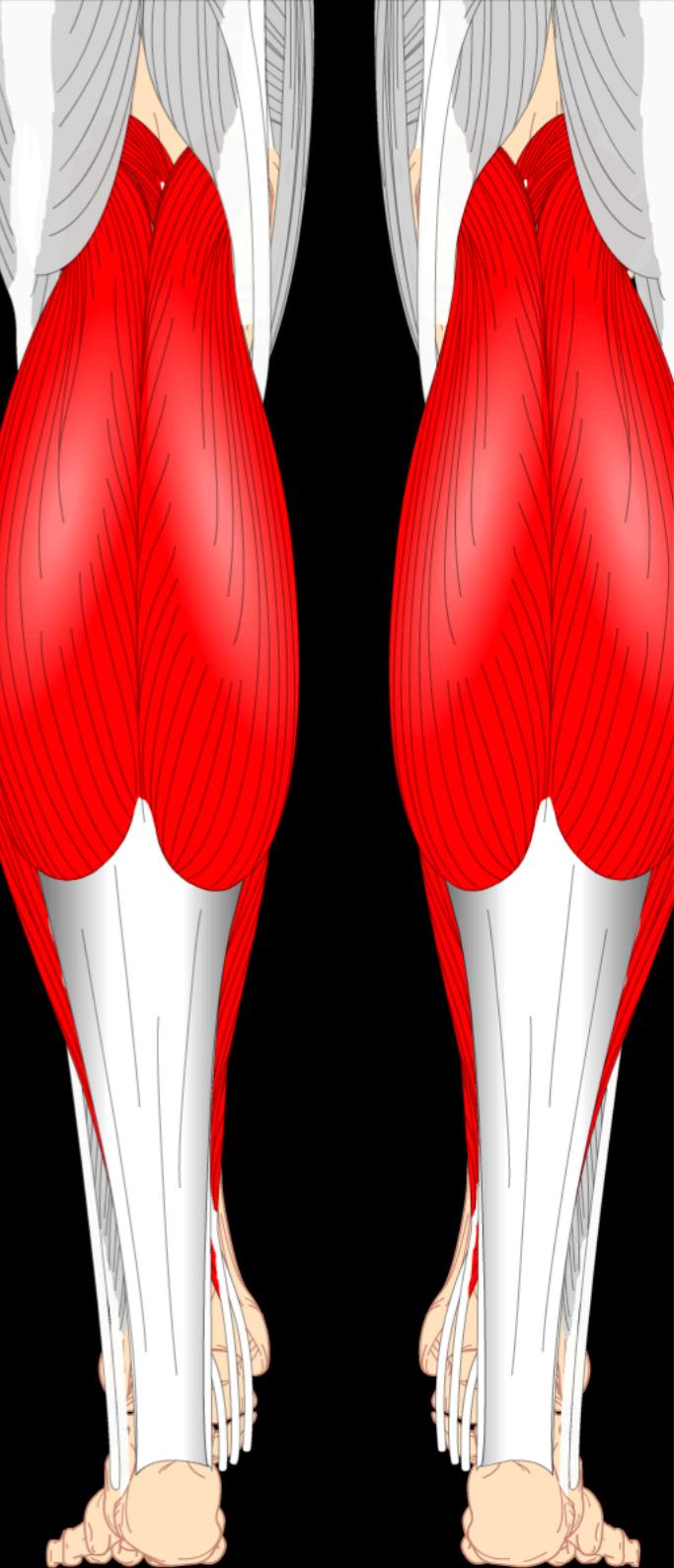

Inferior Limb

Posterior Crural Compartment

Summary

Topography



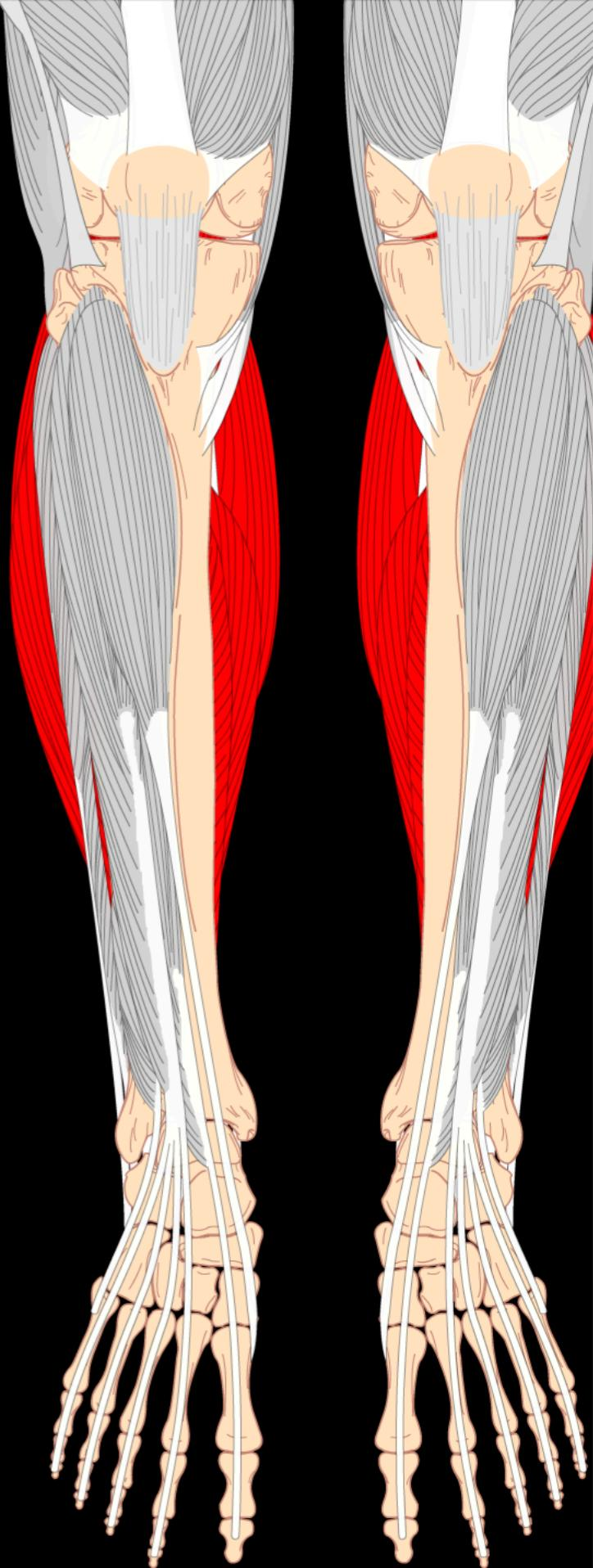

Inferior Limb

Muscle Innervation

Tibial nerve

Posterior thigh compartment muscles

Posterior crural compartment muscles



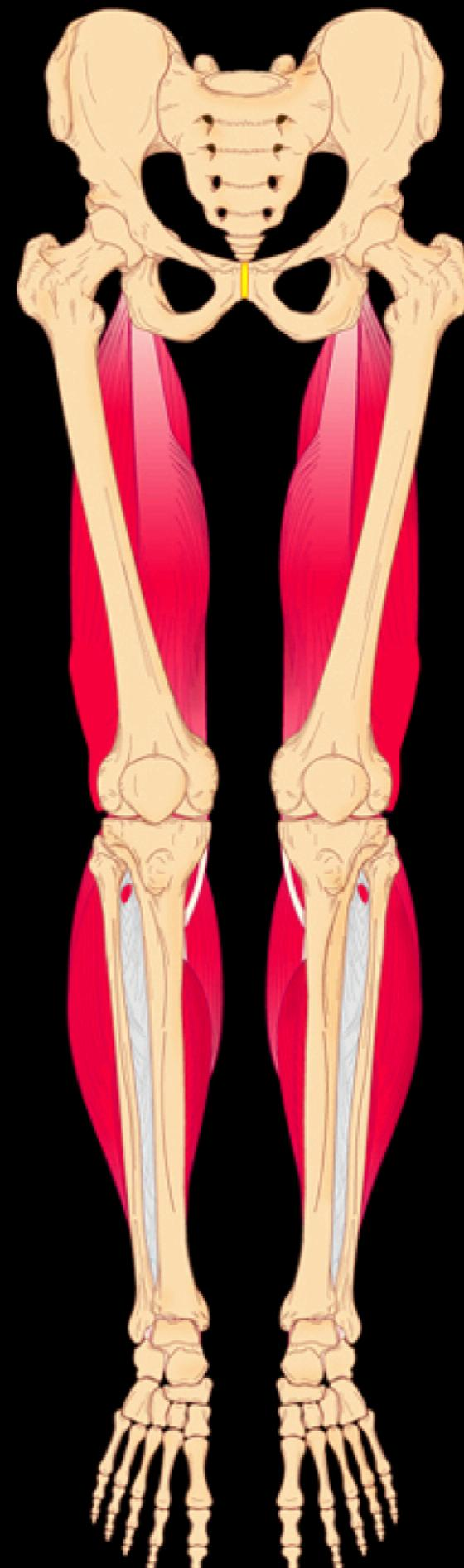

Inferior Limb

Blood Supply of the Crus

Blood Vessels of Leg and Foot

Popliteal vessels



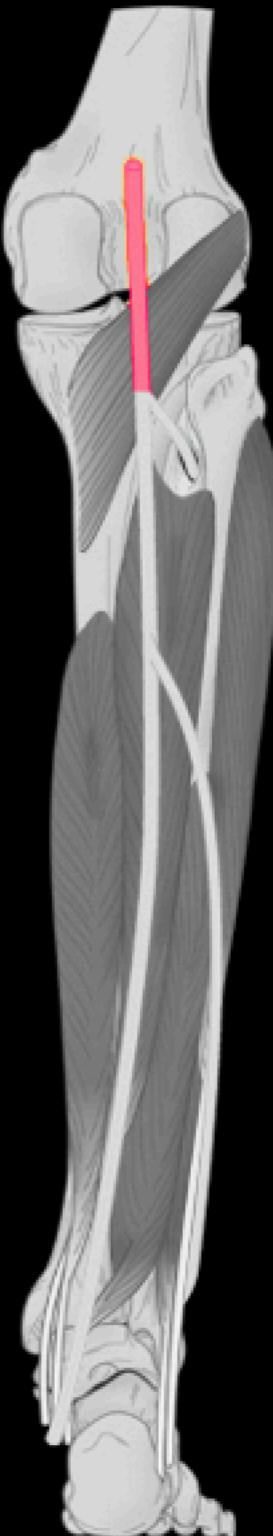

Inferior Limb

Blood Supply of the Crus

Blood Vessels of Leg and Foot

Anterior tibial vessels

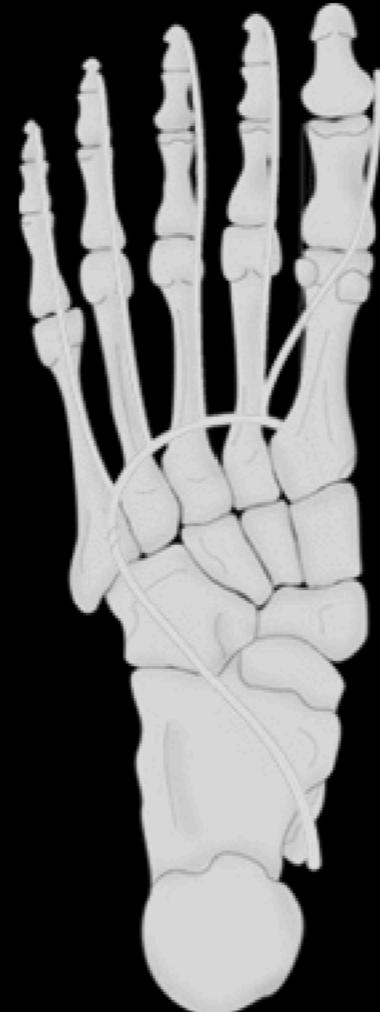

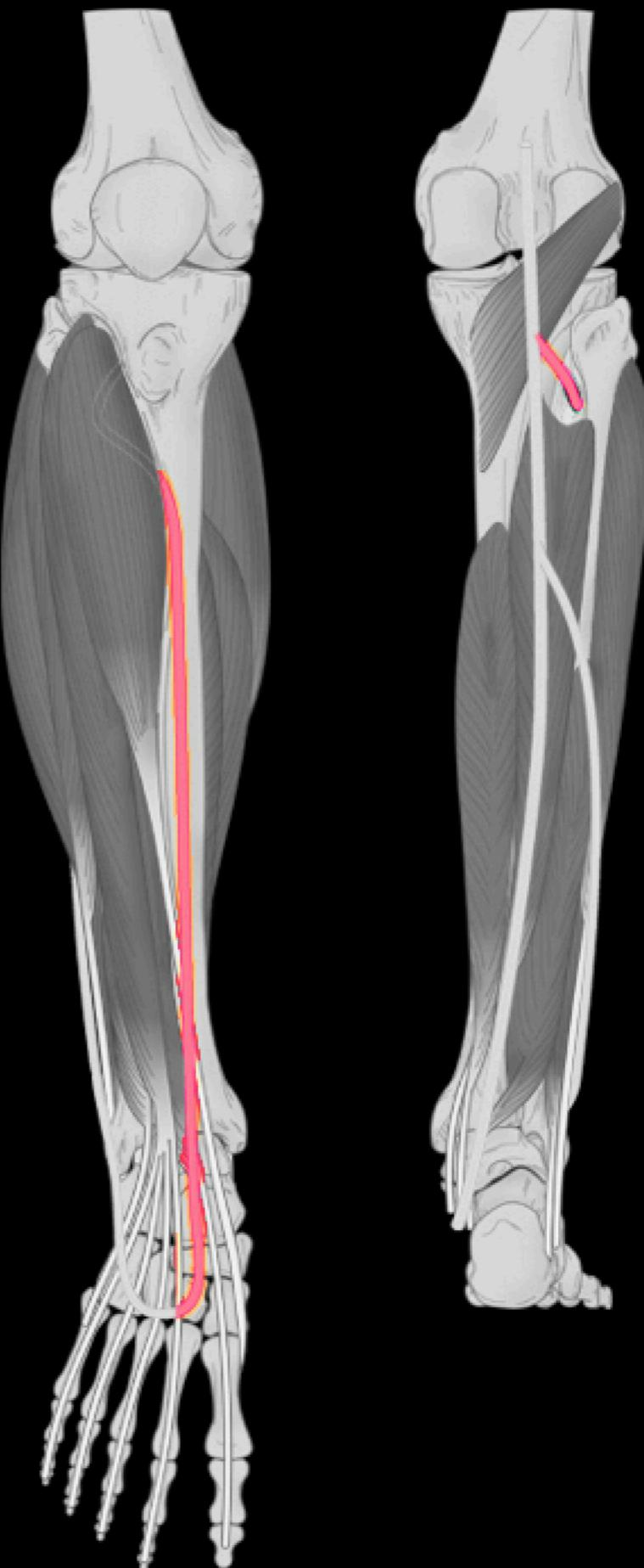

Inferior Limb

Blood Supply of the Crus

Blood Vessels of Leg and Foot

Posterior tibial vessels



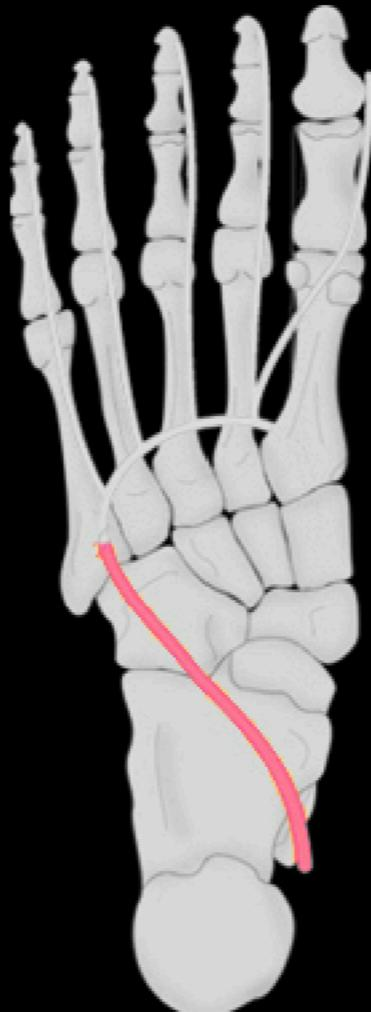

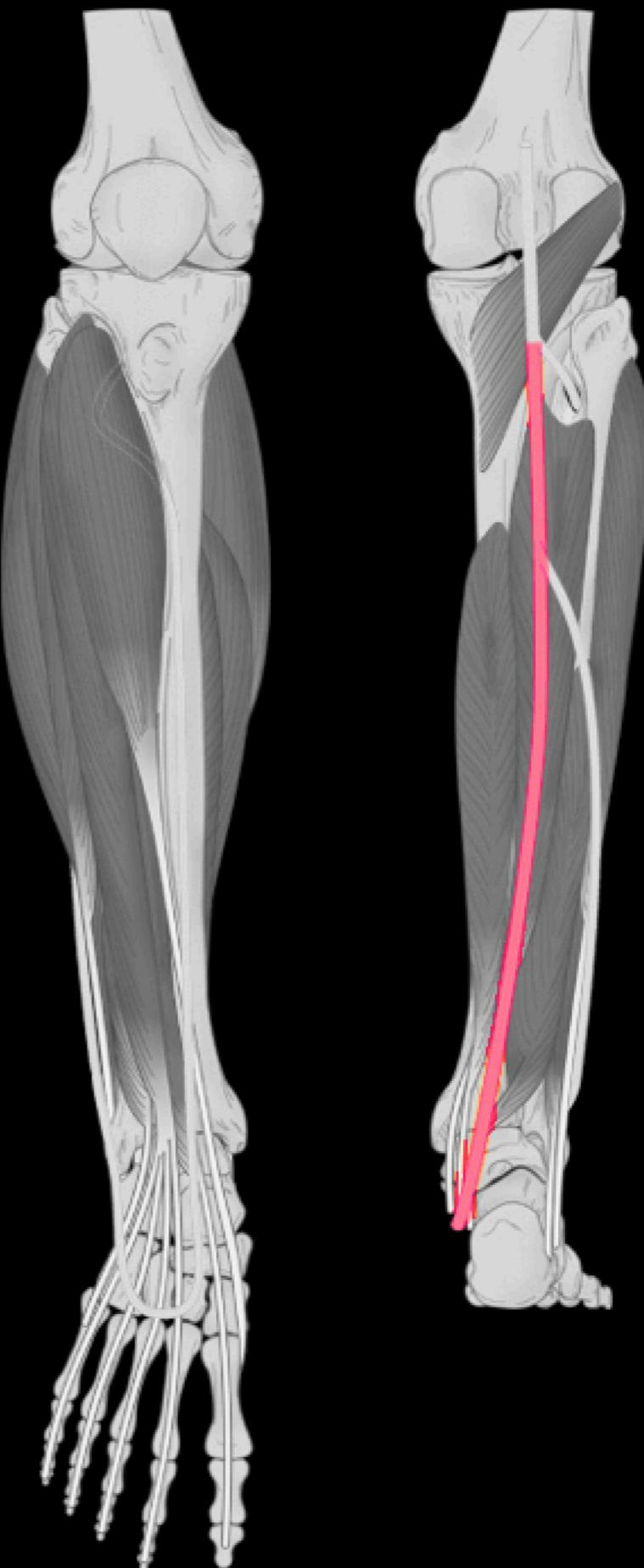

Inferior Limb

Blood Supply of the Crus

Blood Vessels of Leg and Foot

Fibular vessels

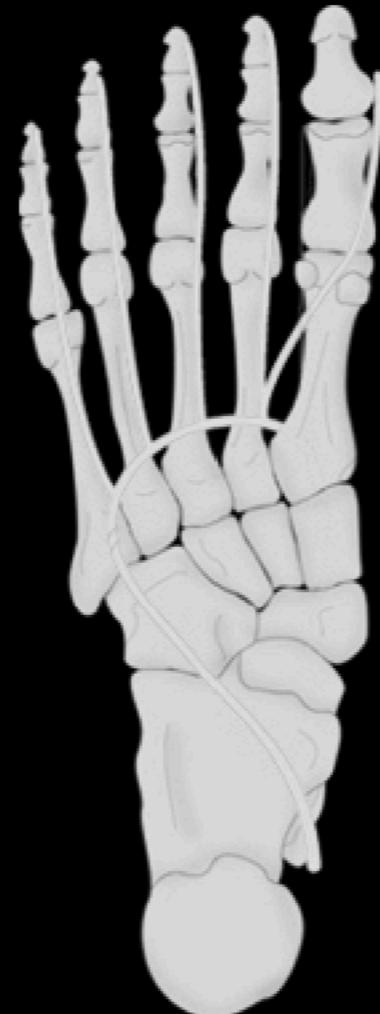

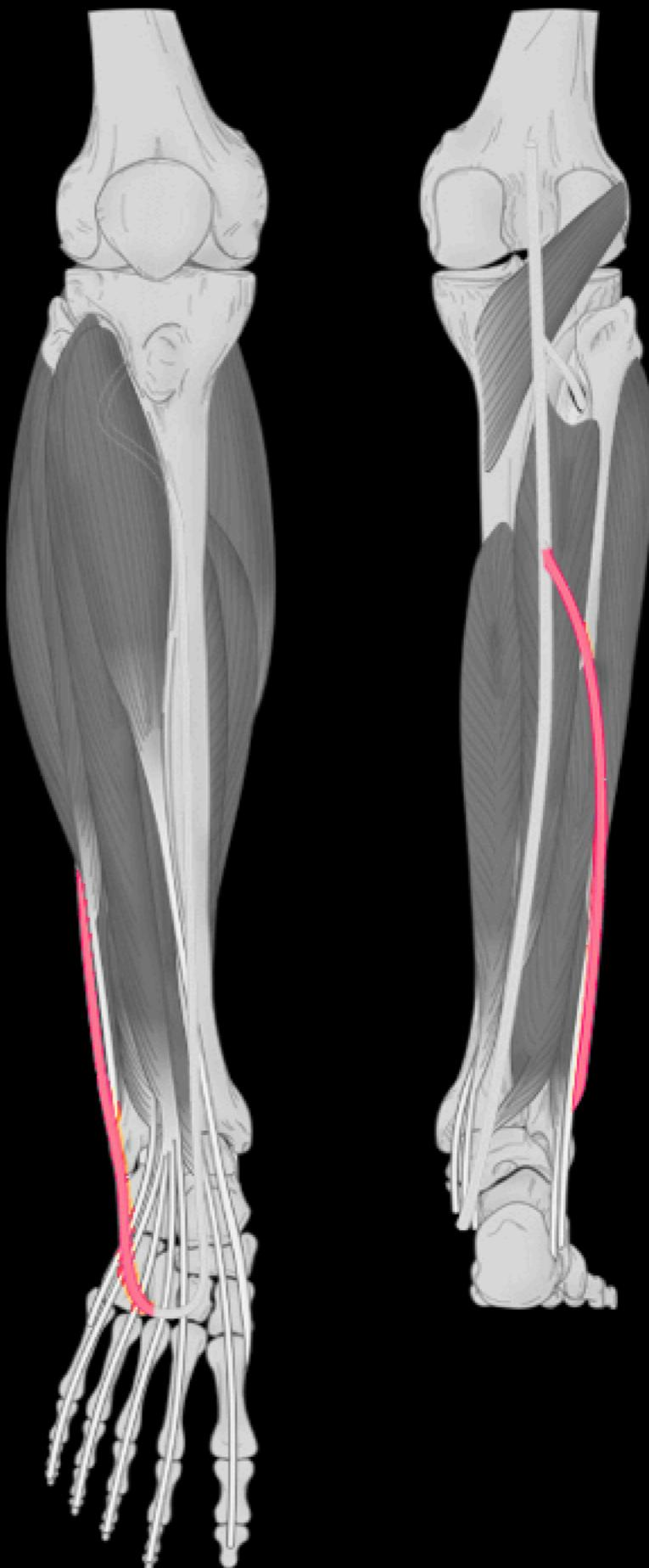

Inferior Limb

Blood Supply of the Crus

Blood Vessels of Leg and Foot

Plantar vascular arch



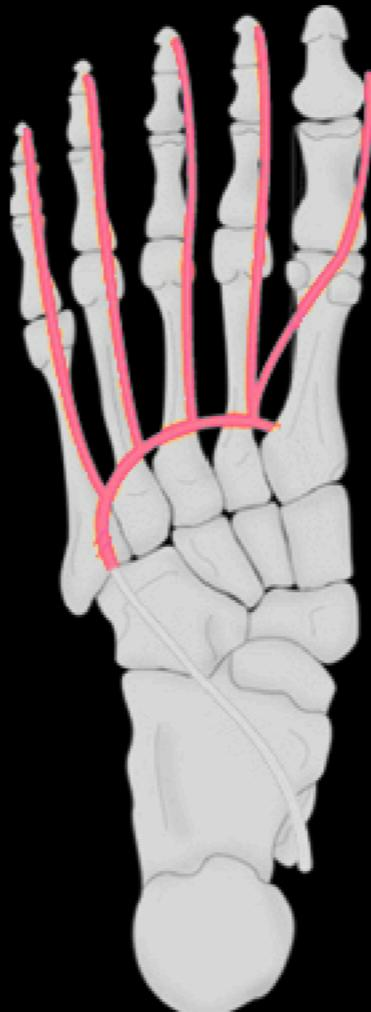

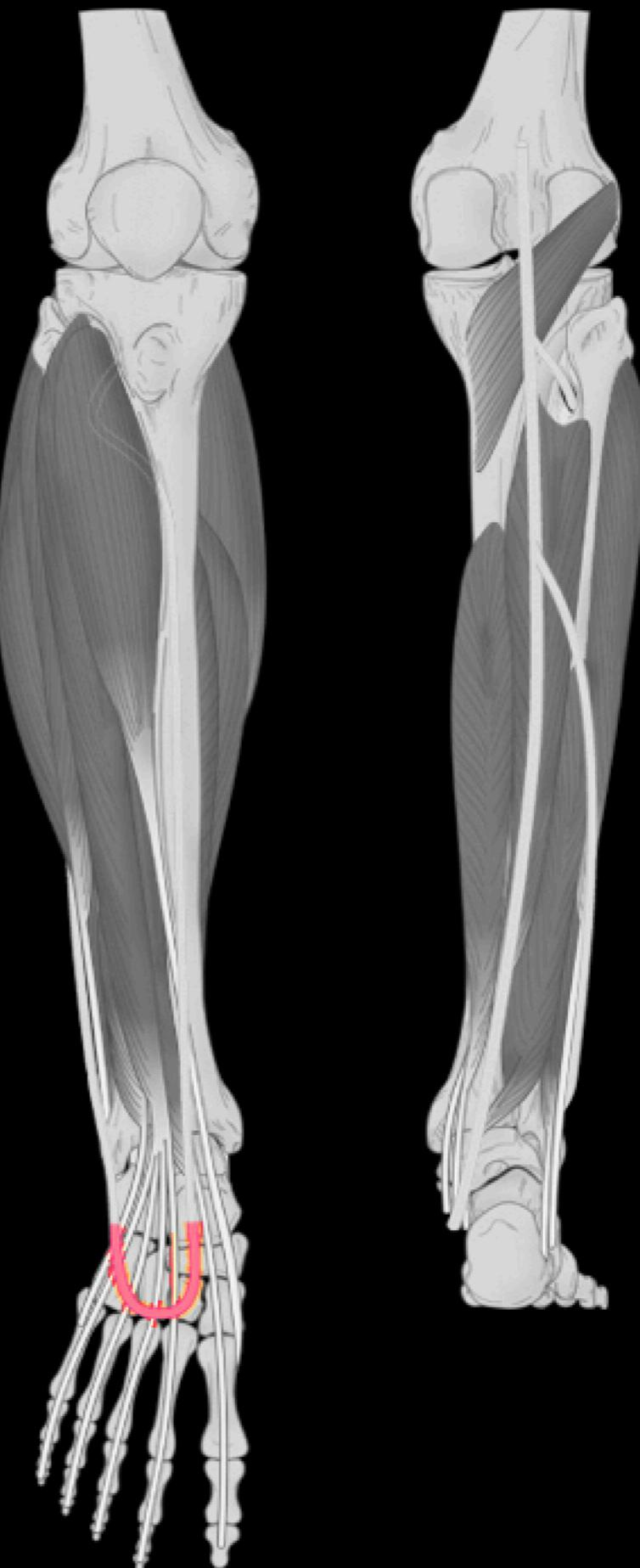

Inferior Limb

Leg Cross Sectional Anatomy



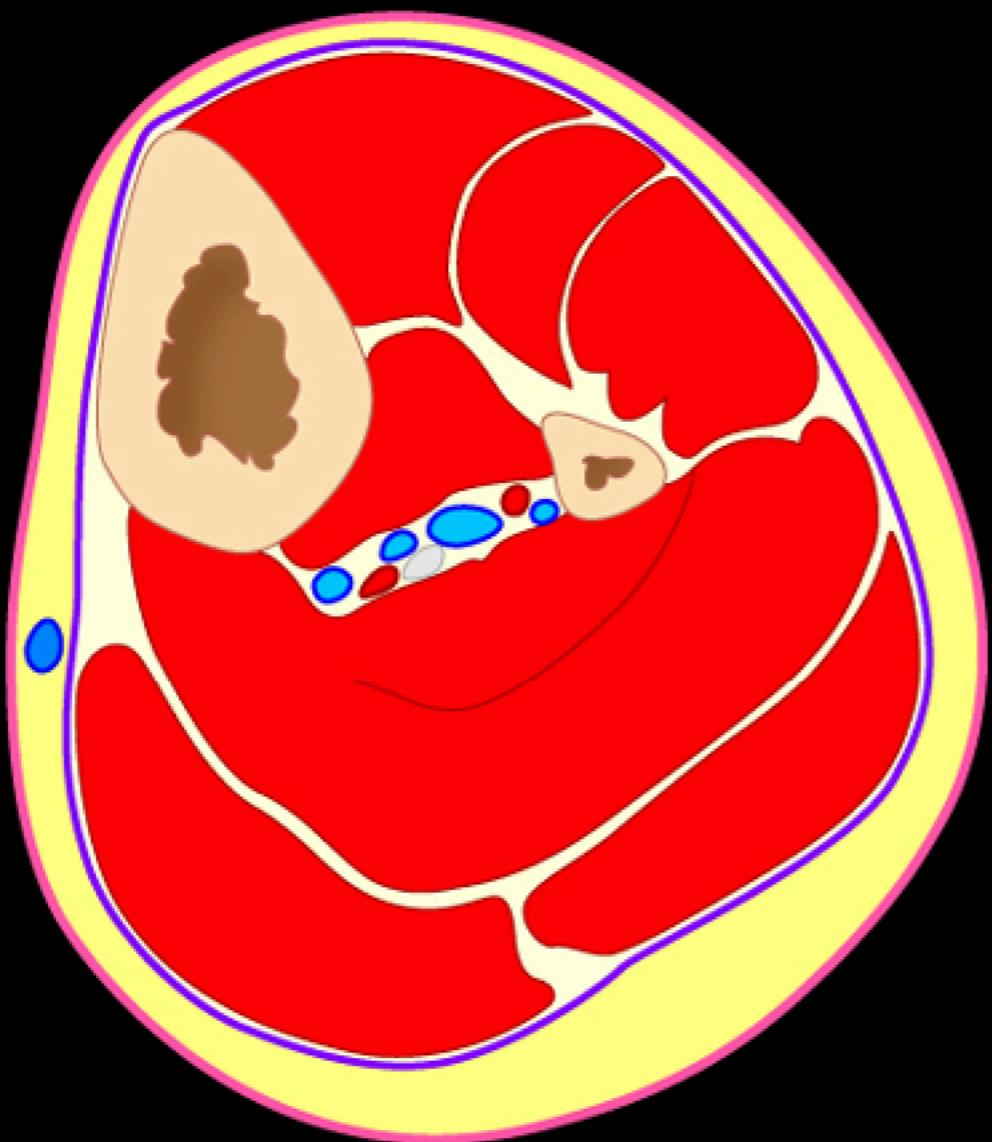

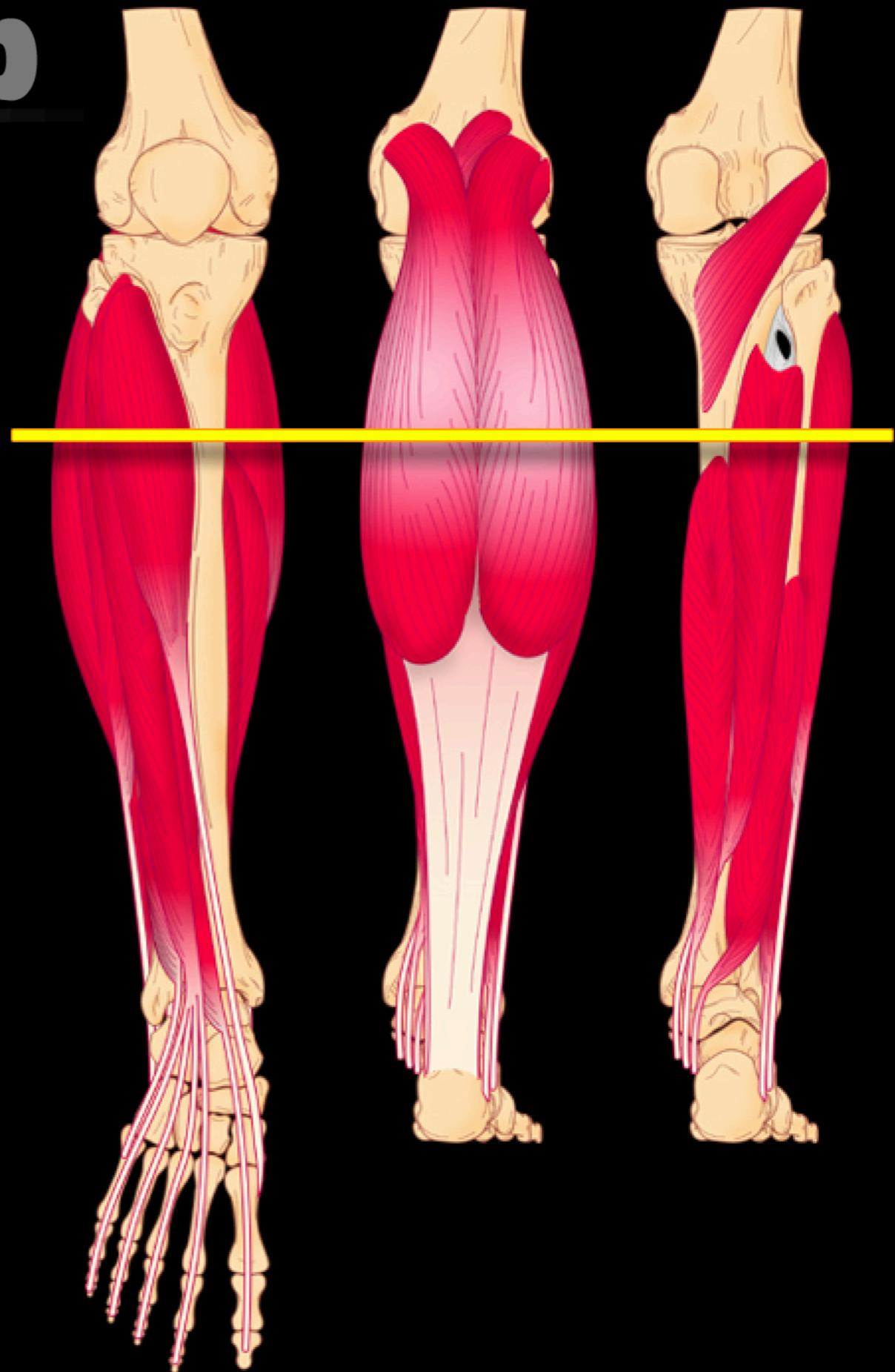

Inferior Limb

Dorsal Foot Muscles

Extensor digitorum brevis

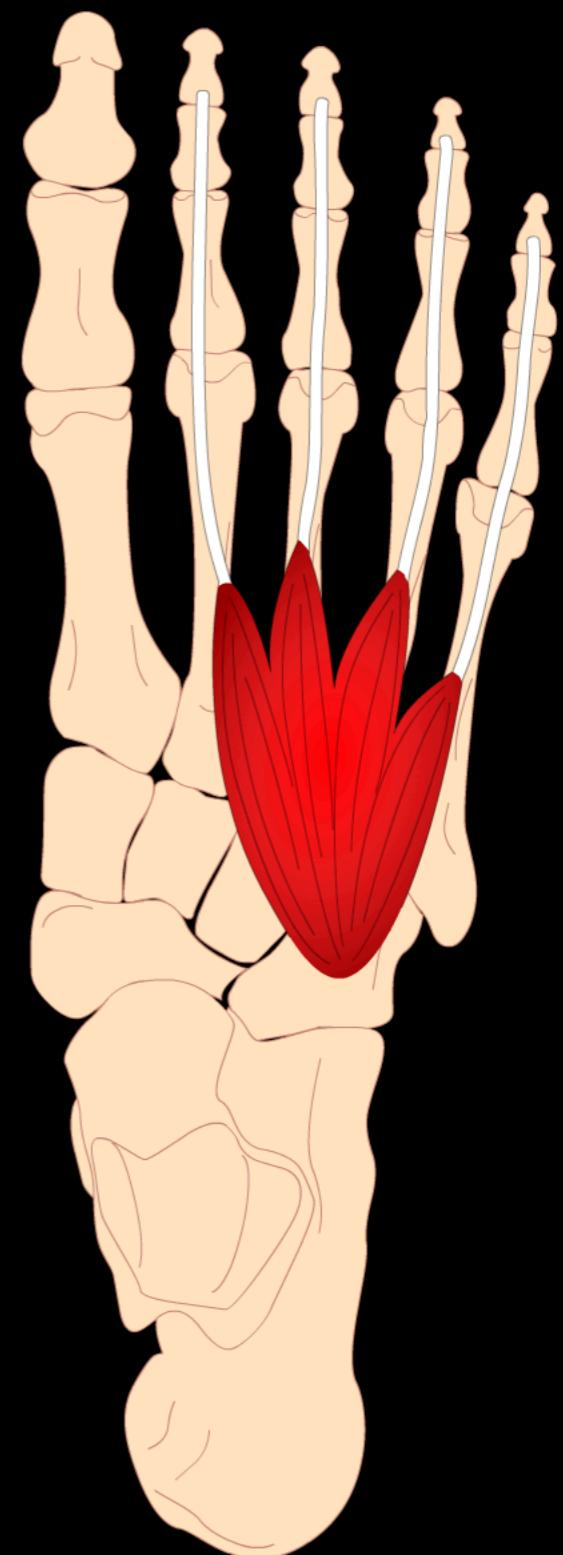

Inferior Limb

Dorsal Foot Muscles

Extensor digitorum brevis

Topography



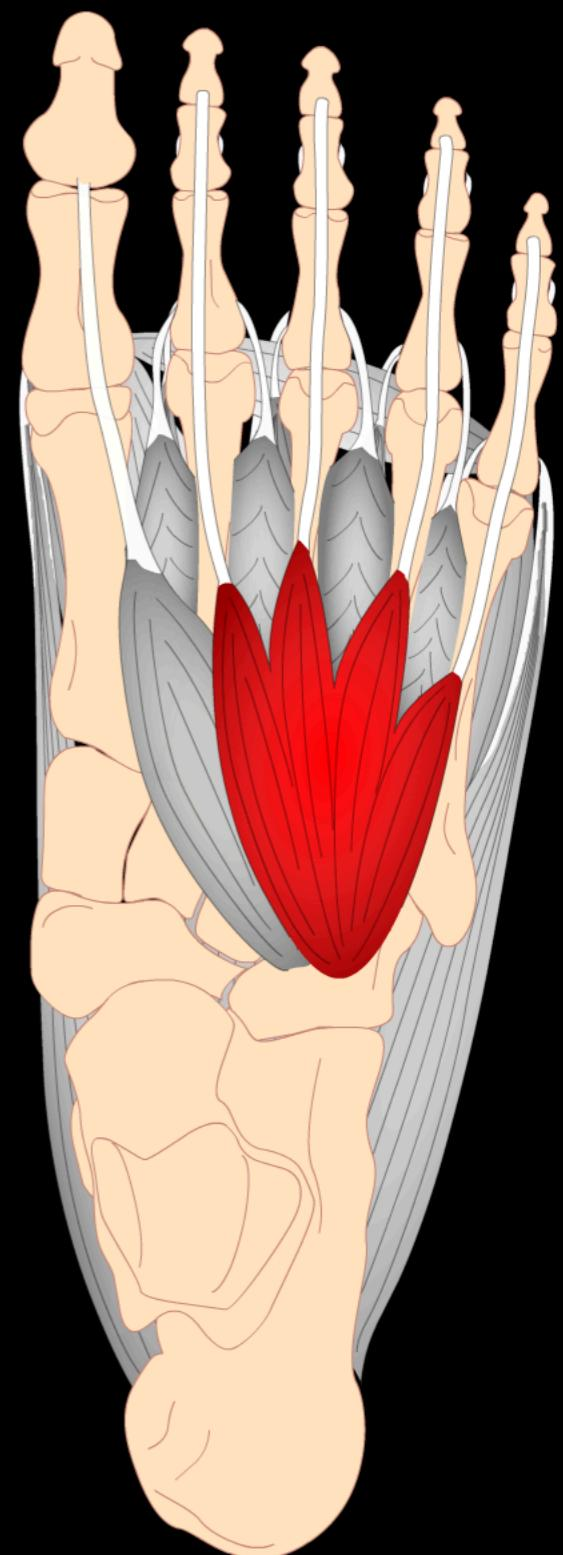

Inferior Limb

Dorsal Foot Muscles

Extensor hallucis brevis

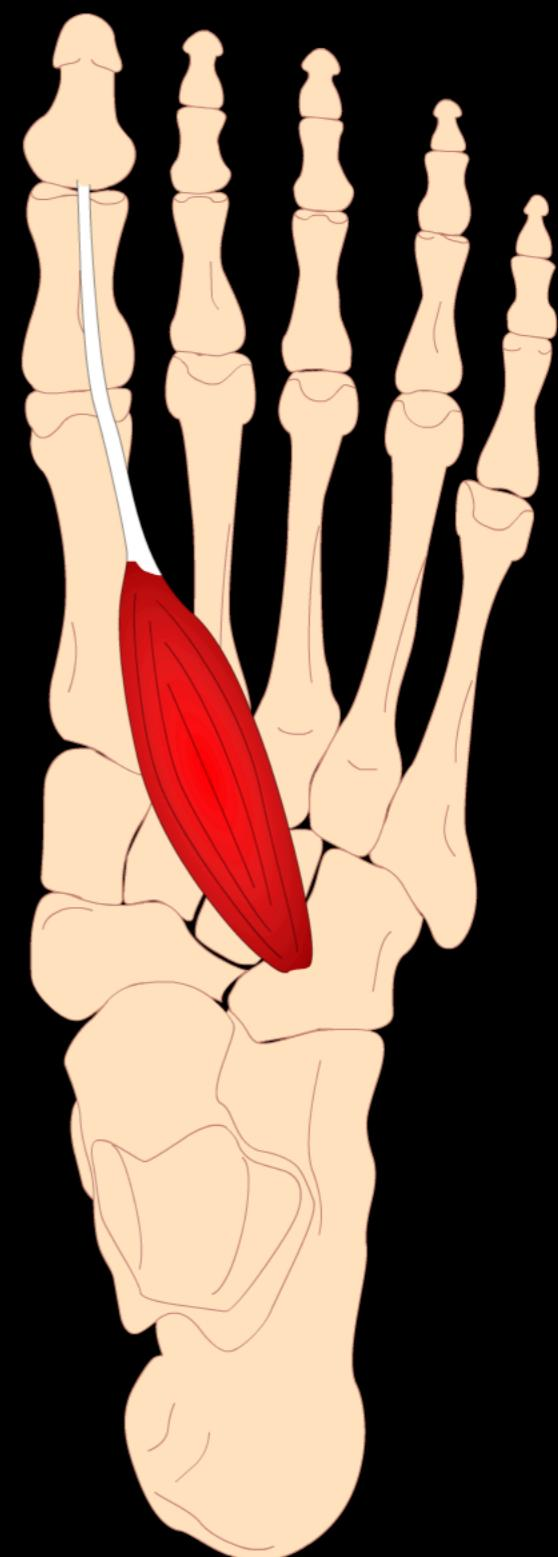

Inferior Limb

Dorsal Foot Muscles

Extensor hallucis brevis

Topography



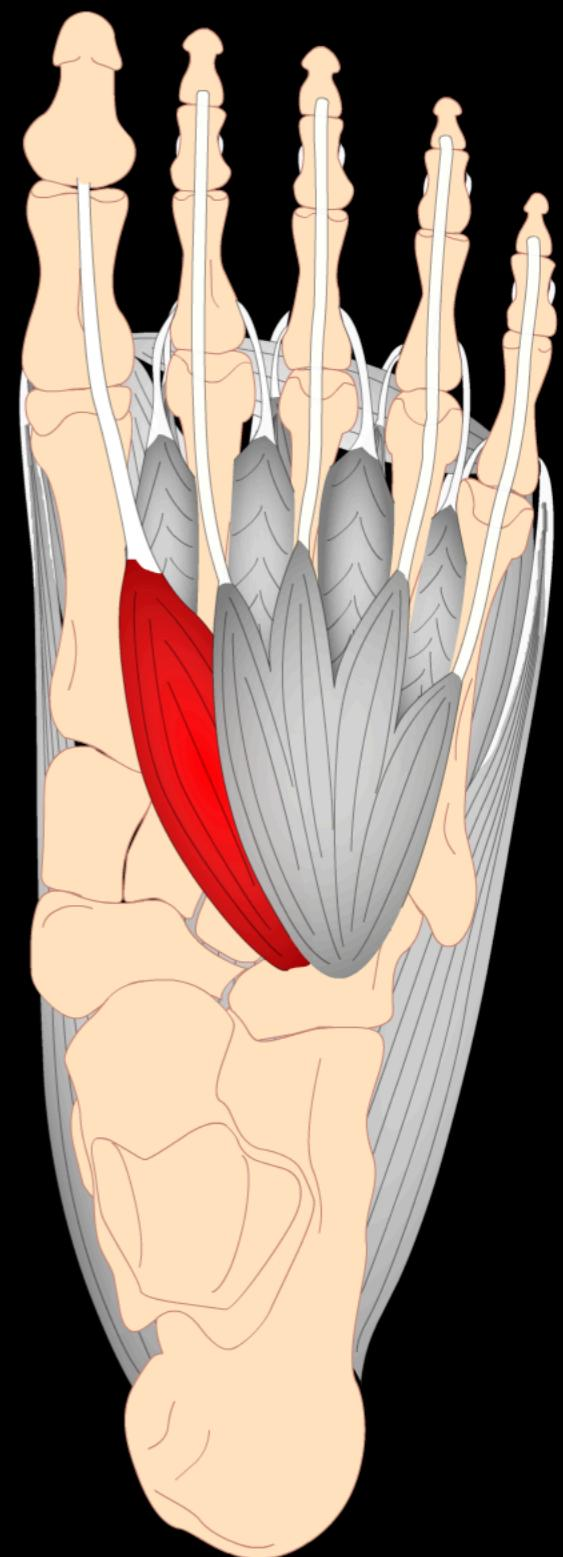

Inferior Limb

Muscle Innervation

Deep fibular nerve

Anterior crural compartment muscles

Dorsal foot muscles



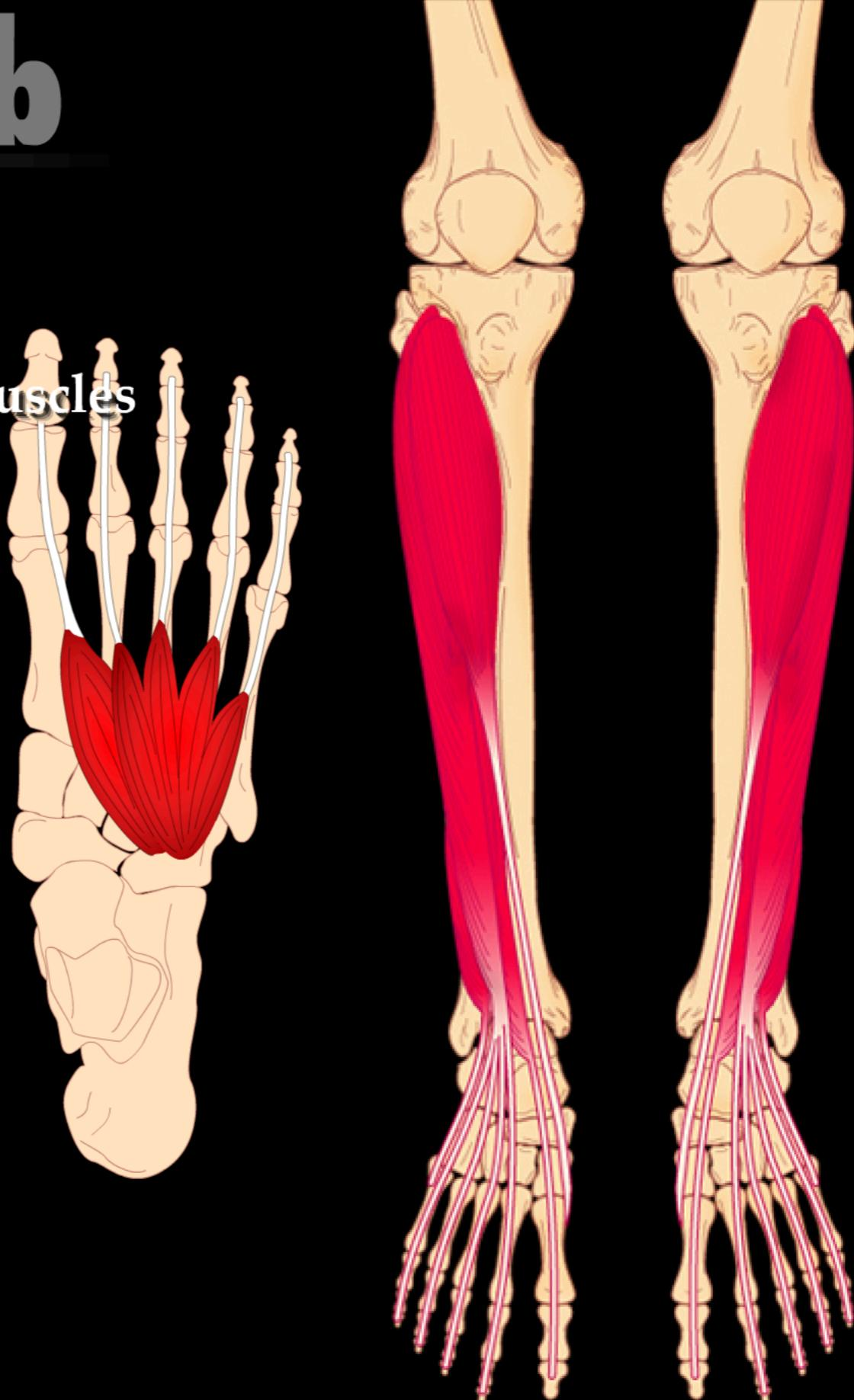

Inferior Limb

Plantar Foot Muscles

Abductor hallucis

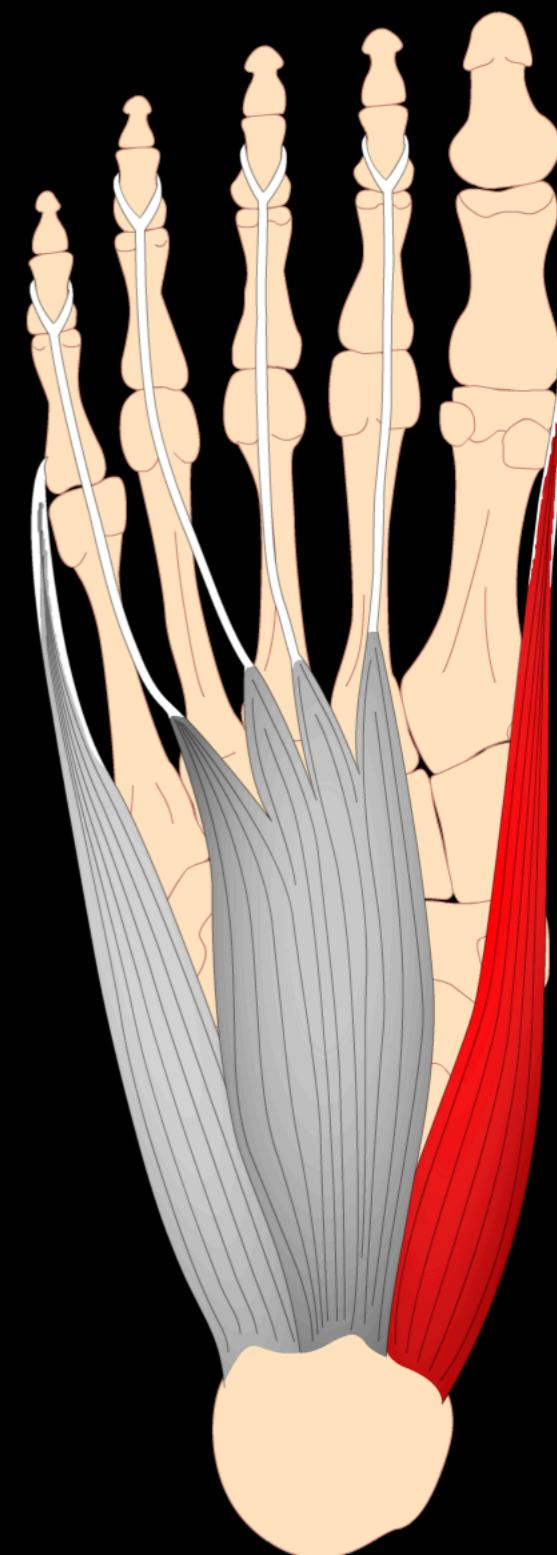

Inferior Limb

Plantar Foot Muscles

Abductor hallucis

Topography



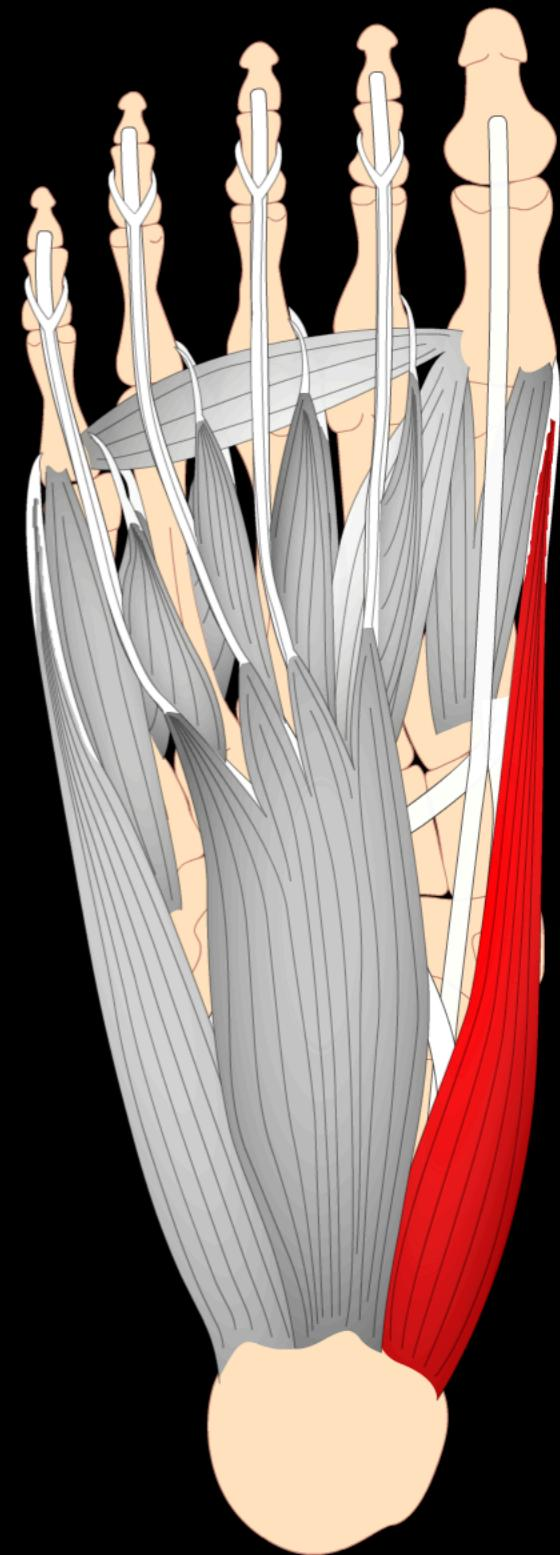

Inferior Limb

Plantar Foot Muscles

Flexor digitorum brevis

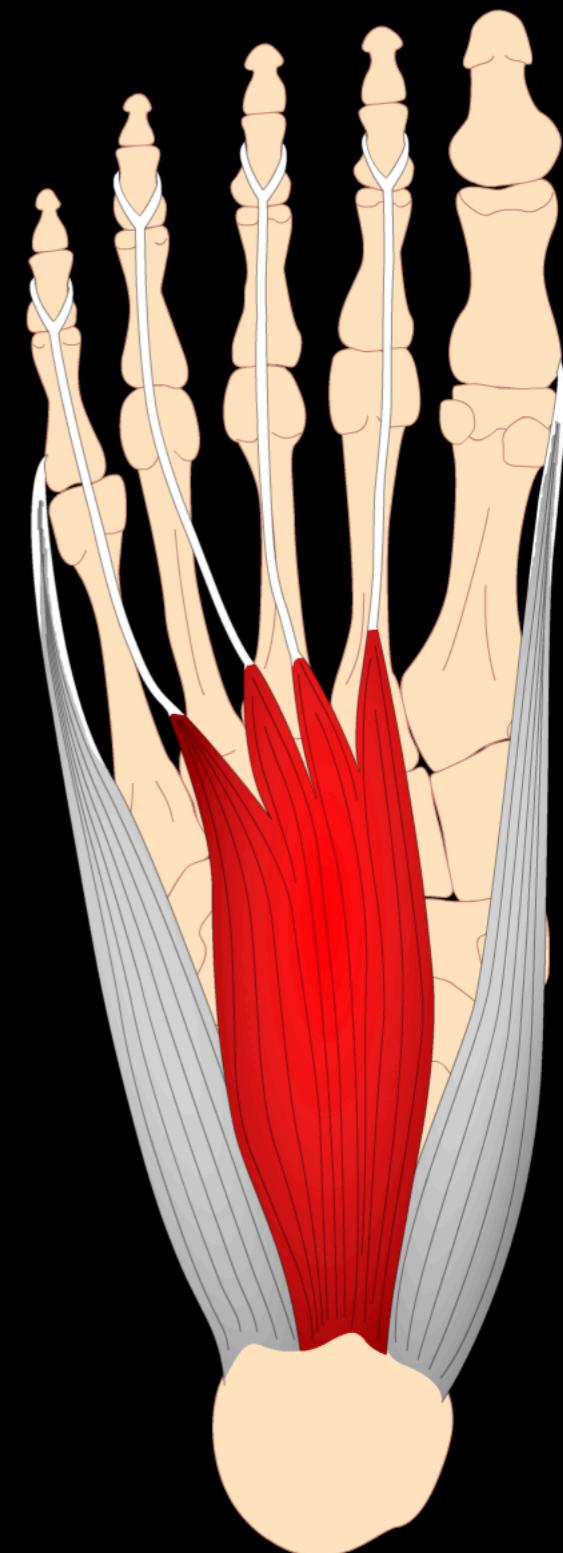

Inferior Limb

Plantar Foot Muscles

Flexor digitorum brevis

Topography



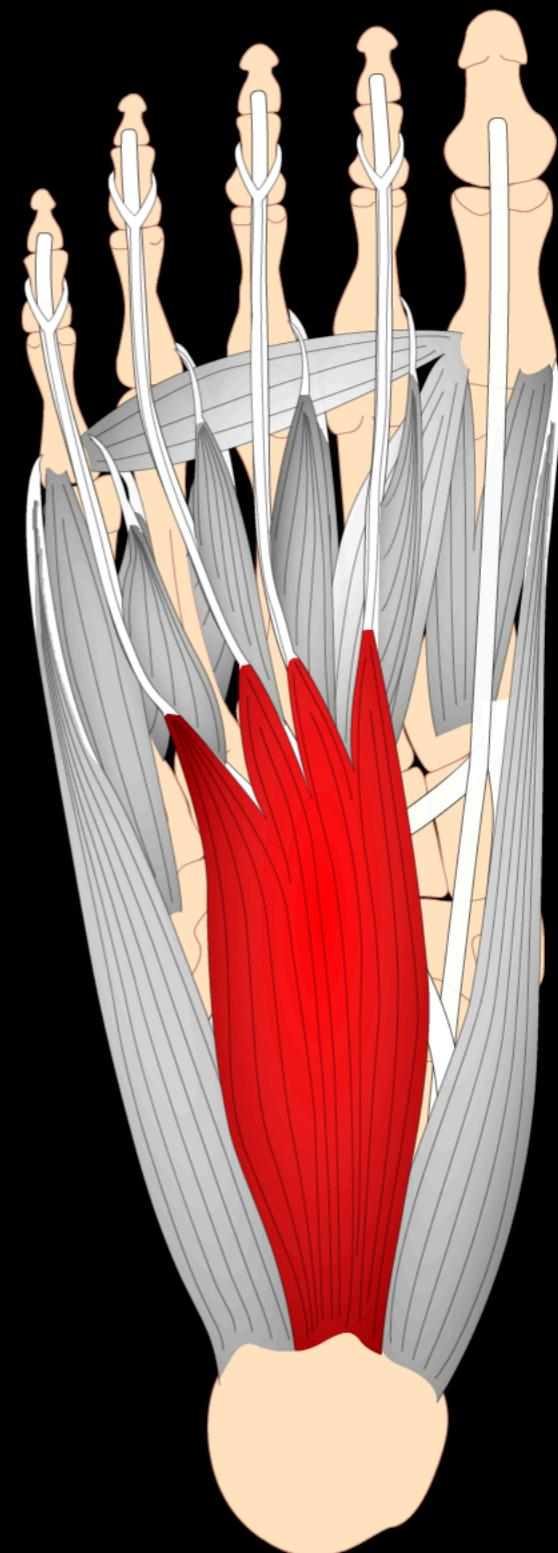

Inferior Limb

Plantar Foot Muscles

Abductor digiti minimi

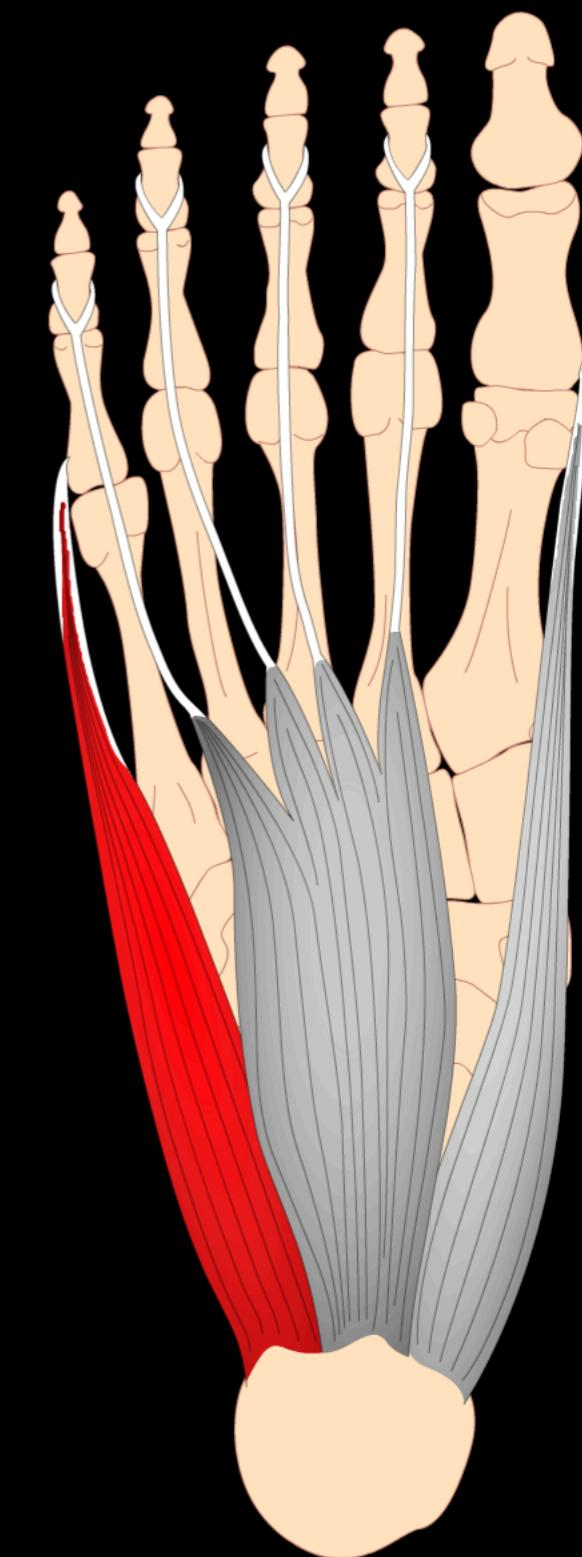

Inferior Limb

Plantar Foot Muscles

Abductor digiti minimi

Topography



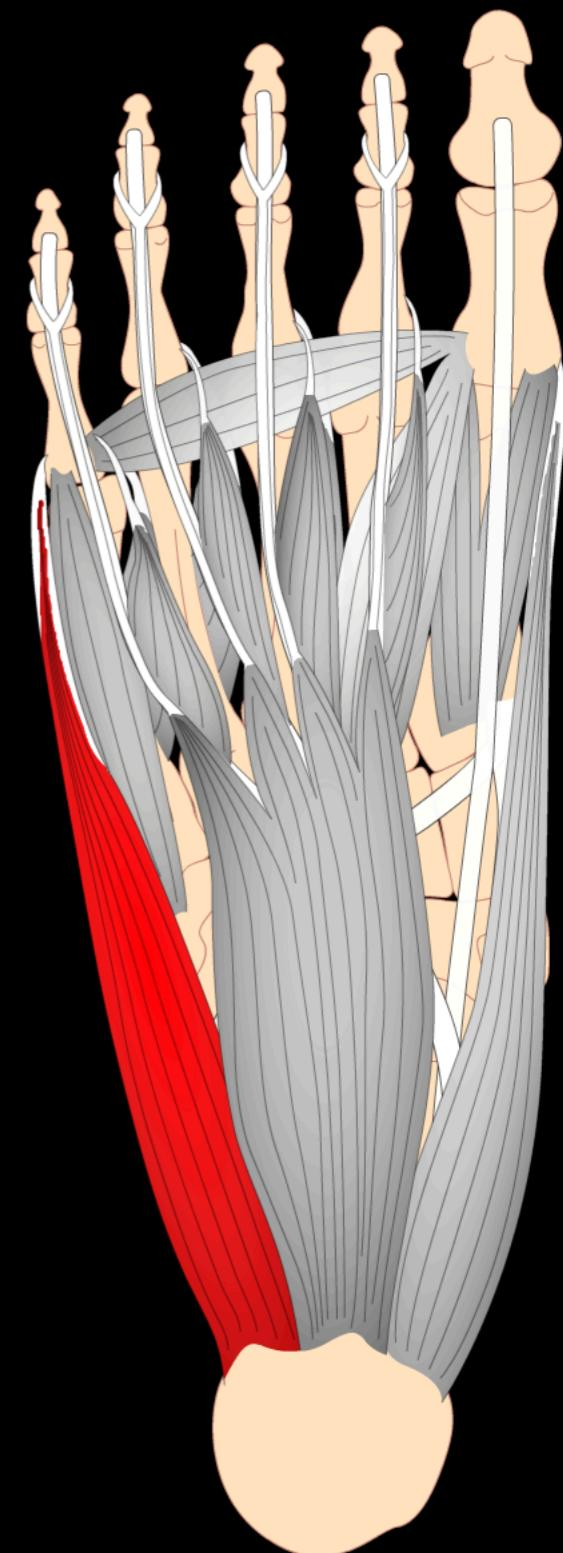

Inferior Limb

Plantar Foot Muscles

Quadratus plantae

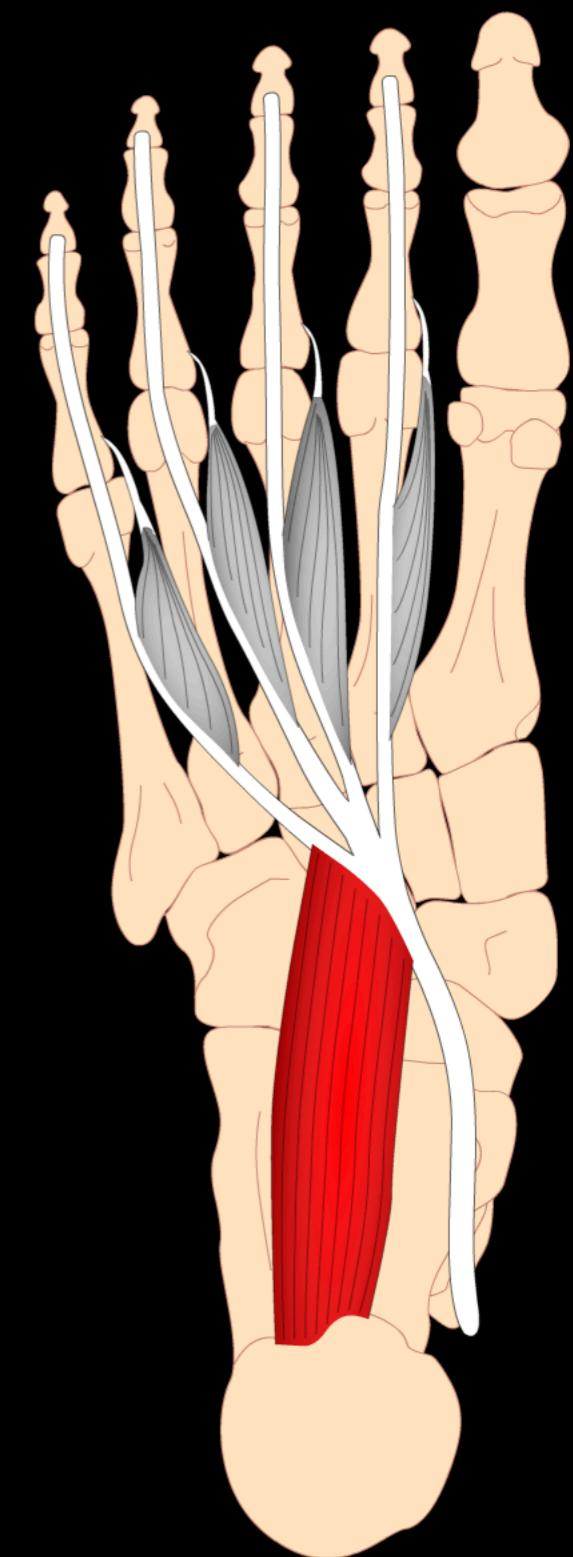

Inferior Limb

Plantar Foot Muscles

Quadratus plantae

Topography

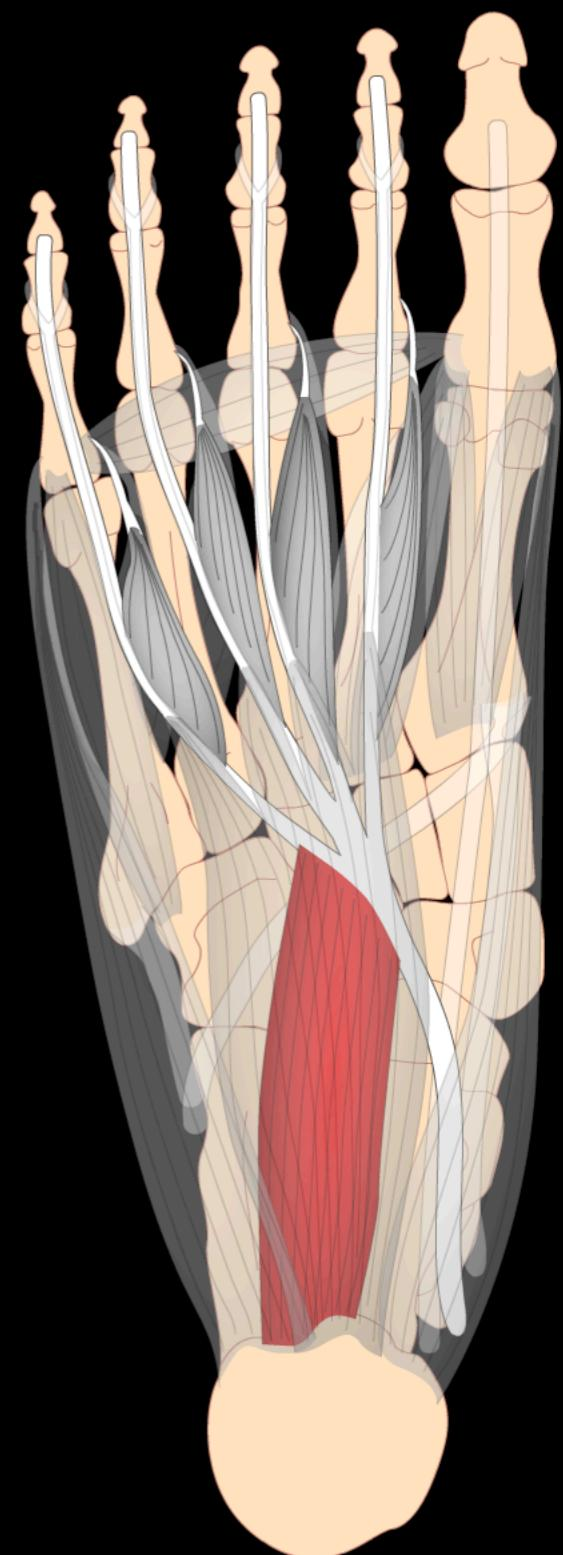

Inferior Limb

Plantar Foot Muscles

Quadratus plantae

Topography



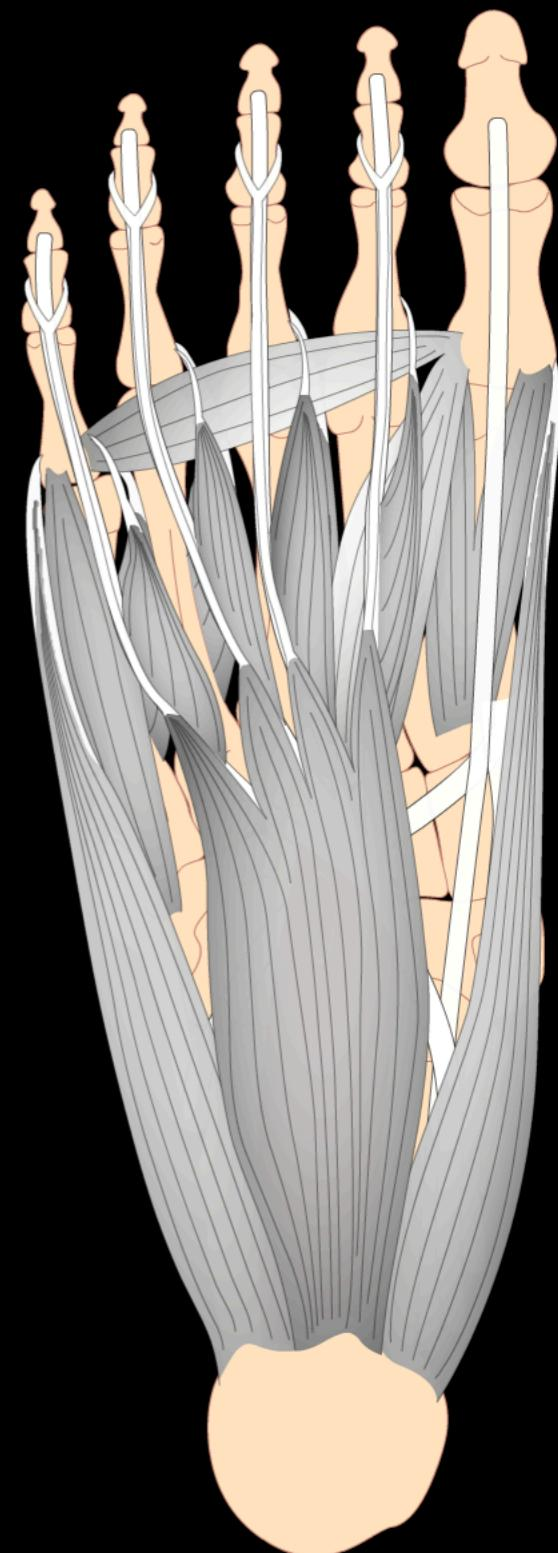

Inferior Limb

Plantar Foot Muscles

Lumbricals

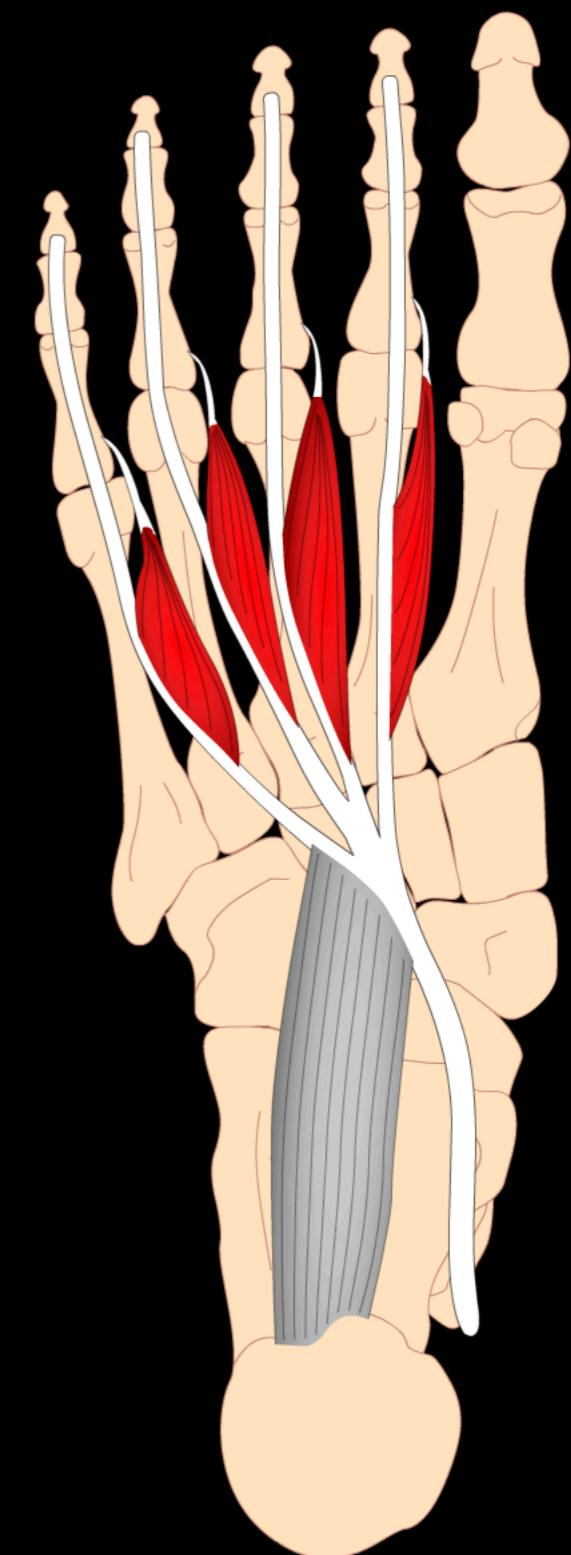

Inferior Limb

Plantar Foot Muscles

Lumbricals

Topography



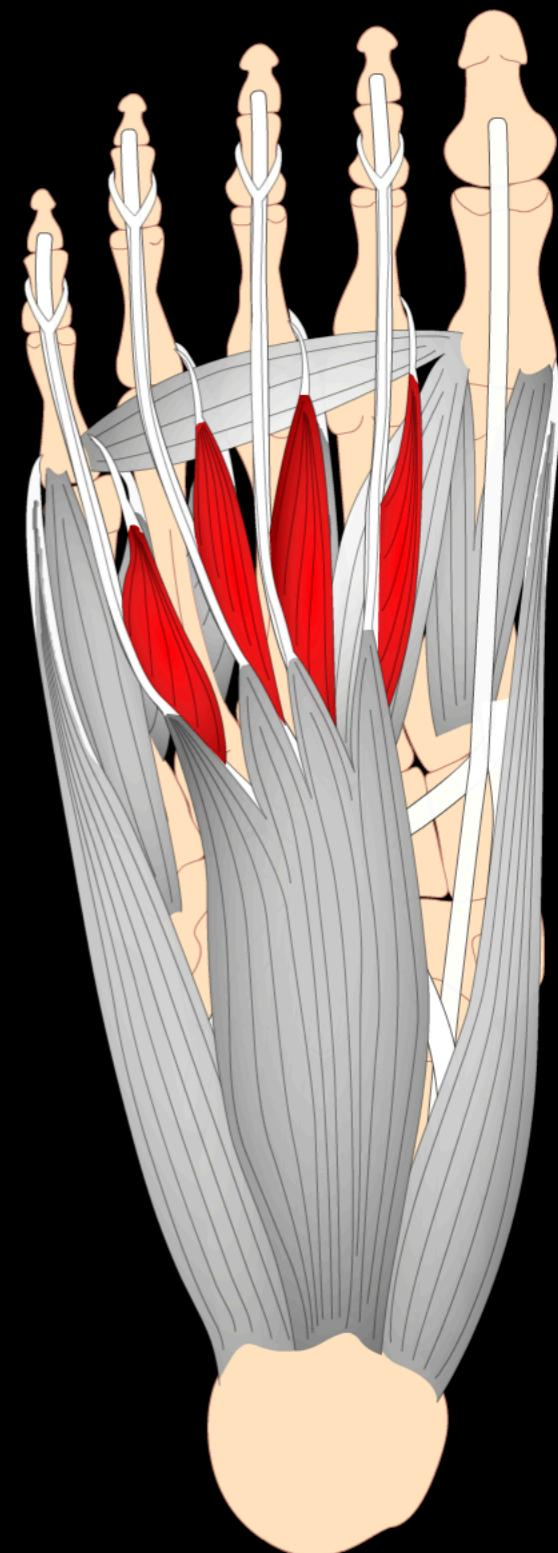

Inferior Limb

Plantar Foot Muscles

Flexor hallucis brevis

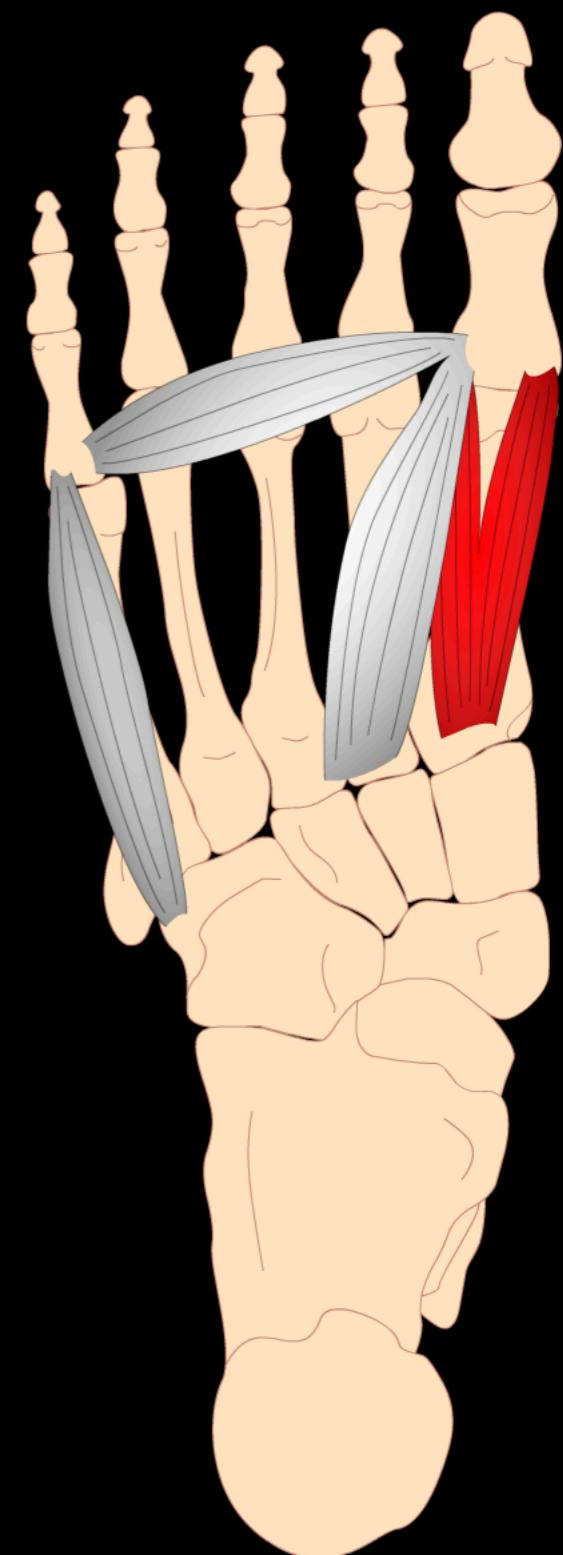

Inferior Limb

Plantar Foot Muscles

Flexor hallucis brevis

Topography



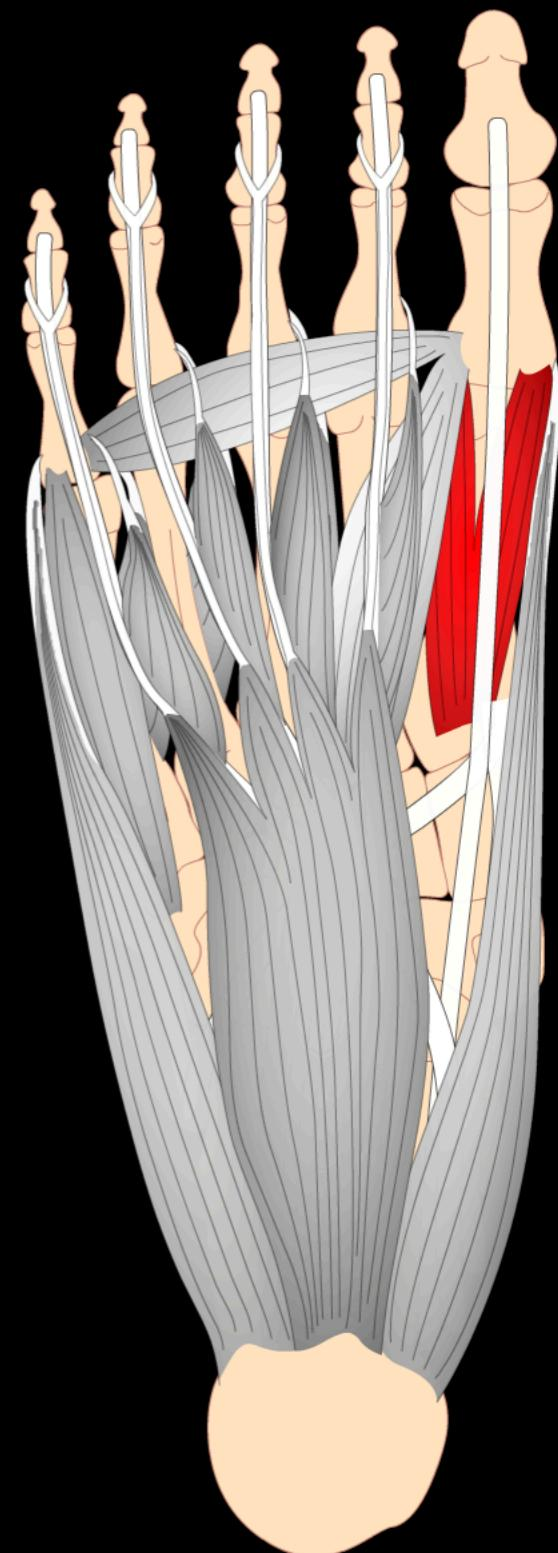

Inferior Limb

Plantar Foot Muscles

Adductor hallucis

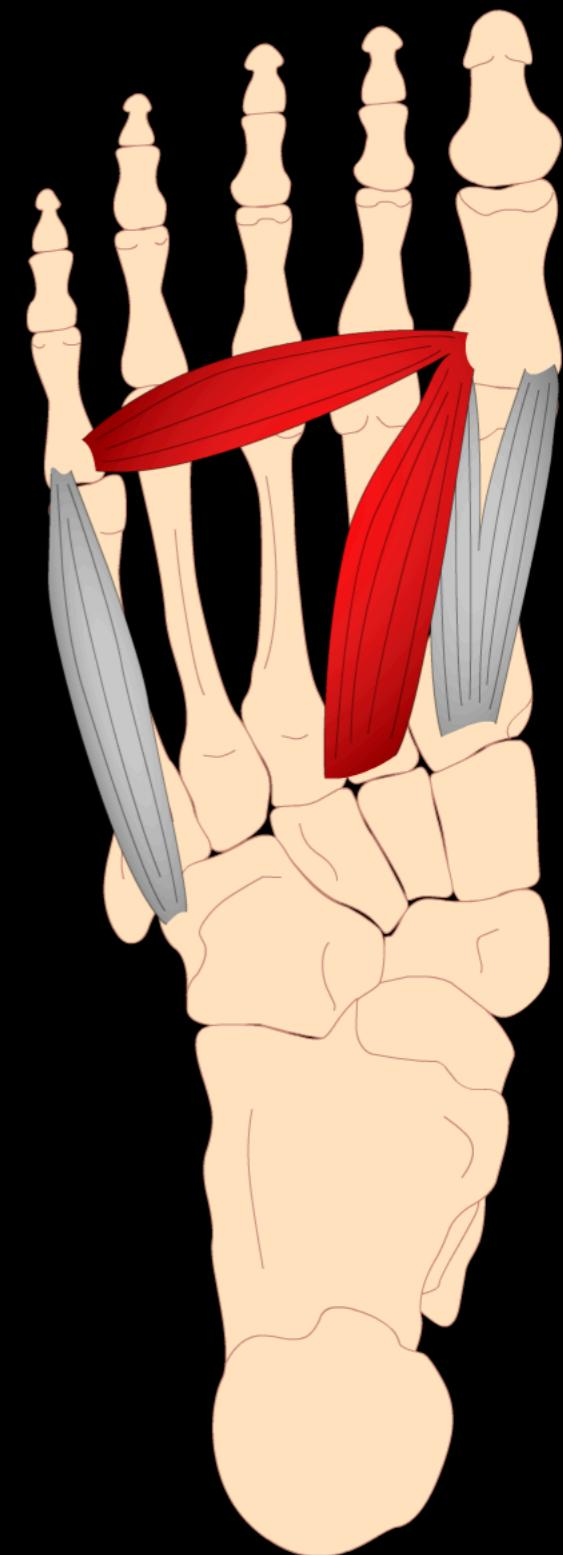

Inferior Limb

Plantar Foot Muscles

Adductor hallucis

Topography



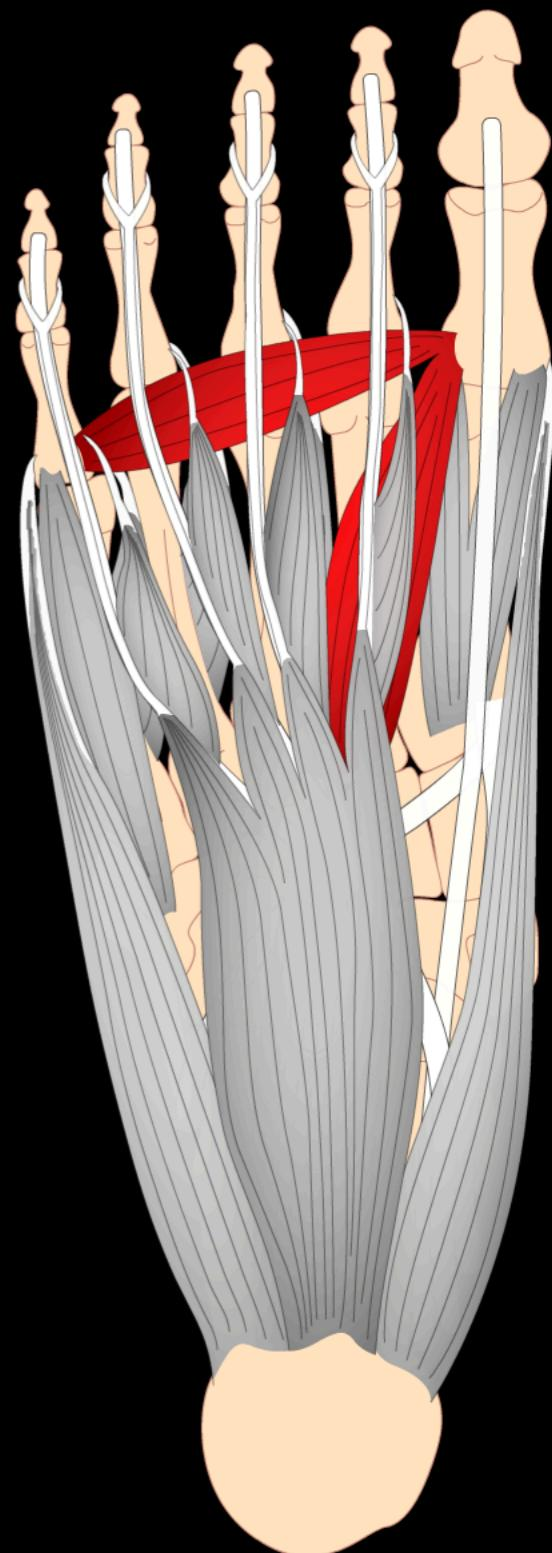

Inferior Limb

Plantar Foot Muscles

Flexor digiti minimi brevis

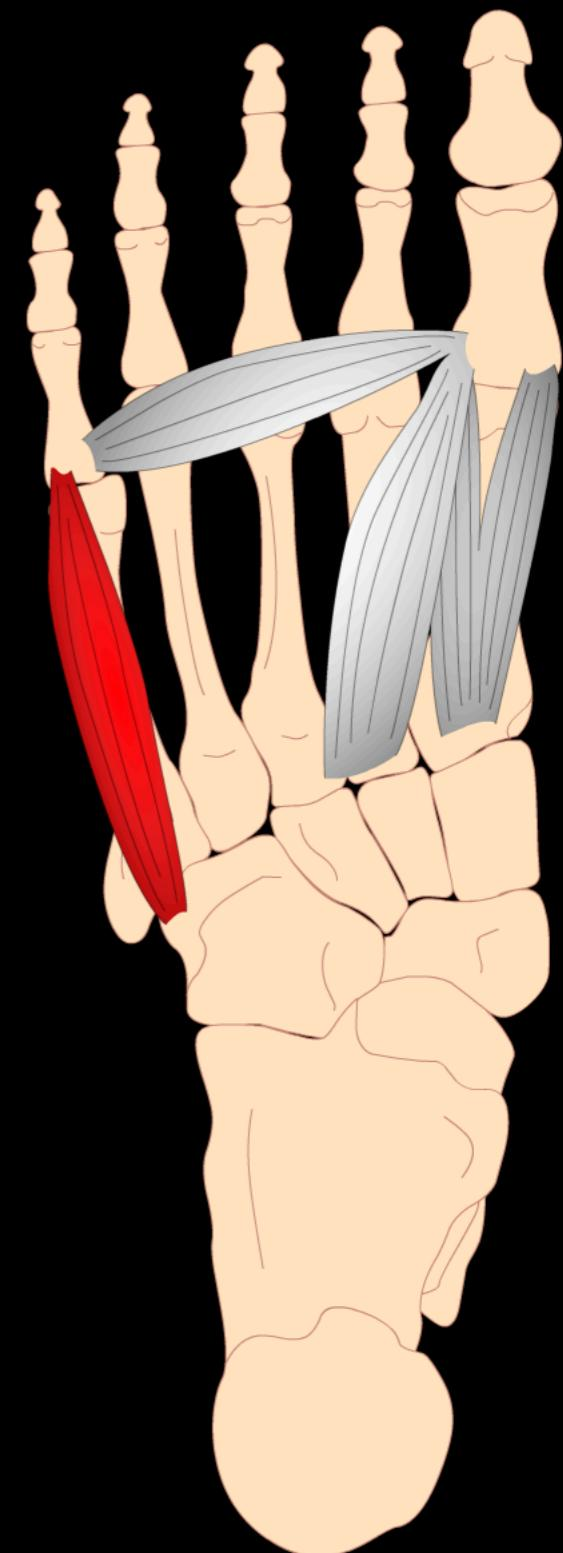

Inferior Limb

Plantar Foot Muscles

Flexor digiti minimi brevis

Topography



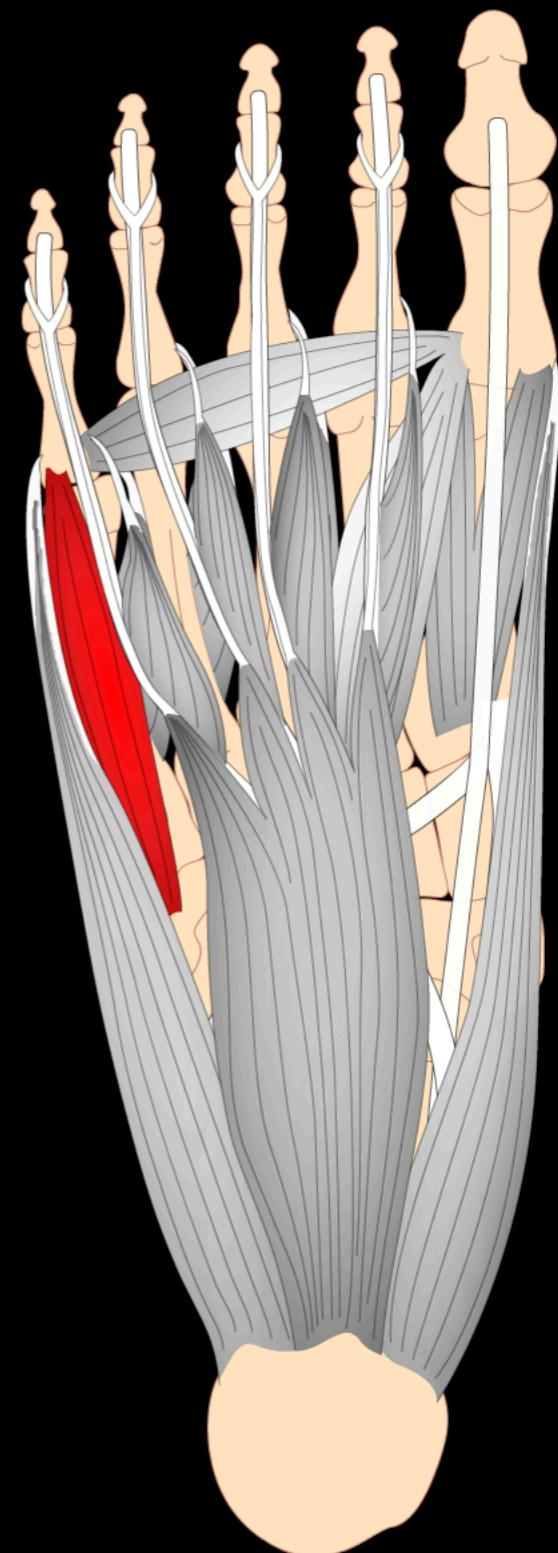

Inferior Limb

Plantar Foot Muscles

Plantar interossei

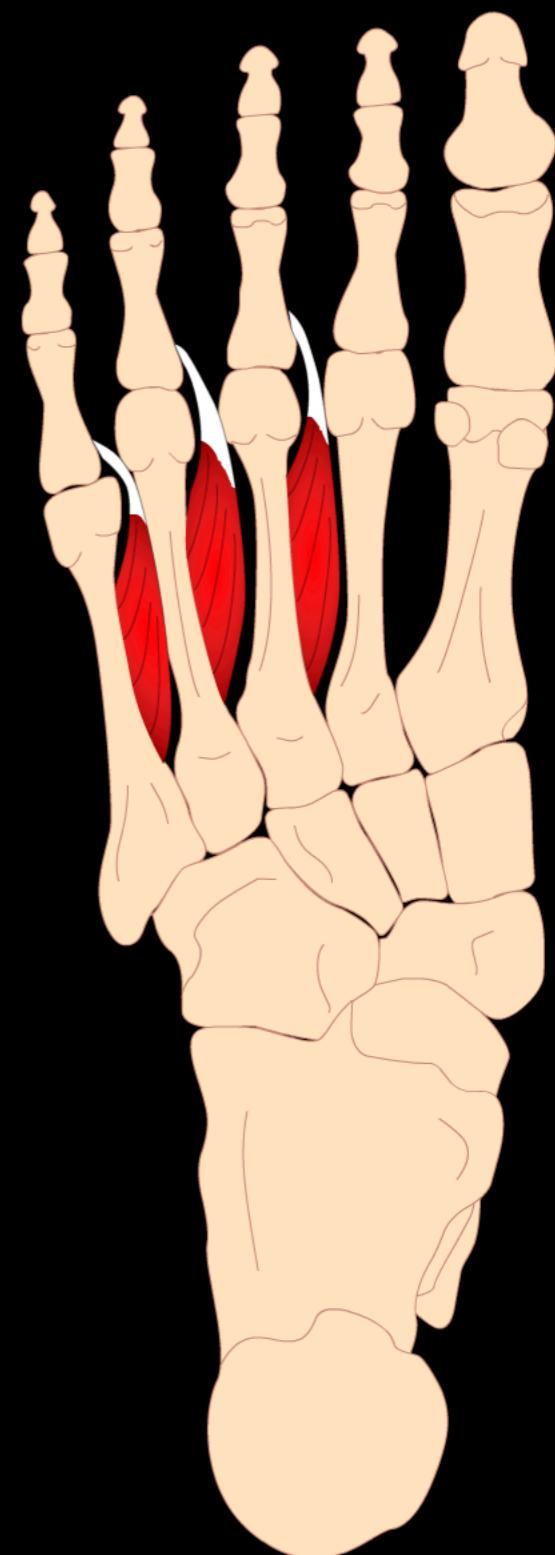

Inferior Limb

Plantar Foot Muscles

Plantar interossei

Topography

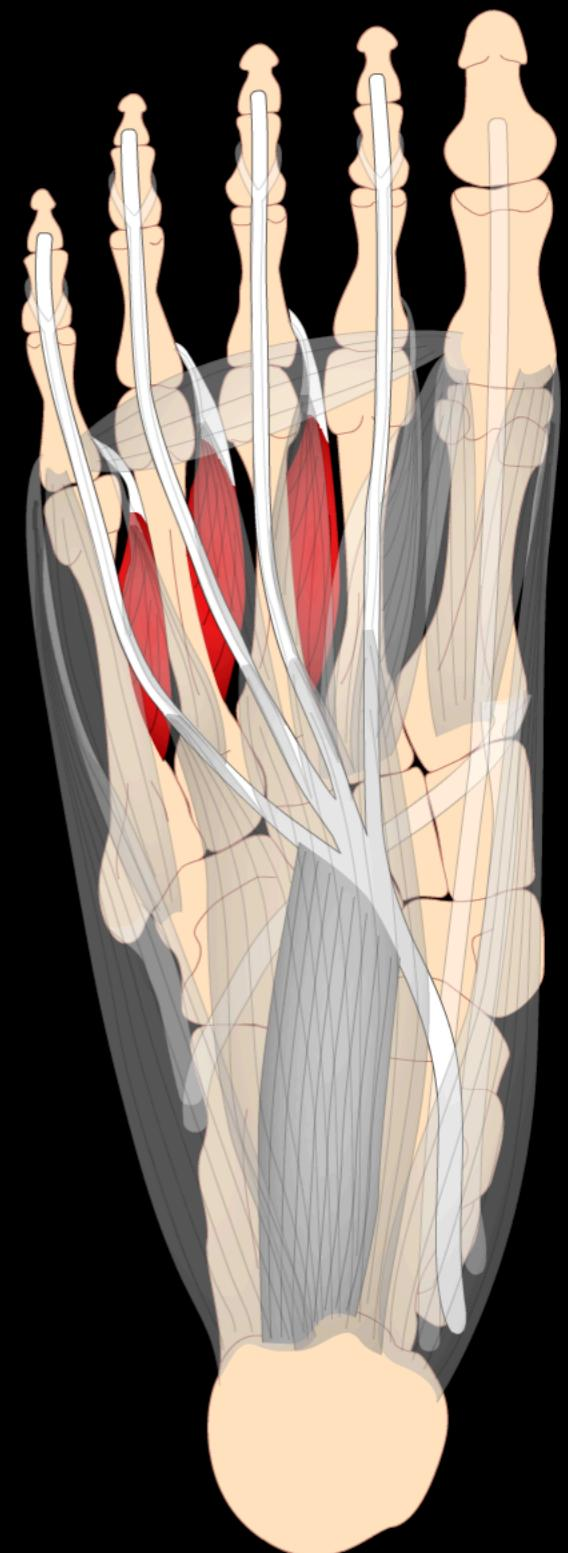

Inferior Limb

Plantar Foot Muscles

Plantar interossei

Topography



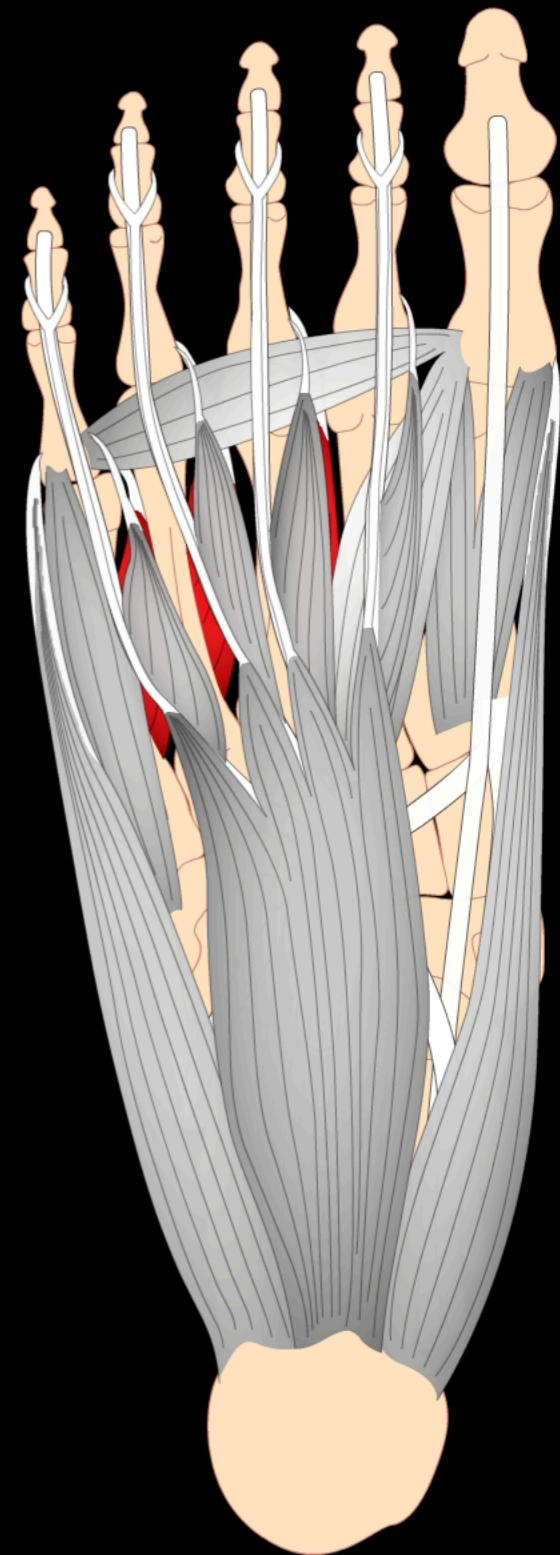

Inferior Limb

Plantar Foot Muscles

Dorsal interossei



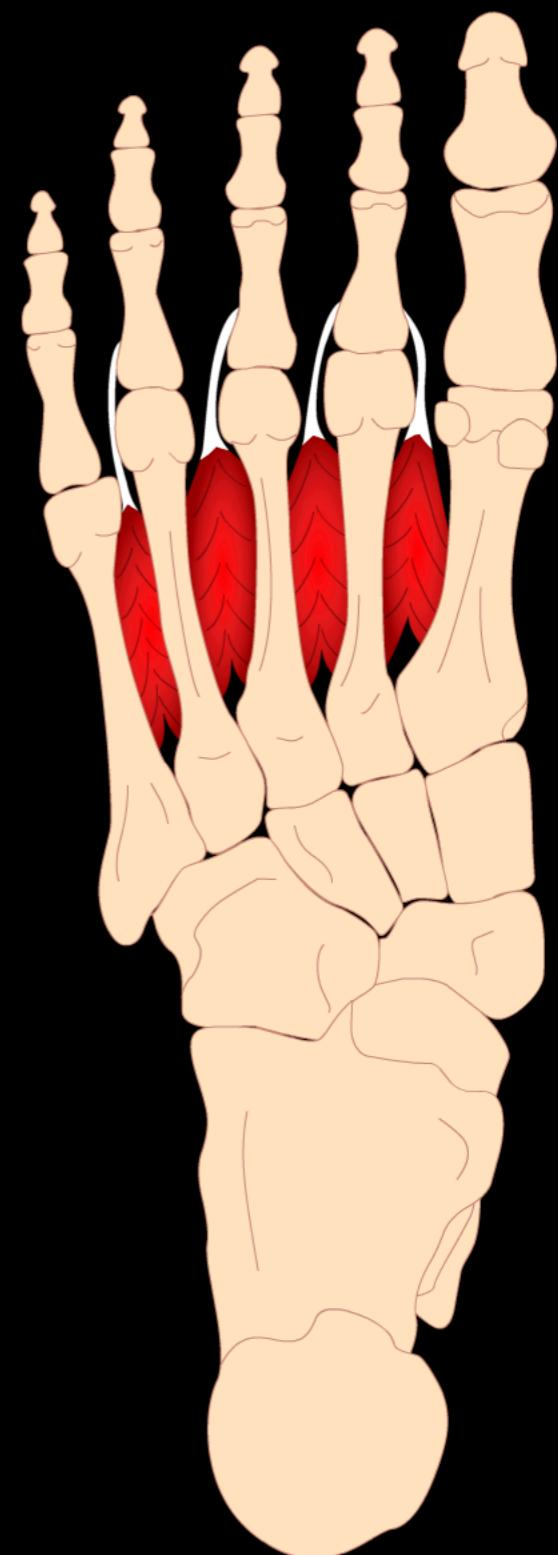

Inferior Limb

Plantar Foot Muscles

Dorsal interossei

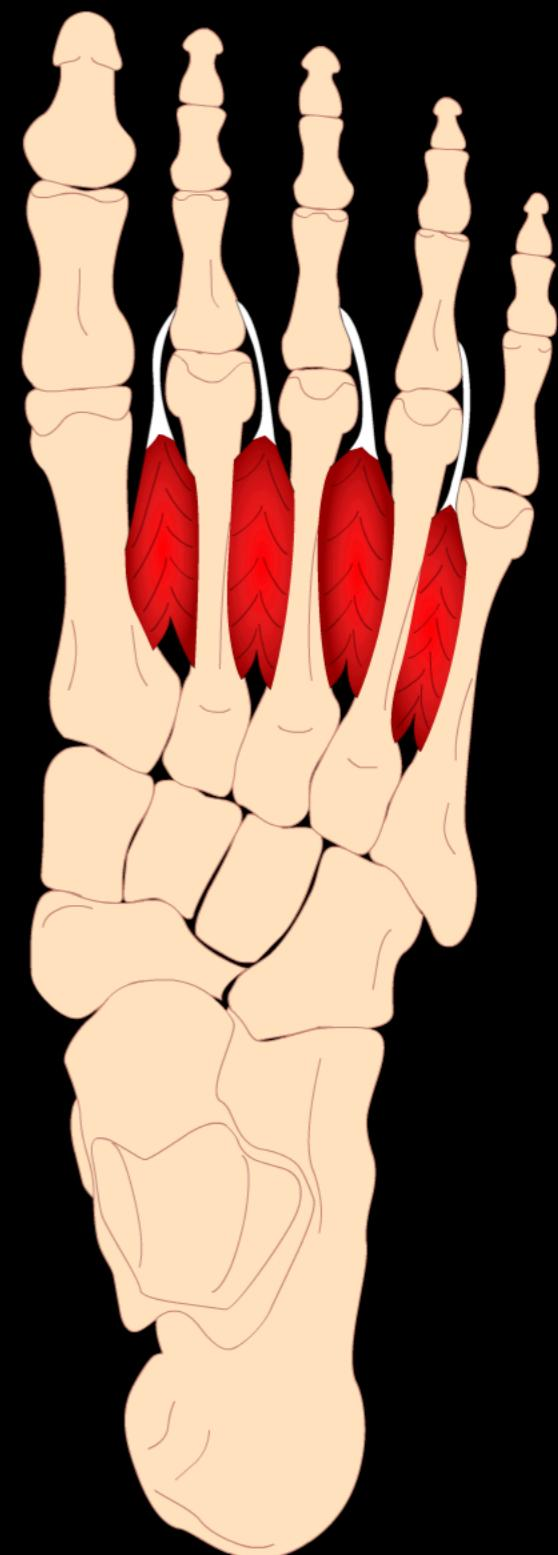

Inferior Limb

Plantar Foot Muscles

Dorsal interossei

Topography

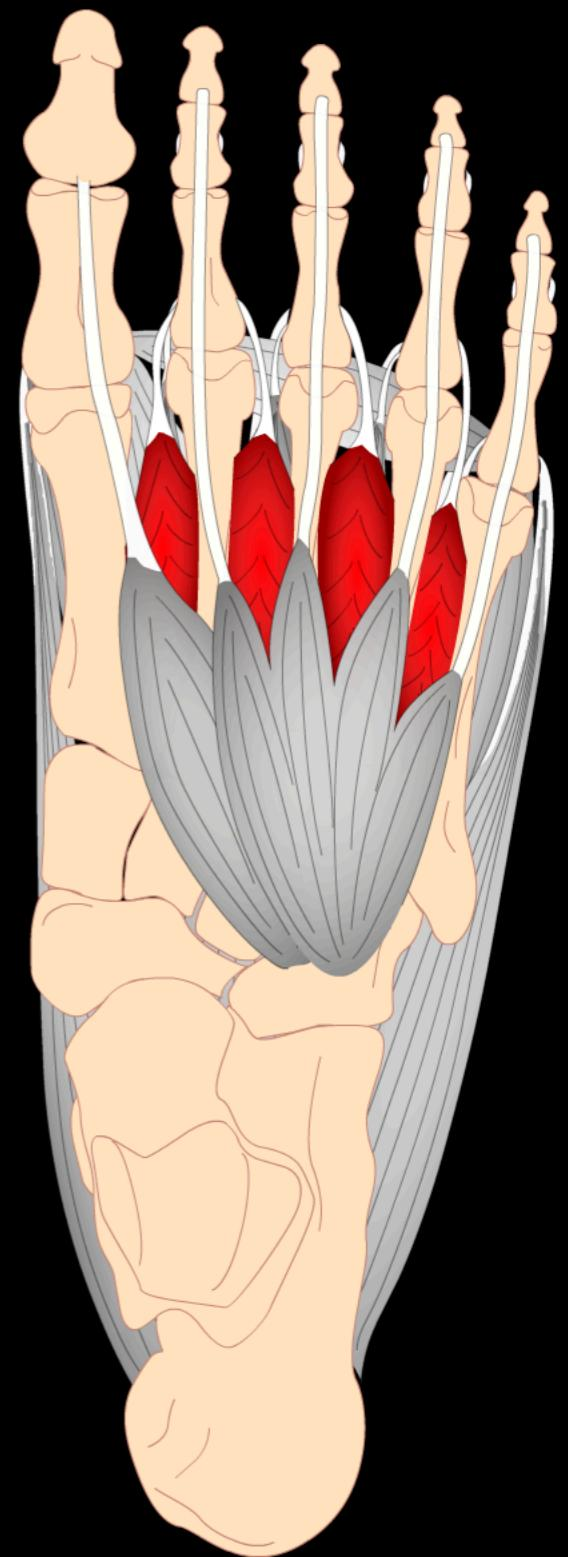

Inferior Limb

Plantar Foot Muscles

Dorsal interossei

Topography

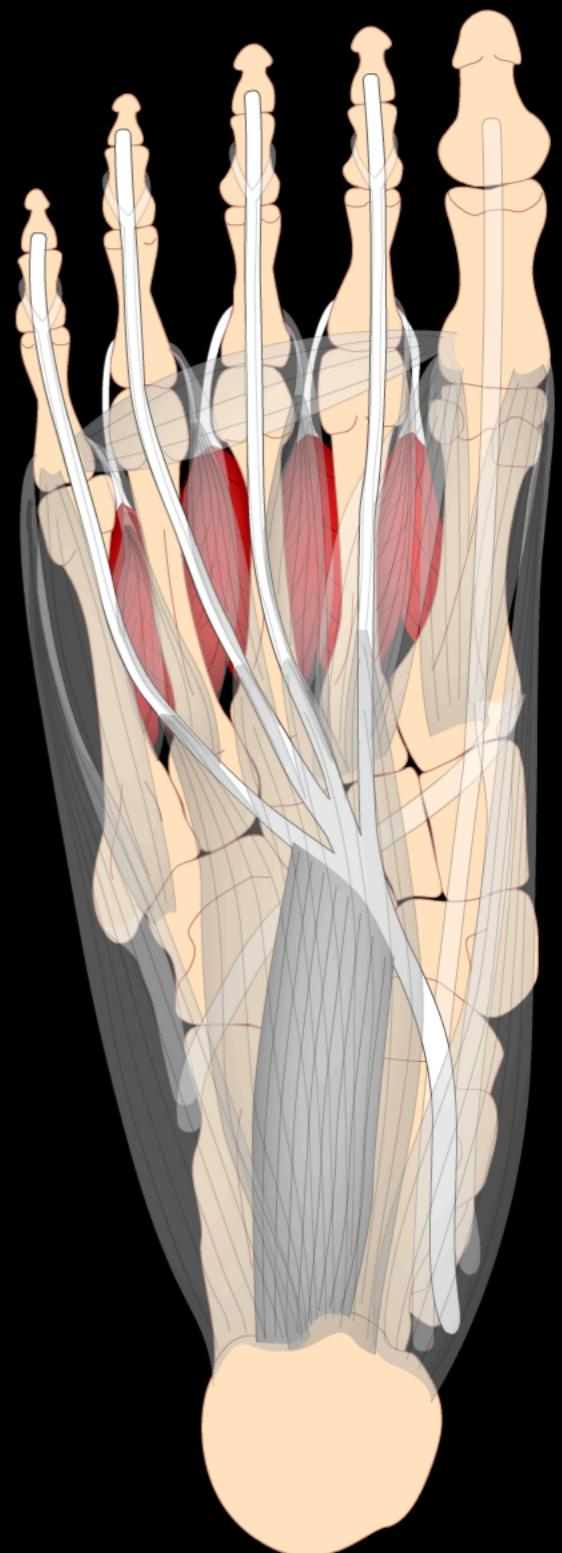

Inferior Limb

Plantar Foot Muscles

Dorsal interossei

Topography



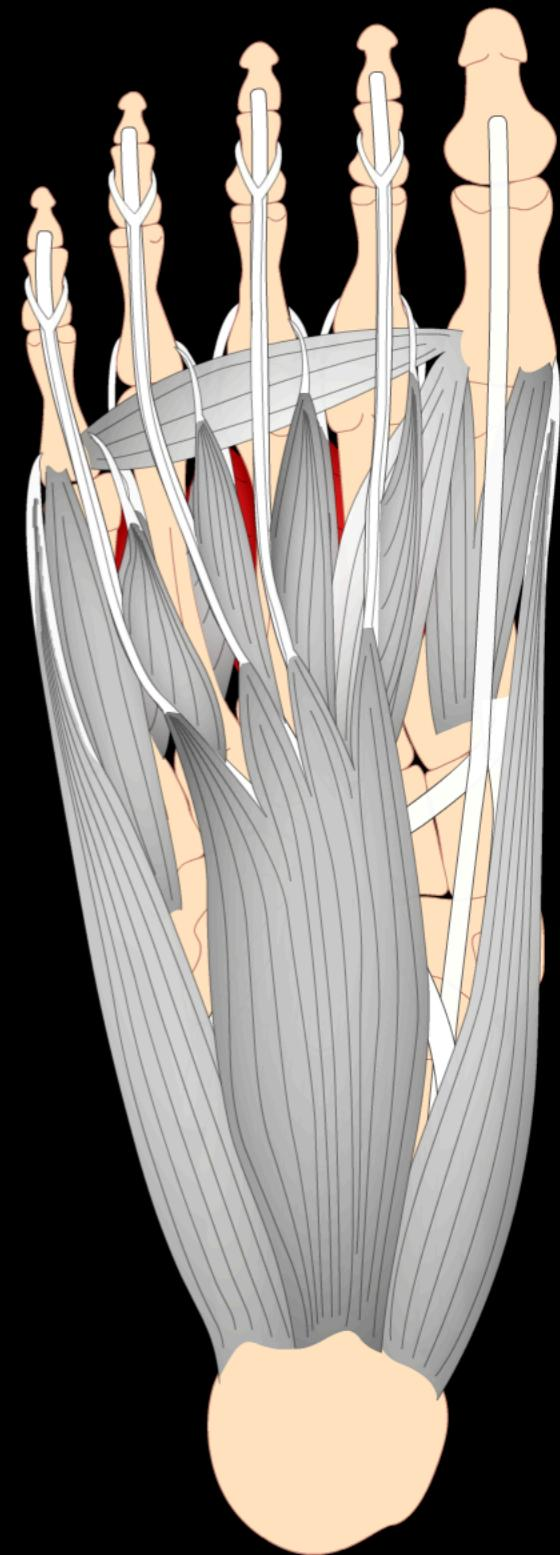

Inferior Limb

Plantar Foot Muscles

Summary



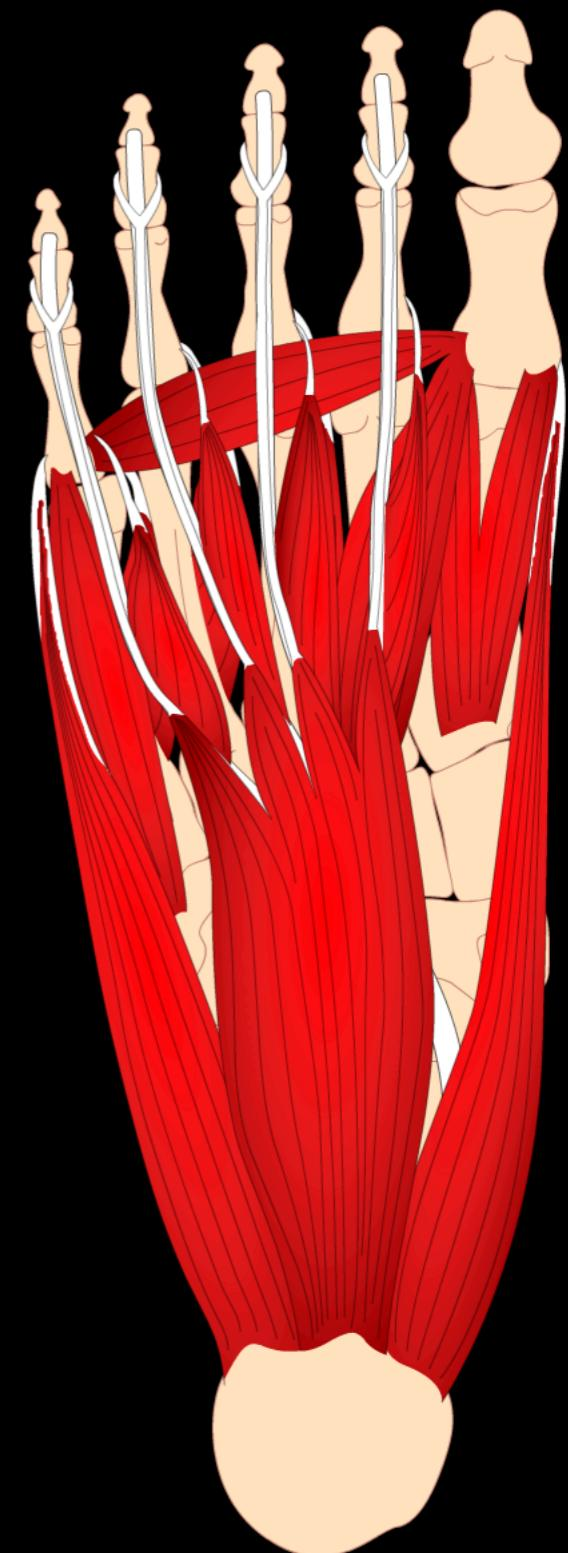

Inferior Limb

Plantar Foot Muscles

Summary



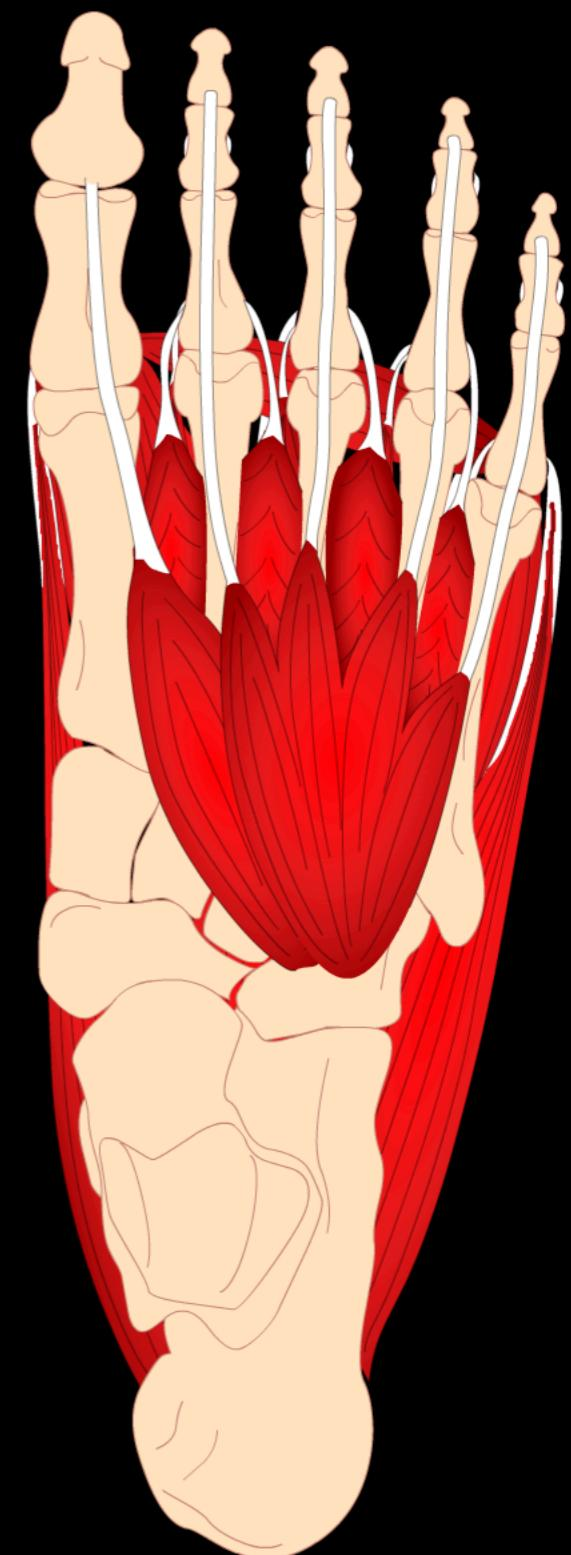

Inferior Limb

Muscle Innervation

Medial plantar nerve

1 LAFF



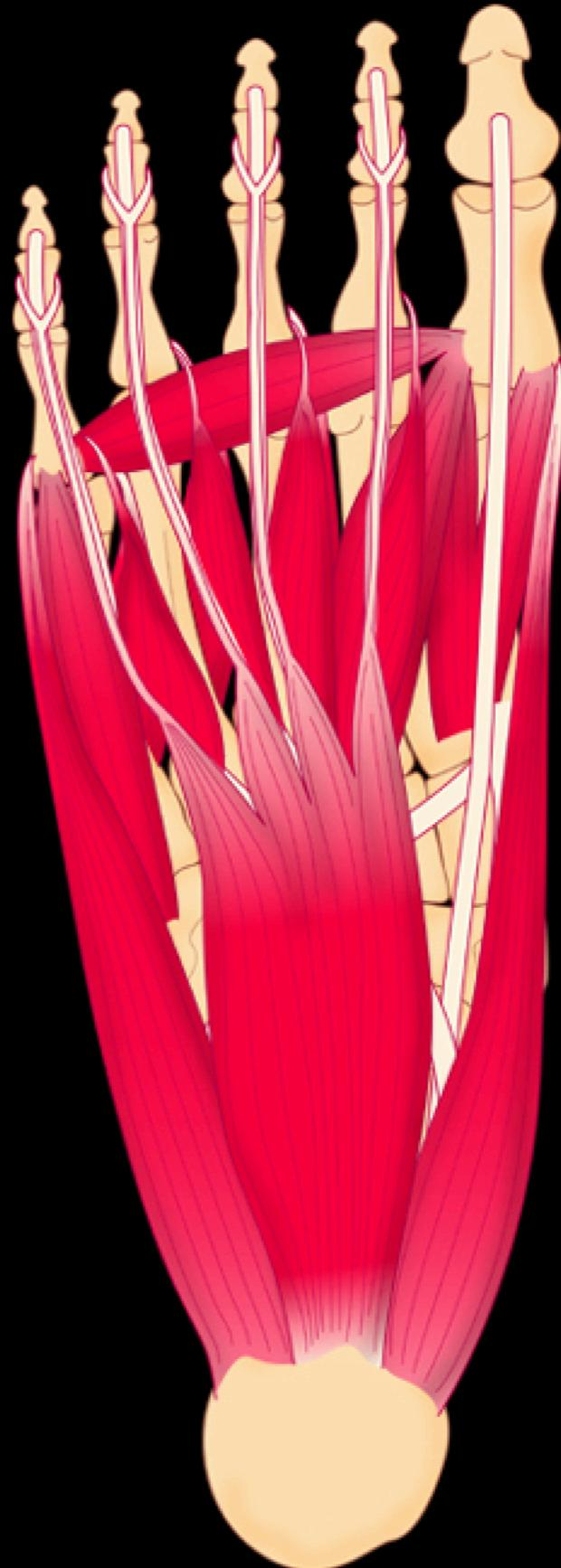

Inferior Limb

Muscle Innervation

Lateral plantar nerve

Rest of foot muscles

